

Int Poster J Dent Oral Med 2001, Vol 3 No 2, Poster 74

Endosseous Fixtures in the Calotte used for retaining Wigs

IP

Language: English

Author(s): Thomas Weischer, Christopher Mohr Universitätsklinik für Mund-, Kiefer- und Gesichtschirurgie Essen, Germany

International Poster Journal

Date/Event/Venue:

april 15-17, 1999 8th International Congress on Reconstructive Preprosthetic Surgery San Diego, USA

Introduction

The treatment of patients with acquired or congenial defects of the craniofacial region poses great challenges. While reconstructive surgery is often not an option, these defects can only be restored with artificial replacements2,5,6,7,8. In these cases, craniofacial, endosseous, percutaneous implants offer significant advantages over traditional means of retaining craniofacial prostheses5,6,7,8. Meanwhile specific implant systems have been developed especially for craniofacial use (Fig. 1).

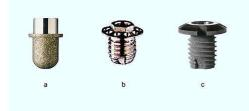

Fig. 1: Specific implant systems for maxillofacial and craniofacial use have been developed: a. IMZ® System, FRIATEC AG, Mannheim, Germany; b. Brånemark System, Nobel Biocare, Gothenborg, Sweden; c. Bonefit System, Straumann AG, Waldenburg, Switzerland.

The benefits and advantages of implant-retained and supported craniofacial prostheses include convenience in positioning the prosthesis, consistent retention, elimination of the problems associated with adhesives, positive marginal pressure, maintenance of marginal translucency, support for an adjecent prosthesis2,3,5,6,7,8. Since their introduction in 1977 for use with bone conduction hearing aids, percutaneous craniofacial implants have found more extensive applications in maxillofacial prosthetic rehabilitation. The present study describes a further application of endosseous, percutaneous, craniofacial implants as anchoring elements for wigs.

Patients Presentation

Two patients were treated with craniofacial implants as retaining elements for wigs.

In one patient (male, status after surgical treatment of lip, alveolar and palate cleft, 17 years old) a split thickness skin graft was used for closing a soft tissue defect in the occipital, parietal, temporal and frontal region (defect size approximately 10×33 cm) (Fig. 2).

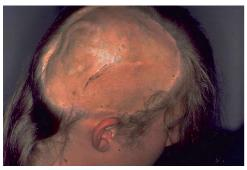

Fig. 2: 17 years old male patient. Status after surgical treatment of lip, alveolar and palate cleft. Status after pilous naevus excision occipital, parietal, temporal and frontal. A split thickness skin graft was used for closing the defect. Alopecial region right. Conventional wig rehabilitation would be unsatisfactory with regard to functionality and cosmetic improvement.

This defect was caused by pilous naevus excision. In the other patient (female, 29 years old) the defect was caused by trauma (defect (occipital, parietal, temporal, frontal) size approximately 10 x 14 cm).

Due to the disadvantages of conventional wig rehabilitation (reduced position stability, adhesive caused tissue reactions, cosmetic disadvantages) an implant retained wig was planed. After evaluation of the bone layer by computertomography implant number and implant positioning were determined by presurgical prosthetic analysis. Six screw implants for stable wig support were placed in each patient. The fixtures were inserted into the calotte in general anaesthesia. Implant length ranged between 3 to 4 mm, implant wideness was 3,75 mm in all fixtures (Fig. 3a/b, 4,5).

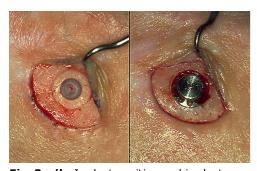

Fig. 3 a/b: Implant position and implant number were determined by presurgical computertomography and prosthetic analysis. Only implant cavities without bone defects were used as implant site. Primary implant stability was reached in all fixtures. Due cosmetic reasons implants were placed in distance to the hairy / alopecial border.

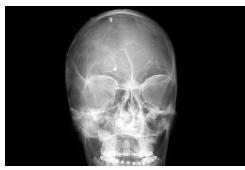

Fig. 4: Radiograph showing the placed titanium implants in the cranium by frontal view.

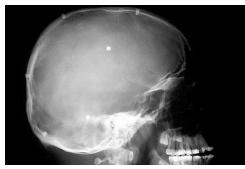

Fig. 5: Radiograph showing the placed titanium implants in the cranium by lateral view.

According to the presurgical analysis fixtures were placed in distance to the hairy / alopecial border in order to reach the best cosmetical result. A total of two implant cavities have not been used as implant sites because of a reduced, unfavorable bone supply. New implant cavities were prepared close to these ones. Primary stability was reached in all implants. All implants were covered with local soft tissue. Commencing one day before stage 1 implant surgery, patients were prescribed 1g amoxicillin three times a day for seven days. Sutures were removed seven days after surgery. During healing period recall was performed in intervals of 4 weeks. No wound disturbencies were observed.

Six months after fixture installation abutment connection was performed in general anaestesia in the male patient and in local anaesthesia in the female patient. Healing abutments were connected with the fixtures (Fig. 6).

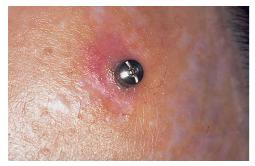

Fig. 6: Status after second stage surgery. Status after healing abutment connection. Peri-implant abutment tissue reaction: mild peri-implant inflammation, slight rubor, slight edema, non-tender (Gitto et al.2 grade 1). Peri-implant abutment tissue contour and attachment: tissue raised around abutment /Gitto et al.2 grade 1).

After a healing period about four weeks and after peri-implant soft tissue management titanium abutments were substituted by titanium magnetics (Fig.7a). The top of the magnetics ranged approximately 1mm above tissue surface. Patients were instructed in implant hygiene. Subsequently a fixture retained wig was constructed (Fig. 7b,8a/b).

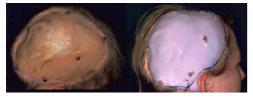

Fig. 7 a/b: Status after substitution of the titanium abutments with titanium magnets. Titanium magnetics are connected with tranfer posts. Peri-implant inflammation grade 1 according to Gitto et al.2 in all implants. After primary silicone impression an individual template was constructed. This template is used for precise transfering of the transfering posts by a pick-up impression.



Fig. 8 a/b: Manufactored wig ex situ. In the lower side, metal clips are incorporated which correspond with the magnetic abutments. Due to patients natural long hair likewise long wig hair.

improvement (Fig. 9,10).

Patients were recalled in one to three months intervals involving an intensive implant hygiene re-instruction. In a follow-up period between three (female patient) and 15 (male patient) months no fixture has been failed. Implant mobility, measured by periotest values1, ranged between -5 and +6. Pocket depth ranged between 2 to 5 mm. Peri-implant inflammation was recognized only shortly after second stage surgery (Gitto et al.2 grade 1). This inflammation was successfully treated by means of instrumental and chemical implant cleaning. All patients were satiesfied with regard to wigs stability, functionality and cosmetic

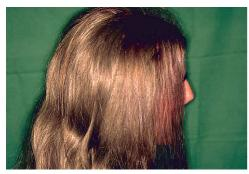

Fig. 9: Manufactured wig in situ. Lateral view. Sufficient cosmetical and functional result.



Fig. 10: Manufactured wig in situ. Frontal view. Sufficient cosmetical and functional result.

Wigs are even worn by sport activities and swimming.

Discussion and Conclusions

In the literature several studies have described the successful use of craniofacial implants placed into the temporal, frontal, parietal bone or the orbital rim1,2,3,4,5,6,7,8. Furthermore, several studies have pointed out the successful use of craniofacial implants used as retaining elements for craniofacial protheses respectively hearing aids even in irradiated bone4,8.

The present study describes a further application of craniofacial, endosseous, percutaneous implants by using these fixtures as anchoring elements for wigs.

Periotest values, peri-implant pocket depths and the peri-implant abutment soft tissue reaction did not show any differences in comparison to other studies about craniofacial implants used for orbital / maxillofacial prostheses or hearing aids1,2,8. No general soft tissue problems, often associated with adhesives2, have been recognized. Due to the fixtures number and positioning wigs stability and cosmetic improvement was sufficient. Prerequisite may be, with special regard to cosmetic successful wigs, an implant placement not close to the border hairy / alopecial region.

Comprehensively, in the patients discussed, implants proved be clinically, that means functionally and cosmetically, successful in short time period of functional loading.

However, further studies are needed before craniofacial implants as anchoring elements for wigs will be manifested as a standard option in the rehabilitation of craniofacial, alopecial defects.

References

- 1. DERHAMI K, WOLFAARDT J F, FAULKNER G, GRACE M (1995): Assessment of the Periotest Device in Baseline Mobility Measurements of Craniofacial Implants. Int J Oral Maxillofac Implants 10:221-229
- GITTO C A, PLATA W G, SCHAAF N G (1994): Evaluation of the Peri-Implant Epithelial Tissue of Implant Abutment Supporting Maxillofacial Prostheses. Int J Oral Maxillofac Implants 9:197-206
- 3. GRANSTRÖM G, JACOBSSON M, TJELLSTRÖM A (1992): Titanium implants in irradiated tissue: Benefits from hyperbaric oxygen. Int J Oral Maxillofac Implants 7:15-25
- 4. HOLGERS K-M, THOMSON P, TJELLSTRÖM A, ERICSSON L E, BJURSTEN L-M (1994) Morphologic evaluation of clinical long-term percutaneous titanium implants. Int J Oral Maxillofac Implants 9:689-697
- 5. MOY P K, LUNDGREN S, BEUMER III J, CASTRO D (1993): Stabilization of craniofacial prostheses using osseointegrated titanium implants. Laryngoscope 103:1399-1405
- ROUMANAS E, NISHIMURA R, BEUMER III J, MOY P, WEINLANDER M, LORANT J (1994): Craniofacial Defects and Osseointegrated implants: Six-Year Follow-up Report on the Success Rates of Cranoifacial Implants at UCLA. Int J Oral Maxillofac Implants 9:579-585
- 7. TOLMAN D E, TAYLOR P F (1996): Bone-anchored craniofacial prosthesis study. Int J Oral Maxillofac Implants 11:159-168
- 8. TVETEN S, WEISCHER T, MOHR C (1997): Primary soft tissue covering and specific recall of endosseous implants in the irradiated orbita. Mund kiefer GesichtsChir 1,289-293

This Poster was submitted on 15.05.01 by PD Dr. med. dent. Thomas Weischer.

Correspondence address:

PD Dr. med. dent. Thomas Weischer Universitätsklinik für Mund-, Kiefer- und Gesichtschirurgie Essen Hufelandstraße 55 45122 Essen

Poster Faksimile:

Close transmission of the second sec	Distribution of the second of the secon	Patients Presentation		Discussion
		No protein rest builds del cavitalisa ingente las statuting exervers fu eras. In ore spectro public, status de cavitas indexes of de, monor real para official para entre publica ingente a statution de la cavita ingente latera en las escalaras, apares, insuoce and transmit aport, fainter a de exercisa in the escalaras, apares, insuoce and transmit aport, fainter a de exercisa in the escalaras, apares, insuoce and transmit aport, fainter a de exercisa in the escalaras, apares, insuoce and transmit aport, fainter and transmit fainter interpart, apares, insuoce and transmit aport, fainter and transmit fainter interpart, insuoce and transmittaria escalarad particu- tion and transmittaria approximation and transmittaria escalarad particu- tion approximation approximation and insuper parameter para escalarad parameter durage approximation and insuper parameter parameter fuel compares approximation and transmittaria escalarad parate- tion approximation approximation and insuper parameter parameter fuel exercisaria approximation and insuper parameter parameters approximation parameter insuper insuper transmittaria and insuper parameter parameters approximation parameter insuper insuper transmittaria and insuper parameter parameters approximation approximation and insuper parameters and insuper parameters approximation and approximation and insuper parameters and in the captor in- paremeter insuper insuper transmittaria de insuper parameters and in the captor in- mation approximation and approximation and insuper parameters approximation and approximation in same transmittaria insuper transmittaria de insuper parameters and in the captor in- mation approximation and approximation approximation and insuper parameters and in the captor in- mation approximation and approximation and approximation approximation approximation in same transmittaria insuper transmittaria and induce approximation and approximation approximation approximation and approximation approximation approximation and approximation approximation approximat	Consequences prior the photon steps of propertic space potential more processing the steps of t	In the matrix sector index track destinated the according loss of tracks registrance parket on the transports. Strength control for the according of controlled interview general strength control for the according of controlled interview general strength control for the according of controlled interview general strength control for the according of controlled interview and an interrup control for the according to the according to the according to the according to the according according to the according to the according to the according to the according to the according to the according to the according according to the according to the according to the according according to the according to the according to the according according to the according to the according to the according according to the according to the according to the according to the according according to the according to the according to the according according to the according to the according to the according to the according to according to the according to th
		ৰ্ত্ত		
1.1 Sector import expense to reactification and construction are here been owned: a NGC beam, Philippi AA, Bennetter, Ganzary & Bohaman etc. Note Brooke Converting Sector, I. South Spece. Discovery (Wederburg Sectorian).	Fig. 2: 17 years we near others: this a the surgest tractions of the phone and particular children removes execution couples, possible memory and frances: A spin tractioner stor gate was used for storage the select Appendix segments of the couple and tractical and provide the unsublicities while the unsublicities of the select the selection of the unsublicities of the selection of the s	Fig. 1a /b implicit posters and major is similar way determined by previous particular posterior and posterior and an only in mark calcular where the other ways and and an other ways replaced where the end of the terminal posterior ways posterior detailing was searched in an facture. Due controls exercise implicits wave posterior detailing was searched in an facture.	Fig. 4 Radioplash showing 54 placed takismi inspirate in the carried by home and	Pg. 2 Padagraph arrange the packet Marinee implicits in the planner by indee
				R
	Fig. 7.6. It should also substitutes within the sum assessments with the sum magnetic Tanakan magnetics are associated with tanking south the summary advantages and a tanking of softward of the site registration tanks are summarized and reduced languate and construction. This temperature a sense for particular based and the tanking grade tank as participant participant.	The limit descent first single information the optimizer source optimizers and the second state of the sec	Fig. 1: Marchinest og it stil Land den Ruffseit operaties and santone met	Fig. 15 Mandoment og måls Frank av Extract connect antiller met store and Preprostretic Surgery, April 15-17, 1999, San Dego.