

Int Poster J Dent Oral Med 2002, Vol 4 No 1, Poster 117

International Poster Journal

# Prospective Evaluation of an Adjustable Bone Fixation System for the Sagittal Split Ramus Osteotomy

**IP** 

Language: English

**Authors:** Dr.Dr. Sirichai Kiattavorncharoen<sup>1</sup>, Dr.Dr. Christian Kleier<sup>2</sup>, PD Dr.Dr. Johannes Kleinheinz<sup>2</sup>, Prof.Dr.Dr.Dr.h.c. Ulrich Joos<sup>2</sup> <sup>1</sup>Department of Oral and Maxillofacial, Faculty of Dentistry, Mahidol University, Bangkok, Thailand <sup>2</sup>Department of Cranio-Maxillofacial Surgery, Westfälische Wilhelms-Universität Münster, Germany

### Date/Event/Venue:

18-23 Jan. 1998 The 20th Asia Pacific Dental Congress Bangkok, Thailand

#### Introduction

Stabilizing of the fragments after sagittal split osteotomy is usually performed by means of rigid or semi-rigid fixation to avoid maxillomandibular-fixation (MMF). Sometimes this procedure leads to a malpositioning of the fragments with resulting "immediate postoperative relapse" or temporo-mandibular joint (TMJ) disturbances.

Therefore, we developed a new bone fixation system which allows a three-dimensional adjustment even after fixation of the fragments. The use of soft titanium and a special configuration of the system avoid the dislocation of the mandibular condyle. Aim of the present study was the prospective evaluation of the TMJ-function in patients who underwent sagittal split osteotomy and in which the new bone fixation system was used.

### **Material and methods**

47 patients who underwent sagittal split osteotomy were included in the study over a 2-year period of time. Patients with syndromes and patients with clinical of axiographical evidence of myoarthropathies were excluded. Within the study group there were 22 females and 25 males with an age distribution between 16 and 46 years and a mean vaule of 26.3 years. Of these patients, 22 were treated for mandibular prognathism and 25 for mandibular retrognathism. The patients were examined pre-operatively (T0), 6 month postoperatively (T1) and 12 months post-operatively (T2).

All of the patients underwent a clinical examination at T0, T1 and T2 including the assessment of the TMJ-function. Axiographies with the String Condylocomp LR3 were performed at the same time using individual paraocclusal trays. The movement of the condyles were recorded three-dimensionally for mouth-opening, protrusion and mediotrusion.

### Results

TMJ-symptom were found in 6% as crepitus and in 2% as clicking. The clinical examination did not elicit any dysfunction of the masticatory muscles. Disturbances of the neurosensory function were diagnosed in 8% as hypaesthesia and in 6% as paraesthesia of small areas within the lower alveolar nerve distribution. The results for maximal mouth-opening by recording the inter-incisal distance (IID), for maximal protrusion and laterotrusion showed a mean IID of 45.8 mm pre-operatively, 42.8 mm 6 months post-operatively and 44.6 mm 12 months post-operatively. A little restriction after 6 months was almost completely compensated after 12 months which was similar for the protrusion and laterotrusion. The differences were not significant.

Even the analysis for patients with mandibular prognathism and mandibular retrognathism respectively revealed little differences which were not significant.

18

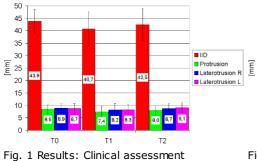

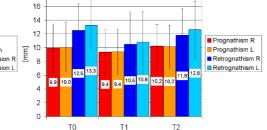

Fig. 2 Results: Condylar path length (Mouth-opening)

Fig. 2 shows mean values of the condylar path length for mouth-opening at T0-T2. The little non significant decrease at T1 for mandibular retrognathism was almost reduced at T2. At the same time a little increase for mandibular prognathism was noted. The mean values of the condylar path angles for mouth-opening revealed no significant changes for mandibular prognathism. Similar values for mandibular retrognathism at T0 showed an increase at T1 and T2. Analysis of the protrusion revealed different pre-operative values depending on the diagnosis. An increase of post-operative values was noted for mandibular prognathism at T1 (Fig. 3). The decrease for mandibular retrognathism at the same time was significant. Differences at T2 were significant as well with a further increase for mandibular prognathism and a decrease for mandibular retrognathism respectively. No significant changes were found regarding the condylar path angles for mandibular prognathism. A significant increase instead was found for mandibular retrognathism at T1 and T2 (Fig. 4).

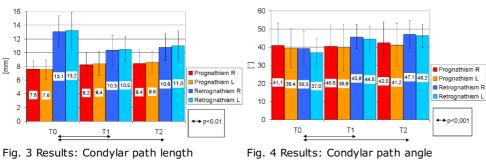

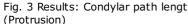

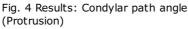

### Discussion

The present prospective study revealed no relevant post-operative differences regarding the clinical findings and the data for mouthopening, protrusion and laterotrusion.

Axiographical analysis of the condylar path length of the protrusion showed a decrease of mobility for mandibular retrognathism at T2 of 17%. An increase of mobility at the same time for mandibular prognathism of 12% was found. The results support that the hypomobility of the condyles is a problem of the mandibular advancement which was already described by Storum and Bell, Aragon et al., and Zimmer et al. In comparison the decrease found in the present study is small but still statistically significant. Also the increase of mobility after mandibular set-back was described in the literature. The results support the hypothesis of adaptions within the supraomohyoid muscle complex after mandibular advancement described by Carlson et al. The analysis of the condylar path angle gives additional support because the significant increase of the angle after mandibular advancement can be explained by a restriction of the condylar path mainly in the horizontal plane caused by an increased tension within the supraomohyoid muscle complex.

### Conclusion

Orthognatic surgery requires a typical adaption within the TMJ-function and the masticatory muscle complex function which is related to the movement of the mandible after sagittal split osteotomy. The evaluation of the adjustable bone fixation system without application of a condyle positioning deviced showed no clinical or axiographical changes which were related to the method or material. Disturbance of the TMJ-function caused by the bone fixation system were not identified.

### References

- 1. Aragon SB, Van Sickels JE, Dolwick MF, Flanary CM. The effects of orthognathic surgery on mandibular range of motion. J Oral Maxillofac Surg 43, 938 (1985).
- 2. Carlson DS, Ellis E III, Cachew PC, McNamara JR. Adaptation within the suprahyoid muscle complex after mandibular advancement. J Dent Res 63, 220 (1984).
- 3. Scheerlinck JPO, Stoelinga PJW, Blijdorp PA et al. Sagittal split advancement osteotomies stabilized with miniplates. A 2-5 year follow-up. Int J Oral Maxillofac Surg 23, 127 (1994).
- 4. Storum KA, Bell WH. Hypomobility after maxillary and mandibular osteotomies. Oral Surg 47, 7 (1984).
- 5. Zimmer B, Schwestka R, Kubein-Meesenburg D. Changes in mandibular mobility after different procedures of orthognathic surgery. Eur J Orthod 14, 188-197 (1992).

This poster was submitted by Dr.Dr. Sirichai Kiattavorncharoen.

**Correspondence address:** Dr.Dr. Sirichai Kiattavorncharoen Department of Oral and Maxillofacial Surgery Faculty of Dentistry Mahidol University Yothi Street Bangkok 10400 Thailand



## PROSPECTIVE EVALUATION OF AN ADJUSTABLE BONE FIXATION SYSTEM FOR THE SAGITTAL SPLIT RAMUS OSTEOTOMY

Kleier, C., Kiattavorncharoen, S., Kleinheinz, J., Joos, U.

j 

Department of Oral and Maxillofacial Surgery Westfalische Wilhelms-University of Münster, Germ ny

(Director: U. Joos MD, DDS, PhD)

#### INTRODUCTION

Stabilizing of the fragments after sagital spit ostectomy is usually performed by means of rigid or semi-rigid fluation to avoid maxile-manibular-fostion (MMP). Sometimes this percedure leads to a majorositoming of the fragments with resulting "immediate post-operative telepse" or temporo-manibular joint (TMJ) disturbances.

resulting immediate post-optracve receive a seven which allows a three-disturbances. Therefore, we developed a new bone fluction system which allows a three-dimensional adjustment zwa attern fluction of the forgements. The use of soft thenium and a special configuration of the system avoid the dislocation of the manifoldiar configuration of the system avoid the dislocation of the manifoldiar configuration of the system avoid the dislocation of the manifoldiar configuration of the system avoid the dislocation of the manifoldiar configuration of the system avoid the dislocation in patients who underwest suggitat split osteotomy and in which the new bone floation system was used.

#### MATERIALS AND METHODS

MATERNALE AND METHODE AT policits two undervest sqattal split obtencing were included into the study over 3-2year peolod of time. Patients with syndhesis and spatients were disculad or solographical evidence of myoarthropathiss were excluded Whitin the study proto there were 22 females and 25 males with an age distribution between 16 and 49 years and a mean value of 23 years. Of these patients, 22 were treated for manibular peopletisme and 25 four manibular retrographism. The patients were examined on pro-operative/(TI) and 12 months pototoperatively (T2) Autor to additional table in the state of the state of the ophytecome 143 were particular table in options and isolated the String Conditionent were particular table in options and isolated. The movement of the condyses were recorded three-dimensionally for mouti-opening, protrusion and medio-busion.

#### RESULTS

TAL-symptoms were found in 8 % as creptus and in 2 % as clicking. The clinical examination did not elicit any dynamics of the masticatory matches. Due to the term of the second second

Fig. 1 Results: Clinical assessment Fig. 2 Results: Condylar path length (Mouth-opening) Fig.2 shows mean values of the condylar path length for mouth-opening at T0-T2. The little non significant decrease at T1 for mand-bular relognativism was almost reduced at T2. At the same time a little increase for mandibular progra-

1.2. The interview of the conduct process of the analytic of manobular programmetry was noted. The conduct programmetry was noted. The mean values for manobular programmetry values for manobular programmetry values for manobular programmetry values for manobular programmetry and the product of never programmetry values for manobular differences at T1 and T2. Analytic of the production neverable different programmetry values note for manobular programmetry and the production neverable different programmetry and the production neverable different programmetry was noted for manobular techniques of the excession for manobular programmetry and the ame time was significant. Offerences at T2 were significant as well with a nutriter increase for manobular programmetry and the ecrease for manobular programmetry and the significant techniques and the decrease for manobular programmetry and the significant techniques are found regarding the conduct programmetry and the significant increase instead was found for mandibular reporting methyses at T1 and T2 (Fig. 4).

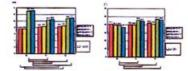

Fig. 3 Results: Condular path length Fig. 4 Results: Condylar path angle

DISCUSSION

The present prospective study revealed no relevant post-opensite differences regarding the clinical findings and the data for mouth-opensing, protrusion and latentitudion. Aviographical analysis of the condylar path length of the protrusion showed a decrease of mobility for mandicular relognations at 12 of 17 %. An increase of mobility at the same time for mandicular postabilism of 12 % was found. The results support that the hypomobility of the condyles is a problem of the mandi-bular advancement which was valuedly described by Source and Beil, Aragon et al. and Zimmer et al. In comparison the docease found in the present study is smaller but still statistically significant. Note the increase of mobility after mandi-ed daptions which the support described by Source on other mandi-ed daptions which the support of the condylar path angle gives difficult support backs the significant increase of the angle after mandity in the extrema time caused by a restriction of the condylar path angle supprocomolypoint muscle complex support backs of the support path angle plane and support backs the significant increase of the source path angle plane substances the significant increase of the source path angle plane substances the significant increase of the source path angle plane substances the significant increase of the source path angle plane substances the significant increase of the source path angle supersonation of the condylar path angle supersonation of the condylar path angle supersonation within the supersonation within the supersonative in the source and plane caused by an increased tension within the supersonative in the source and plane caused by an increased tension within the supersonative in the source and plane caused by an increased tension within the supersonative in the source and plane caused by an increased tension within the supersonative in the source and plane source and plane source and plane source and the source and plane source and the source and plane source and the

#### CONCLUSION

Othogratic surgery requires a typical adaption within the TMJ-function and the massicatory muscle complex function which is related to the movement of the mandble after signilar split caterotry. The evaluation of the adjustable bone fination system without application of a condytar positioning device showed no clinical or associational changes which were related to the matched or material Distutiones of the TMJ-function caused by the bone fuzion system were not jettified.

#### REFERENCES

- Aregon, S. B., Van Stokela, J. E., Dohsich, M. F., Flaney, C. M.: The effects of onographic service mandfalular range of motion. J Crail Manifette Surg 4, 599:1993.
  Gerken, D. S., Ellis, E. H. Cochou, P. O., McNamere, J. R.: Adoptiona within the supplying imusice complex after mandfalurar advancement. J Dent Res 63, 320 (1994).
  Schwartion, J.P.O., Staeling, P.J.W., Bijdorg, P.A. et al.: Segmatic split advancement ostactomics stabilized with minipitetes. A 2-8 year follow-up. Int J Onal Maulifold: Carg. 23, 127 (1994).
  Strum, K.A., Bell, W.H.: Hypomobility after maxiliary and mandfalular ostacomics. Onal Surg 47, 7 (1984).
  Zhamer, B., Schwestek, R., Kubein-Meesenburg, D.: Changes in manifoldar mobility after different procedures of omographic surgery. Eur J Orthod 14, 168-187 (1982).