

Int Poster J Dent Oral Med 2003, Vol 5 No 02, Poster 170

Recommendations on age diagnostics of living persons in criminal proceedings

age diagnostics by order of the court. a case report

Language: English

Authors: Dr.med. Dr.med.dent. Claus Grundmann, German Academy of Forensic Odonto-Stomatology (AKFOS) Dr.med. Dr.med.dent. Klaus Rötzscher, German Academy of Forensic Odonto-Stomatology (AKFOS)

Date/Event/Venue:

2-7 September 2002 16th Meeting of the International Association of Forensic Sciences Montpellier, France

Introduction

Very often, groups - more than 50 people - are illegally brought across the borders into the Federal Republic of Germany. Many of those people, of course, remain jobless and without income. Most of them find their way to illegal jobs or into the world of crime. The number of foreigners without a documented or even registered date of birth is increasing.

Objectives

An increasing number of arrested young people lead to more expertise by dentists, respectively interdisciplinary expert teams to eliminate the question whether juvenile deliquents become a case for prosecution or not.

Material and Methods

Presently, three existing methods of age estimation on living people are applied: morphological, radiological and dental examinations.

Legal background:

Whenever x-rays are needed (in these cases without medical indication), i.e. to proof the development - maturation - of the third molar judge's decision is required in Germany:

- · § 81a StPO code of criminal procedure
- § 24,2 RöVO decree of x-ray-treatment
 - 1. X-rays are allowed only for the use in medicine, dentistry and
 - 2. in special cases of crime control (see § 81a StPO).
 - 3. the examination is available without consent of the deliquent, when ordered by the judge.
- · External examination of the deliquent (height, weight, sexual maturity etc.):

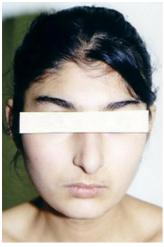

Fig. 1 Head en face: Black coloured hair with a fine moustache

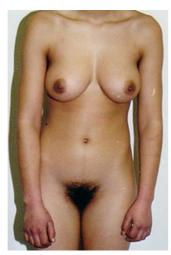

Fig. 2 Body en face (torso)

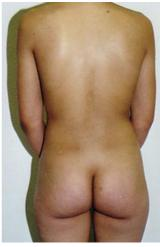

Fig. 3 Body from reverse (torso) with typical femal hips, height 157 cm, weight 52,0 kg

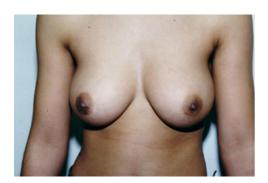

Fig. 4 Sexual maturity: Mammae fully developed, papillae pigmented

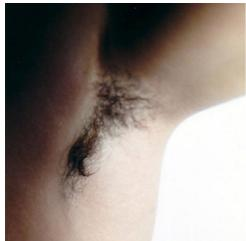

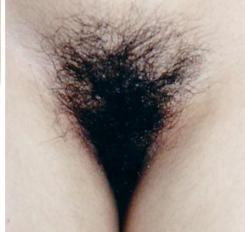

Fig. 5 Armpit haired

Fig. 6 Pubis: female characteristics fully developed.

 \cdot Oral examination including dental status and OPG

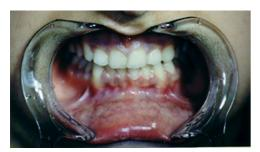

Fig.7 Jaws in occlusion

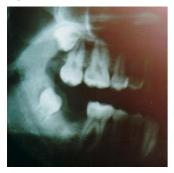

Fig.8 OPG of the right molars. Tooth 47 is missing.

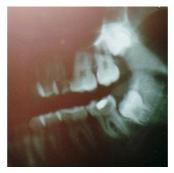

Fig.9 OPG of the left molars.

The third molars female stages developed (by DEMIRJIAN) -

KAHL / SCHWARZE define stage E:

Tooth $18\ 15,6\ \pm\ 1,9$

Tooth 28 15.9 \pm 1.2

KAHL / SCHWARZE define stage F regarding the female wisdom teeth with an age (in years) :

Tooth 18 17,5 \pm 4,0

Tooth 28 $16,7 \pm 3,5$

Tooth 38 $16,7 \pm 3,5$

Tooth 48 17,4 \pm 3,1

· Roentgenogram of the wristbone

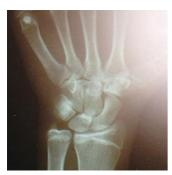

Fig. 10 Epiphysial lines of ulna and radius are still smooth marked. The interstices of ulna and radius are mostly ossified, but perceptible.

THIEMANN / NITZ and GREULICH / PYLE define the roentgenogram of the left wristbone belonging to a 15-16 years-old female.

· The combination of the mentioned methods leads to a better result.

Results

The sexual maturity of the examined female is completely finished. The osseal growth of the left hand is not completely finished. The growth of the roots of the wisdom teeth is also not completely finished. Considering all findings it can be decided, that the given day of birth (october 10, 1988) is not correct.

Conclusions

The expertise regarding the age of an accused female individual - the given date of birth: October 10, 1988. The statement of the real age is important for the proceeding. The given date is called in question. The expertise leads to results belonging to a 15-16 years-old female. Every year the working group proofs the practicability of the methods, points the way to the future and organises lectures regarding the results in research and in practice.

Literature

- Rötzscher K, Schmeling A, Geserick G, Kaatsch HJ, Marré B, Reisinger W, Riepert T, Ritz-Timme S, Rösing FW: Empfehlungen für die Altersdiagnostik bei Lebenden im Strafverfahren. Erarbeitet von der Arbeitsgemeinschaft für forensische Altersdiagnostik der DGZMK und der DGRM. Dtsch Zahnärztl Z 2000, 56,10: 573-574
- Rötzscher K, Schmeling A, Geserick G, Kaatsch HJ, Marré B, Reisinger W, Riepert T, Ritz-Timme S, Rösing FW: Recommendations on Age Diagnostics of Living Persons in Criminal Proceedings. Elaborated by the German interdisciplinary working group for age diagnostics. Newsl IOFOS 2001, 23,1: 8-9

Abbreviations

AGFAD - Arbeitsgemeinschaft für Altersdiagnostik - German Working Group for Age Diagnostics

AKFOS - Arbeitskreis für Forensische Odonto-Stomatologie - German Academy of Forensic Odonto-Stomatology

OPG - Orthopantomogramm - orthoradiogram

RöVO - Röntgenverordnung - decree of x-ray-treatment

StPO - Strafprozessordnung - code of criminal procedure

This Poster was submitted by Dr.med. Dr.med.dent. Claus Grundmann.

Correspondence address:

Dr.med. Dr.med.dent. Claus Grundmann.
German Academy of Forensic Odonto-Stomatology (AKFOS)
Arnikaweg 15
D-47445 Moers
Deutschland

Poster Faksimile:



RBEITSKREIS FÜR FORENSISCHE ODONTO-STOMATOLOGIE

RECOMMENDATIONS
ON AGE DIAGNOSTICS
OF LIVING PERSONS IN
CRIMINAL
PROCEEDINGS.
A CASE REPORT
Rôtzscher K, Grundmann C







Whenever i Fuys are needed of in these cases without necess indications), i.e. to proof the development - malaration - of necessary and a several resources of the necessary of

Fig. 4 Second Institute Vision 1902 D. No. 1902 D. No.







Tooh 19 15.6 × 1.9, 28 15.9 × 1.2 (AAA), SCHWARZ, defen stop (1), Tooh 19 17.9 × 4.0, 29 16.7 × 1.35, 39 17.4 × 3.3, 49 17.4 × 3.5, 40 17.4 ×





