

Int Poster J Dent Oral Med 2003, Vol 5 No 03, Poster 185

Modified distraction protocols in vertical distraction osteogenesis

Is an improvement of bone quality possible?

Language: English

Authors:

Dr. med. Frank Christian Lazar, Privatdozent Dr. Dr. Bernd Klesper, Dr. Dr. Matthias Siessegger, Professor Dr. Dr. Joachim E. Zoeller Klinik und Poliklinik für zahnärztliche Chirurgie und für Mund-, Kiefer- und Plastische Gesichtschirurgie, Klinikum der Universität zu Köln Professor Dr. Dr. Johannes Hidding

Klinik für Mund-, Kiefer- und Gesichtschirurgie, Bethesdakrankenhaus, Mönchengladbach.

Date/Event/Venue:

June 14-16th, 2001 3rd International Congress of Craniofacial and Maxillofacial Distraction Meridien Montparnasse, Paris, France

Introduction

Vertical distraction osteogenesis (VDO) has become an important technique to improve vertical height and width of the atrophic mandible/ maxilla. The creation of new bone within the distraction gap is the major effect of distraction itself. Improvements of the basic technique have been described during the last decades. Positive effects of modified distraction protocols like callusmassage, distraction-compression-technique, dynamisation etc. on bone quality and healing process have been widely published in the field of orthopaedic surgery. The use of modified protocols for VDO in our field has not been published yet. However there is a wide range of imaginable applications and modifications of these concepts. Patients presenting with (infected) non-unions, irradiated patients and those suffering from depressed healing tendency like old patients require different treatment protocols rather than the (original) Ilizarov distraction protocol.

Step 1: vertical distraction, callusmassage

Panoramic radiographs

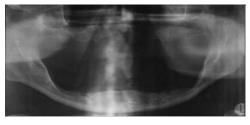

65-year-old, edentolous male patient prior to Tight mandibular non-union after removal of ablative tumour therapy and pre-op radiation a reconstruction miniplate (Manufacturer: (gingival ulcer located in the right, lower mandibular region).

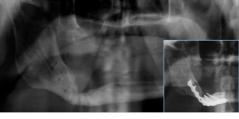

Fig. 2: Martin Medizintechnik Tuttlingen, Germany), small picture: shows reconstruction plate.

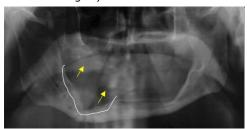

Treatment plan: vertical alveolar distraction

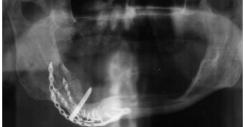

Following placement of a TRACK 1.5 vertical distractor prior to distraction and in combination with an additional supporting miniplate for higher stability (TRACK 1.5, length: 15 mm, Manufacturer: Martin Medizintechnik Tuttlingen, Germany)

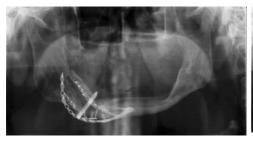

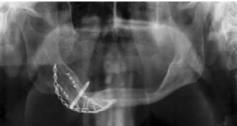

Fig. 5: After distraction and callusmassage, showing 4-months postdistraction, showing vertical elevation of 11 mm after callusmassage, consolidation not yet visible. consolidation of the regenerate

Fig. 6: calcification as a sign of complete

Step 2: horizontal distraction

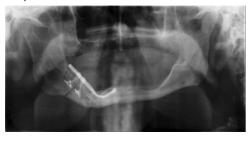

Fig. 7a: After removal of the vertical distractor, the cortical bone structure presented substantially enough to attach a second horizontal distractor (MOD line, Manufacturer: Martin Medizintechnik Tuttlingen, Germany) for additional compensation in the saggital plane (panoramic radiograph and intraoral

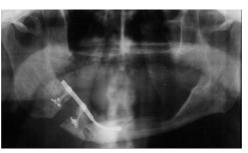

Fig. 7b: Subsequent distraction resulted in 13 mm elongation in the saggital plane (panoramic radiograph postdistraction)

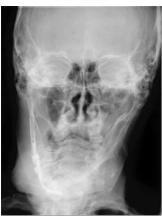

photograph)

Predistraction frontal radiograph showing facial asymmetry



Postdistraction frontal photograph showing improved facial symmetry

Material and Methods

Two clinical cases will be presented as examples for possible applications.

Case 1

A 62-years old male patient presenting with a non-union of the right lateral mandible combined with a vertical defect after ablative tumour surgery and moderate preoperative irradiation (50 GY) underwent TRACK 1.5 distraction. Following a delayed latency period of 10 days distraction started at a rate of 0.5 mm twice daily followed by a compression of 1.0 mm for a 4-day period and a redistraction to a total length of 10 mm. 5 reiterations each as a complete compression-and-re-distraction-process were performed.

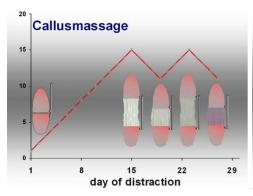

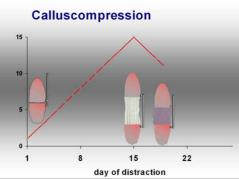

Protocol I for callusmassage, during this specific period the transport segment is moved backwards and forwards gradually a certain number of times (1 cycle = two 360° anti-clockwise turns/ day) over 4 days, then a redistraction a period of 4 days which is incorrect) upwards back to the final position resulting

in a cyclic, low-frequency stretching of the

Protocol II for calluscompression, the transport segment is moved backwards in one single step (3-4 mm) with no re-distraction following (diagram shows compression backwards over

Case 2

regenerate

A 71-years old female patient underwent TRACK 1.5 distraction for the correction of vertical mandibular atrophy. A 3,5 cm big alveolar segment had been osteotomised and distracted at a rate of 0,25 mm 4 times daily following a conservative latency period of 7 days. Compression of 4 mm (single step!) and re-distraction were performed after additional 5, 21 and 35 days.

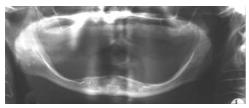

panoramic radiograph prior to vertical distraction of a severe atrophic mandible

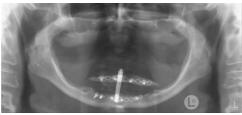

panoramic radiograph after vertical distraction prior to the consolidation period

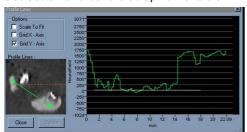

Day 5 after distraction, pre-compression CT Day 5 after distraction, post-compression scan, cross-section through the distracted mandible, measurement of bone density and distances

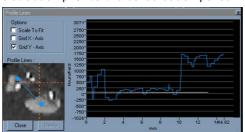

CT scan, cross-section through the distracted mandible, measurement of bone density and distances

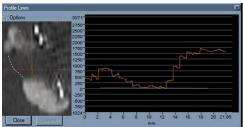

Day 21 after distraction, pre-compression CT scan, cross-section through the distracted mandible, measurement of bone density and distances

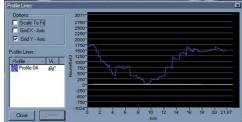

Day 21 after distraction, post-compression CT scan, cross-section through the distracted mandible, measurement of bone density and distances

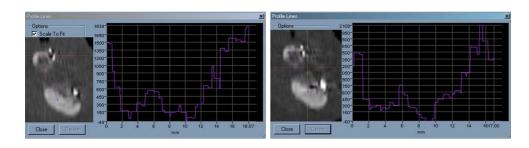

Day 35 after distraction, **pre**-compression CT scan, cross-section through the distracted mandible, measurement of bone density and distances

Day 35 after distraction, **post**-compression CT scan, cross-section through the distracted mandible, measurement of bone density and distances

Results

Case 1:

No signs of infection or increased mobility of fragments were noted in the consolidation period that lasted 16 weeks. At the time of reintervention intraoperative exposure of the distracted area revealed a complete osseous consolidation that had been noticed also in x-ray control prior to the removal. Indeed a simultaneous second step distraction for horizontal correction of the existing asymmetry was possible by fixing the distractor's screws into the previously distracted bone.

Case 2:

CT-scans showed an early effect and increase in bone density and an extended outline of the regenerate especially between week 3 and 5 post distraction.

Conclusions

Modifications of the original distraction protocol for vertical distraction osteogenesis seem to be most efficient under depressed healing conditions. The first clinical applications lead to the necessity for a controlled experimental evaluation of the numerous possibilities of dynamisation.

Literature

Literature is available from the author, Dr. med. Frank Christian Lazar.

Abbreviations

VDO = Vertical distraction osteogenesis

This Poster was submitted by Dr. med. Frank Christian Lazar.

Correspondence address:

Dr. med. Frank Christian Lazar Klinik und Poliklinik für Mund-, Kiefer- und Plastische Gesichtschirurgie Klinikum der Universität zu Köln Kerpener Strasse 62 50937 Köln Germany

Poster Faksimile:



MODIFIED DISTRACTION PROTOCOLS IN VERTICAL DISTRACTION OSTEOGENESIS IS AN IMPROVEMENT OF BONE QUALITY POSSIBLE?



Lazar F1; Klesper B1; Siessegger M1; Hidding J2; Zoeller J E1

Introduction and Aims

Introduction and Aims

Vertical distraction osteogenesis (VDO) has become an important technique to improve vertical height and width of the atrophic mandble/ maxilia. The creation of new bone within the distraction gap is the major effect of distraction itself. Improvements of the basic technique have been described during the last decades. Positive effects of modified distraction protocols like collusmassage, distraction-compression-technique, dynamisation etc. on bone quality and healing process have been widely published in the field of orthopaedic surgery. The use of modified protocols for VDO in our field has not been published yet. However there is a wide range of imaginable applications and modifications of these concepts. Patients presenting with (infected) non-unions, irradiated patients and those suffering from depressed healing lendency like old patients require different treatment protocols rather than the (original) lizarov distraction protocol.

Step 1: vertical distraction, callusmassage

step 2: horizontal distraction

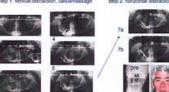

Material and Method

Two clinical cases will be presented as examples for possible applications.

Case 1

Case 1

A 62-years old male patient presenting with a non-union of the right lateral mandible combined with a vertical defect after ablative tumour surgery and moderate preoperative irradiation. (50 GY) underwent TRACK 1.5 distraction. Following a delayed latency period of 10 days distraction started at a rate of 0.5 mm twice daily followed by a compression of 1.0 mm for a 4-day period and a re-distraction to a total length of 10 mm, 5 reiterations each as a complete compression-and-re-distraction-process were performed. No signs of infection or increased mobility of fragments were noted in the consolidation period that lasted 16 weeks. At the time of reintervention intraoperative exposure of the distracted area revealed a complete osseous consolidation that had been noticed also in x-ray control prior to the removal, Indeed a simultaneous second step distraction for horizontal correction of the existing asymmetry was possible by thing the distractor's screws into the previously distracted bone.

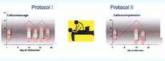

Case 2

A 71-years old female patient underwent TRACK 1.5 distraction for the correction of vertical mandibular atrophy. A 3.5 cm big alveolar segment had been osteotomised and distracted at a rate of 0.25 mm 4 times daily following a conservative latency period of 7 days. Compression of 4 mm (single stepl) and redistraction were performed after additional 5, 21 and 35 days. CT-scans showed an early effect and increase in bone density and an extended outline of the regenerate especially between week 3 and 5 post distraction.

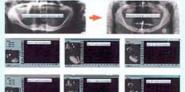

Conclusion

Modifications of the original distraction protocol for vertical distraction osteogenesis seem to be most efficient under depressed healing conditions. The first clinical applications lead to the necessity for a controlled experimental evaluation of the numerous possibilities of dynamication.