



Int Poster J Dent Oral Med 2003, Vol 5 No 03, Poster 191

# Immunohistomorphometry of VEGF-Levels in Periodontitis and Systemic Sclerosis (Ssc)

Language: English

#### **Authors:**

Dr. med. dent. Georg Gassmann, Prof. Dr. med. dent. habil. Wolf-Dieter Grimm ZMK Klinik, Abteilung für Parodontologie Universität Witten/Herdecke; PhD Sarah Geva

School of Dentistry, University of North Carolina at Chapel Hill, USA;

Prof. Dr. Statis Philippou

Institut für Pathologie, Augustakrankenanstalt, Ruhr-Universität Bochum;

PD Dr. med. dent. Jochen Jackowski

ZMK Klinik, Abteilung für Zahnärztliche Chirurgie, Universität Witten/Herdecke.

#### Date/Event/Venue:

05.-09.06.2002

International Congress of Periodontal Research, Molecular Determinants of Risk University at Chapel Hill, North Carolina, USA

## Introduction

Vascular endothelial growth factor (VEGF) as an angiogeneticic cytokine is a potent growth factor for endothelial cell proliferation (Kikuchi et al. 1998). Its level has been proven to be elevated in systemic sclerosis (SSc) as well as in periodontitis (Booth et al. 1998; Chapple et al. 2000; Harada et al. 1998).

# **Objectives**

It was the aim of this study to demonstrate whether VEGF-levels in immunostained gingival biopsies quantified by immunohistomorphometry may be regarded as a specific risk indicator for the progression of SSc with periodontitis in comparison to periodontitis alone.

#### **Material and Methods**

Within indicated surgical procedures (Fig. 1) biopsies were taken from 13 patients with SSc (Fig.2) leading to 29 preparations and from 8 patients with chronic periodontitis without SSc leading to 13 preparations.

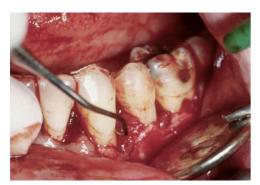

Fig.1: Indicated surgical prodedure within a patient with advanced periodontitis.

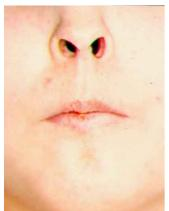

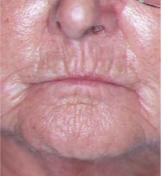

Fig. 2a: Patient with systemical sclerosis showing microstomia. Fig. 2b: Patient with systemical sclerosis showing perioral pleating.

Immunohistochemical testing was performed applying the monoclonal antibody anti-human VEGF Clone G 153-694 (Pharmingen, San Diego, CA92121,USA)(Fig. 3 and 4).

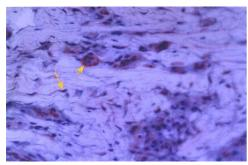

200X

Fig.3: Positive Immunohisto-chemical staining in a patient with periodontitis. The arrows are pointig to VEGF expression within the wall of a bloodvessel and around fibroblasts.

Fig.4: The slide preparation of a patient with SSc and periodontitis performs positively stained areas within blood-vessel walls and around fibroblasts too.

Transverse gingival sections from each patient sample were analyzed for VEGF expression evaluation.

The area of positive immunostaining in the gingival subepithelial connective tissue was measured using a microscope connected to a computerized video digital system (JAVA video analysis software, Jandel Scientific, Corte Madera, Ca) (Fig.5a and b) at a magnification of x100.



Fig.5a, b: As an example this figure demonstrates that the black areas in A show the positively stained areas from Fig.3 in a patient with periodontitis and Fig. 5b figuring the areas stained in the slide preparation of a patient with SSc and periodontitis from Fig.4.

For each sample five different areas were analyzed and the data were pooled to represent a mean value. The results were expressed in percentage of the positively immunostained area per total connective tissue area measuring 0.3615mm2. The data gained were combined in each group of patients to create a group mean and pooled estimate of standard error. The significance was evaluated applying the Mann-Whitney-U-test.

### Results

The mean percentage of the positively immunostained area for VEGF in SSc was  $7.6\%\pm2.2$  while measuring  $5.3\%\pm1.2$  for chronic periodontitis. The mean rank for SSc was 26.6 and 10.12 for periodontitis. The rank sum for SSc was 771.5 and 131.5 for periodontitis. Thus the difference was highly significant (p<0.001).

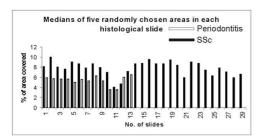

Fig.6: Periodontitis constantly provokes less staining.

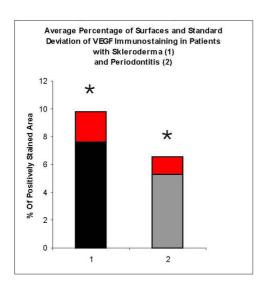

Fig.7: SSc and Periodontitis lead to a significantly higher expression of VEGF than periodontitis alone.

Tab.1: Mann-Whitney-U-Test

Disease	N	Mean Rank	Rank Sum	
SSc	29	26,60	771,50	
Periodontitis	13	10.12	131.50	

# **Conclusions**

Using quantitative immuno-histomorphometry reveals VEGF expression in gingival biopsies to be elevated more in SSc than in chronic periodontitis. Our results suggest to use VEGF as a mole-cular marker to distinguish between SSc associated with periodontitis and periodontal diseases alone. Thus further studies have been initiated with larger groups of patients to corroborate or confute that VEGF is a sufficient parameter for risk assessement in SSc progression in comparison to progression in periodontal diseases (Johnson et al 1999) .

## Literature

Kikuchi K, Kubo M, Kadono T, Yazawa N, IHN H, Tamaki K.: Serum concentrations of vascular endothelial growth factor in collagen diseases. Br J Dermatol 1998 Dec;139(6):1049-51

Harada M, Mitsuyama K, Yoshida H, Sakisaka S, Taniguchi E, Kawaguchi T, Ariyoshi M, Saiki T, Sakamoto M, Nagata K, Sata M, Matsuo K, Tanikawa K.: Vascular endothelial growth factor in patients with rheumatoid arthritis. Scand J Rheumatol 1998;27(5):377-80

Chapple CC, Kumar RK, Hunter N.: Vascular remodelling in chronic inflammatory periodontal disease. J Oral Pathol Med 2000 Nov;29(10):500-6

Johnson RB, Serio FG, Dai X.: Vascular endothelial growth factors and progression of periodontal diseases. J Periodontol 1999 Aug;70(8):848-52

Booth V, Young S, Cruchley A, Taichman NS, Paleolog E.: Vascular endothelial growth factor in human periodontal disease. J Periodontal Res 1998 Nov;33(8):491-9

# **Abbreviations**

SSc = Systemic Sclerosis VEGF = Vascular Endothelial Growth Factor

This Poster was submitted by Prof. Dr. med. dent. habil. Wolf-Dieter Grimm.

#### **Correspondence address:**

Dr. med. dent. Georg Gassmann Universität Witten/Herdecke ZMK Klinik, Abteilung für Parodontologie Alfred-Herrhausen-Straße 50 58448 Witten Germany



# Immunohistomorphometry of VEGF-Levels in Periodontitis and Systemic Sclerosis (Ssc)

G. GASSMANN'+, S. GEVA", W.-D. GRIMM", S. PHILIPPOU3, J. JACKOWSKI2

Dep. Periodontol. and Oral Surg. University of Witten/Herdecke, Dep. of Pathology, Augusta Krankenanstalt Ruhr-University of Bochum. Germany, School of Dentistry, University of North Carolina at Chapel Hill. uni)versität

Introduction and Aim;
Vascular enclothelial growth factor (VEGF) as an angiogeneticic cytokine is a potent growth factor for endothelial cell proliferation (Kiluchi et al. 1998), its level has been proven to be elevated in systemic selevasis (Boother at. 1998). Chapple et al. 2000, Harada et al. 1998; It was the aim of this study to demonstrate whether VEGF-levels in immunostationed ginglival biopsies quantified by immunohistomorphometry may be regarded as a specific risk indicator for the progression of SSo with periodontitis in comparison to periodontitis alone.

#### Materials and Methods:

Mitthin indicated surgical procedures (Fig. 1) biopsies were taken from 13 patients with SSc (Fig. 2) leading to 29 preparations and from 8 patients with chronic periodoritis without SSc leading to 13 preparations.





Immunaltistochemical testing was performed applying the monoclonal antibody anti-human VEGF Clone G 153-694 (Pharmagen, San Diego, CA92121, USA) (Fig. 3 and 4). Transverse ginglival sections from each patient sample were analyzed for VEGF expression evaluation.

The area of positive immunostaining in the gingival subspithelial connective tissue was measured using a microscope connected to a computerace video digital system (JAWA video analysis software. Jandel Scientific, Corte Madera, Ca) (Fig. Scientific) et a magnification of x100. For each sample five different areas were unstyzed and the data were pooled to represent a mean value. The results were expressed in percentage of the positively immunostained area per total connective tissue area measuring 0.3615mm. The data gained were combined in each group of patients to crede a group mean and pooled estimate of standard error. The stantics are was evaluated analytim tis Morni-Whitneysignificance was evaluated applying the Mann-Whitney-U-test.











Fig.5. As an example this figure demonstrates that the black areas in A show the positively stance areas from Fig.3 in a patient with periodects and B figuring the areas stance in the talk proportion of a patient with SSc and periodects from Fig.4.

Results:
The mean percentage of the positively immunostance area for VEGF in SSc was 76% a2 2 white measuring 5 3% 4.1.2 for thronc periodonisis. The mean rank for SSc was 26.6 and 10.12 for periodonisis. The area k sum for SSc was 77.5 and 131.5 for periodonisis. Thus the difference was highly significant (p<0.001).



10.0	Per	iodo	mitte.	001	518	tity	DISTAN	Ses.	1666	staring	

rei Venerale	25.0	25 E	near man	Exestquirane	4.37 p-928
			4:51.3		
		111	*		3
			á	-	- 2

Conclusion:
Using quantitative immunohistomorphometry reveals VEGF
expression in gingival biopsies to
be elevated more in SSc than in
orronic periodonitis. Our results
suggest to use VEGF as a molecular marker to distinguish
between SSc associated with
periodontitis and periodontal
diseases alone. Thus further
studies have been initiated with
larger groups of patients to
corroborate or conflue that VEGF
is a sufficient parameter for risk
assessement in SSc progression
in comparison to progression in
periodontal diseases (Johnson et
al 1909).