



Int Poster J Dent Oral Med 2011, Vol 13 No 3, Poster 549

Mesiodens in monozygotic male twins

Diagnosis and surgical therapy - Case Report

Language: English

Authors:

Simon Meißner, Prof. Dr. Andrea-Maria Schmidt-Westhausen, Charité Universitätsmedizin Berlin, zahnärztliche Röntgenologie und Chirurgie, CC 3 Oralmedizin, Berlin, Germany Dr. Harald Ebhardt, Zentrum für Oralpathologie, Potsdam, Germany

Date/Event/Venue:

June 02.-03., 2011 61. Jahrestagung der Arbeitsgemeinschaft für Kieferchirurgie Bad Homburg, Germany

Poster Award

Award for the best poster presentation

Introduction

The incidence of supernumerary teeth reported in the literature is 0.15 - 3.9% and it is five times more common in permanent dentition teeth. Mesiodens is defined as a tooth additional to the normal dentition, commonly seen in the maxillary arch, centrally located between the roots of the upper incisors. The overall incidence is 0.15% - 1.9%, with the ratio men to women being 2:1 [1]. Mesiodens is listed in WHO's ICD-10 classification under hyperodontia, code K00.1.

Objectives

The aim of this case report is the presentation of diagnostic and surgical treatment of mesiodens, including etiological factors in monozygotic twins.

Material and Methods

We report on two 10-year-old monozygotic male twins, one of whom was referred to our clinic for surgical removal of the mesiodens in the upper jaw, which was diagnosed using digital volume tomography (DVT Sirona Galileos) (Fig.1). Evaluation of the DVT in the upper jaw showed a rudimentary, inverted conical mesiodens centrally located between the root apices of teeth 11 and 21, cranially limited by a thin cortical lamina to the nasal floor. The medical history revealed a monozygotic twin brother and the occurrence of mesiodens in a third-degree relative on his father's side of the family. A monochorionic Gemini pregnancy was documented in the 36th week of pregnancy, with the first fetus weighing 300 grams more than the second. Radiographic imaging of the single maxillary anterior region of his twin brother also revealed a mesiodens in the same region. For further diagnosis a DVT (Sirona Galileos) was performed (Fig.2). The findings showed a varied location of the rudimentary, slightly enlarged, inverted and conical mesiodens in the same region, in mirror-symmetrical position relative to the median sagittal plane. Surgical removal of the mesiodens in both twins was performed under local anesthesia, using intrasulcular vestibular incision and minimally invasive osteotomy, (Fig.3-4). Surgical planning and orientation of mesiodens by means of DVT was imperative due to structures in the vicinity (incisor nerve and nasal floor) to reduce surgical trauma.

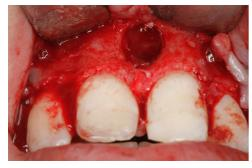

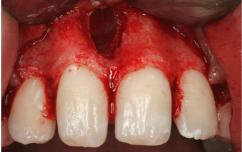

Fig. 1 Fig. 2

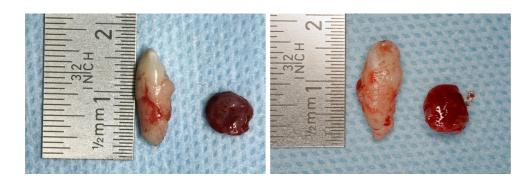

Fig. 3 Fig. 4

Results

Radiological diagnosis and evaluation

Findings Twin A: (Sirona GALILEOS DVT HC)

The rudimentary mesiodens was conically shaped, with a coronal translucency and showed no signs of root resorption of adjacent teeth. The mesiodens was inverted and the vestibular root tip with vestibular orientation was covered only by a thin cortical vestibular lamella. The coronal cutting edge of the mesiodens extended cranially into the corticalis of the nasal floor, with upward uninvolved basal nasal mucosa (Fig.5).

Findings Twin B: (Sirona GALILEOS DVT HC)

The rudimentary mesiodens was conically shaped and revealed no root resorption of adjacent teeth. However, coronal translucency was diagnosed. The mesiodens was inverted and the vestibular-oriented root tip was covered only by a thin cortical vestibular lamella. The coronal cutting edge of the mesiodens extended cranially into the corticalis of the nasal floor, with upward uninvolved basal nasal mucosa of the right nasal cavity (Fig.6).

Diagnosis of twin A

- Inverted mesiodens in the upper jaw.
- The distance of the mirror-image-like mesiodens from the center was slightly smaller than in twin B on the left (length 13.57 mm, width 4.85 mm).
- Mixed dentition of the permanent teeth presenting all dental germs.

Diagnosis Twin B

- Inverted mesiodens in the upper jaw.
- The distance of the mirror-image-like mesiodens from the center is slightly larger than in the case of twin A on the right (length 14.47 mm, width 5.72 mm).
- Mixed dentition of the permanent teeth presenting all dental germs.

Histopathology

Tissue biopsy taken from regio 11-21 (8x5x3mm) of twin A exhibited a cyst-like cavity lined by a 2-layered cubic epithelium with oval nuclei and eosinophilic cytoplasm (reduced enamel epithelium). Keratinization of the epithelial surface was not observed. The cyst wall was composed of a myxoid connective tissue with several small nests of odontogenic epithelium with no signs of inflammation. The finding was consistent with a follicular cyst (dental follicle) of a mesiodens (Fig.7).

The cyst 10x7x5mm of twin B from regio 11-21 was lined by a 2-layered cubic epithelium with oval nuclei and eosinophilic cytoplasm (reduced enamel epithelium). Neither keratinization of the epithelial surface nor horn lamellae in the cyst lumen were observed. The cyst wall consisted of matrix-rich connective tissue with morphologically normal fibrocytes. Within the cyst wall small nests of odontogenic epithelium with no signs of inflammation were noticed.

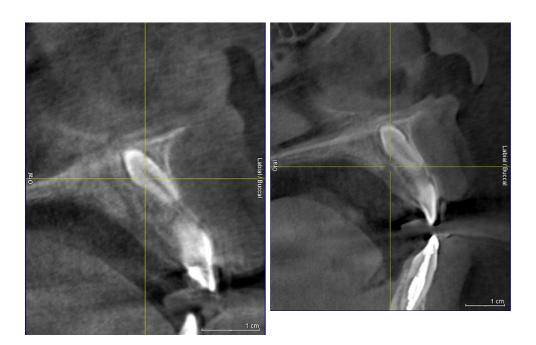

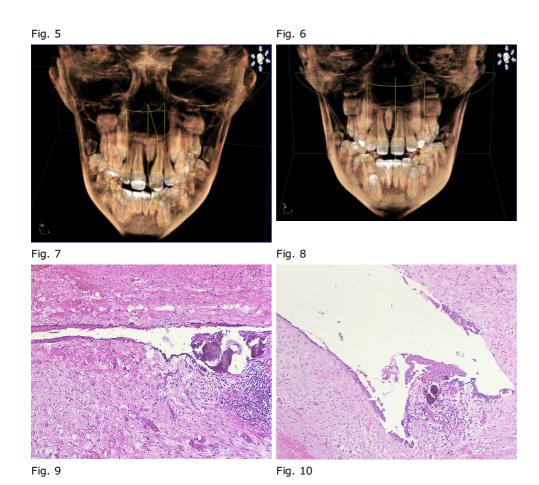

Conclusion

The occurrence of mesiodentes in twins is rare, only few case reports depicted in the literature can elucidate the etiology and a presumed genetic component. The absolute incidence of monozygotic twins is 3.5 - 4 per thousand pregnancies and is independent of maternal age or race and is similar in all populations [2]. The occurrence of mesiodentes in Asia and Sub-Saharan Africa is comparatively higher (2.7% to 3.4%) [3] [4]. An Australian study on 278 monozygotic twin pairs showed 9 cases of mesiodentes (3.2%), of which only one case showed concordant features. The review identified 11 case reports[5].

Regarding the etiologic background, a zygote that divides prior to lateral differentiation will produce identical monozygotic twins. The division of the blastocyst at a later stage can lead to increased levels of asymmetry. The different relationship of twins to each other within the membranes of the placenta has an impact on the respective axial asymmetries [5] [6]. The mirror image of unilateral mesiodentes occurring in twins has been described [7] [8] [9]. An autosomal dominant disorder with incomplete penetrance genes may play a role in the increased incidence among first-degree relatives [6]. Even small differences of epigenetic influences on tooth development may be responsible for differences in the expression in monozygotic twins [10] [11]. So far, several theories have been put forward for the formation of mesiodentes. These include the theories of atavism, the dichotomy / schizodontia, hyperactivity of the dental lamina, family history, asymptomatic autosomal dominant holoprosencephaly and environmental factors such as radiation, and the influence of exogenous epidermal growth factor [12] and vitamin A [13] [14].

Supernumerary teeth may occur in isolation or in combination with syndrome disorders such as cleidocranial dysostosis, associated with cleft lip and palate and the Gardner's syndrome. Anderson syndrome, Ellis-van Creveld syndrome, Ehlers-Danlos syndrome, Bloch-Sulzberger syndrome, Langer-Giedion syndrome [15] and Nance-Horan syndrome [16] are less common. Only 25% of the supernumerary teeth erupt spontaneously. So far, 278 cases of inverted mesiodentes have been reported in the literature [17]. Complications related to mesiodentes are eruption in the nasal cavity, retention and abnormal root development of permanent front teeth, crowding and development of diastema, as well as the emergence of follicular cyst or keratocystic odontogenic tumour, which may lead to root resorption and rotation of the adjacent teeth. Early diagnosis and treatment is required to avoid complications [18] [19].

A study comparing the diagnostic accuracy value for supernumerary teeth between traditional radiography and digital volume tomography (DVT) images showed a statistically significantly greater information content of DVT for the localization of pathological findings, signs of root resorption and for therapeutic planning [20].

In monozygotic twins with a positive family history of supernumerary tooth germs, a radiological examination of the twin sibling may reveal a similar condition. A DVT is helpful for three-dimensional diagnostics and surgical planning. DVT is an excellent tool for the surgical removal of the mesiodentes in terms of protecting adjacent structures and for deciding whether surgery should be performed before or after the commencement of the completed root development of permanent incisors.

Literature

- Russell KA, Folwarczna MA: Mesiodens--diagnosis and management of a common supernumerary tooth. J Can Dent Assoc 69:362, 2003
- Lauweryns I, Carels C, Vlietinck R: The use of twins in dentofacial genetic research. Am J Orthod Dentofacial Orthop 103:33, 1993
- 3. Zhu JF, Marcushamer M, King DL, Henry RJ: Supernumerary and congenitally absent teeth: a literature review. J Clin Pediatr Dent 20:87, 1996
- 4. Brown A: Supplemental and congenitally absent premolar teeth. Br Dent J 169:150, 1990
- 5. Runner MN: New evidence for monozygotic twins in the mouse: twinning initiated in the late blastocyst can account for mirror image asymmetries. Anat Rec 209:399, 1984
- 6. Seddon RP, Johnstone SC, Smith PB: Mesiodentes in twins: a case report and a review of the literature. Int J Paediatr Dent 7:177, 1997
- 7. Hunstadbraten K: [Anomalies in twins]. Quintessenz 16:71, 1965
- 8. Gysel C: [Mesiodentes in identical twins]. Rev Belge Med Dent 25:661, 1970
- 9. Carton A, Rees RT: Mirror image dental anomalies in identical twins. Br Dent J 162:193, 1987
- 10. Townsend GC, Richards L, Hughes T et al.: Epigenetic influences may explain dental differences in monozygotic twin pairs. Aust Dent J 50:95, 2005
- 11. Babacan H, Ozturk F, Polat HB: Identical unerupted maxillary incisors in monozygotic twins. Am J Orthod Dentofacial 138:498, Orthop 2010
- 12. Kronmiller JE: Spatial distribution of epidermal growth-factor transcripts and effects of exogenous epidermal growth factor on the pattern of the mouse dental lamina. Arch Oral Biol 40:137, 1995
- 13. Chan MY, Shifteh K, Shanske AL: Mesiodens, a new microform of holoprosencephaly? Am J Med Genet A 149A:268, 2009
- 14. Nanni L, Ming JE, Du Y et al.: SHH mutation is associated with solitary median maxillary central incisor: a study of 13 patients and review of the literature. Am J Med Genet 102:1, 2001
- 15. Rajab LD, Hamdan MA: Supernumerary teeth: review of the literature and a survey of 152 cases. Int J Paediatr Dent 12:244, 2002
- 16. Van Buggenhout G, Bailleul-Forestier I: Mesiodens. Eur J Med Genet 51:178, 2008
- 17. Canoglu E, Er N, Cehreli ZC: Double inverted mesiodentes: report of an unusual case. Eur J Dent 3:219, 2009
- 18. Marya CM, Kumar BR: Familial occurrence of mesiodentes with unusual findings: case reports. Quintessence Int 29:49, 1998
- 19. Fernandez Montenegro P, Valmaseda Castellon E, Berini Aytes L, Gay Escoda C: Retrospective study of 145 supernumerary teeth. Med Oral Patol Oral Cir Bucal 11:E339, 2006
- 20. Katheria BC, Kau CH, Tate R et al.: Effectiveness of impacted and supernumerary tooth diagnosis from traditional radiography versus cone beam computed tomography. Pediatr Dent 32:304, 2010

This Poster was submitted by Simon Meißner.

Correspondence address:

Simon Meißner

Charité Universitätsmedizin Berlin Campus Benjamin Franklin, CC 3 Oralmedizin, zahnärztliche Röntgenologie und Chirurgie Aßmannshauser Straße 4-6 14197 Berlin Germany



Bad Homburg, 02. - 03. Juni 2011

Jahrestagung der Arbeitsgemeinschaft für Kieferchirurgie
 Jahrestagung des Arbeitskreises für Oralpathologie und Oralmedizin





Mesiodens bei monozygoten männlichen Zwillingen: Diagnostik und chirurgische Therapie - Ein Fallbericht

P:1

Meißner S1, Ebhardt H2, Schmidt-Westhausen AM1

Zenfurm nur Untarpatunongen.

Einleitung
Dis Vorkommen von überzähligen Zähnen wird in der Literahur mit 0,15 3,9% und fürfinal häufiger für das Gebiss der zweiten Dentition angegeben.
Mesiodens beseichnet de Antige eines überzähligen Zähns in der Macilia,
zenträt zwischen den Wurzeln der oberen Inzisivi gelegen. Die
Gesamthäufighet wird mit 0,15% - 1,9% angegeben, wobei Männer
gegenüber Frauen in einem Verhältnis von 2:1 betroffen sind. Ziel dieses
Falberichtis sid de Darstellung von Diagnostik und operativer Tharagie von Mesiodentes unter Einbezzehung der möglichen äfologischen Faktoren in
Bezug auf monagygete Zwillinge.

Beaug auf monozygote zweunye.

Fallbericht
Wir berichtnon über zwei 10 Jahre alte monozygote Zwillingsbrüder, die beide in den Digitalen Volumentemographien zentral im Oberkiefer zwischen den Wurzelspitzen der Zalben 11 und 21 einen undermettiere, inwertierten und konischen Mesiodens aufwiesen, der nach kraniel nur durch eine dürne Lamelle Kortikals zum Nasenboden begrenzt wer. Zwilling B zeigte im Vergleich zum Zwillingsbrüder einen fast identischen, leicht ergrüßserten Mesiodens in gleicher, spingelsymmetrischer topografischer Lagebeziehung zur mitisteren Sagitäteibene. Die unter Lökalanästhesie untrageführen minmafismastern Osteotomien der Mesiodentes bei beiden Brüden, von vestibutär mittels intrasukulärer Schnittführung, verliefen komplikationsios (Abb.1-4).









The Manuface of Directions of Directions of Directions of Directions of Direction o









MATO-Y-O-My I Neueron Iste une verhalten

Histopathologie
Die Gewebstliche der Zwillinge A und B (Abb.9-10 HE-Färbung) zeiglen histologisch einen zystenlänlichen Holterharm ausgebleidet von einem Zjagigen küblichen Egitheil mit ovalem Zelleten und eosionphilem Zytopisama (reduziertes Schrnistepithol). Keine Verhornung der Ephteloberfläche. Die Zysterwand bestehend aus einem myselücit Bindegewebe mit einzelnen kleinen Nestern odorstogenen Egitheils. Reine Entzündung. Die Befunde passen zu einer folikulären Zyster (Zahrnistischen) bei Mesiodentes.





Alla Notaliza Jose Deling & 18

Alla Notaliza Jose & 18

Alla