



Int Poster J Dent Oral Med 2012, Vol 14 No 1, Poster 571

Prosthetic technique to chance the anterior crossbite and the esthetics

Language: English

Authors:

Dr. Oana-Cella Andrei, Removable Prosthetic Department, Faculty of Dentistry, University of Medicine and Pharmacy Carol Davila, Bucharest Romania

Date/Event/Venue:

22-25 April 2010

Balkan Stomatological Society (BaSS) 15th Congress

Introduction

A 54 years old partially edentulous female patient came to the office complaining of both esthetic and functional problems.

The clinical examination showed the abnormal labiolingual relationship between the maxillary and mandibulary incisors and canines (anterior crossbite) and the generalized mobility. The X-ray exam exposed dramatically periodontal loss partly due to the traumatic occlusion. This patient refused both orthognathic and implant options.

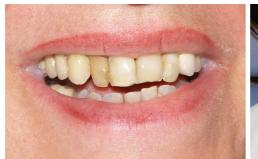

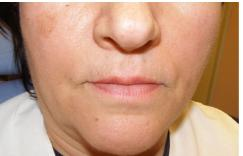

Fig. 1

Fig. 2

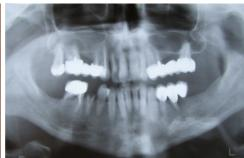

Fig. 3

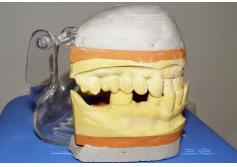

Fig. 4

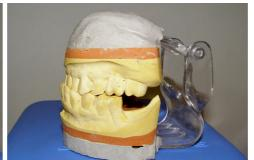

Fig. 5 Fig. 6

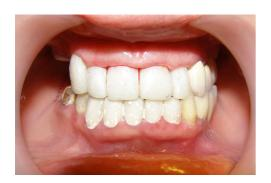

Fig. 7

Case Report

The patient needed a full mouth oral reconstruction. She accepted the prosthetic solution which was correcting the underbite - class 3 occlusion using porcelain fused to metal dental bridges and removable partial dentures. The occlusion has been functionally restored as a part of the prosthetic treatment. Photos, X-rays and mounted study models were used to document the case in the beginning. The occlusal vertical dimension was evaluated and it was decided to remain the same. The acrylic temporary bridges were constructed in order to keep the occlusal vertical dimension and to test the esthetic results.

The final prosthetic restoration implied two removable partial dentures with snap and magnets attachments. The patient wanted a better esthetic appearance so, accordingly, the color of the porcelain fused to metal crowns and bridges was brighter. Changing the anterior occlusion enabled her to change the smile habit from labial to a dental one, exposing the teeth without caring of the appearance. Due to the fact that the upper lip was better sustained, the facial and profile aspect improved.

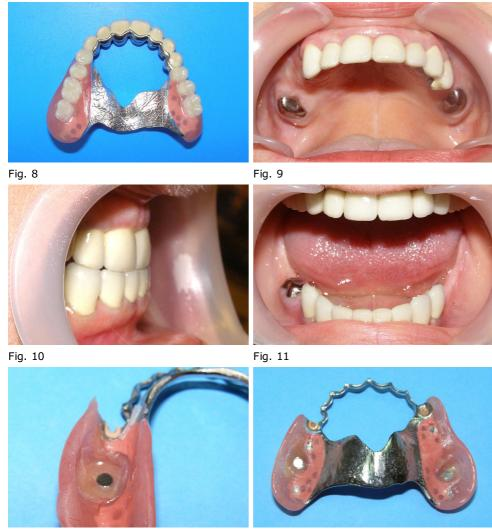

Fig. 12 Fig. 13

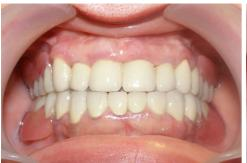

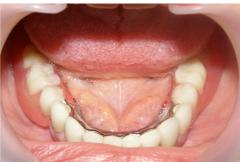

Fig. 14

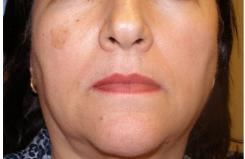

Fig. 15

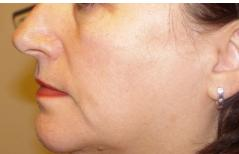

Fig. 16

Fig. 17

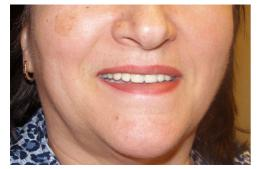

Fig. 18

Conclusions

The anterior crossbite occlusion was transformed using prosthetic methods in edge to edge occlusion in order to obtain space for the lingual bar, a better esthetic appearance and a more favorable transmission of the occlusal load to the roots. This procedure is an effective method for treating anterior dental crossbite.

This Poster was submitted by Dr. Oana-Cella Andrei.

Correspondence address:

Dr. Oana-Cella Andrei University of Medicine and Pharmacy "Carol Davila" Removable Prosthetic Department, Faculty of Dentistry Str. Branduselor nr.7 031254 Bucharest

Romania



PROSTHETIC TECHNIQUE TO CHANGE THE ANTERIOR CROSSBITE AND THE ESTHETICS



ANDREI OANA-CELLA, Farcasiu Alexandru-Titus

Removable Prosthetic Department, Faculty of Dental Medicine, Carol Davila University, Bucharest, Romania

INTRODUCTION

A 54 years old partially edentulous female patient came to the office complaining of both esthetic and functional problems.

The clinical examination showed the abnormal labiolingual relationship between the maxillary and mandibulary incisors and canines (anterior crossbite) and the generalized mobility.

The X-ray exam exposed dramatically periodontal loss partly due to the traumatic occlusion.

This patient refused both orthognathic and implant options.















CASE REPORT







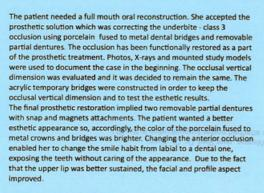

















CONCLUSIONS

The anterior crossbite occlusion was transformed using prosthetic methods in edge to edge occlusion in order to obtain space for the lingual bar, a better esthetic appearance and a more favorable transmission of the occlusal load to the roots. This procedure is an effective method for treating anterior dental crossbite.

Correspondence address Duno-Calla Andrei Fessilly of Dental Medicine Namovable Prosthetic Deptiment ID SSCOOD Buchanest

This poster was substitled by Ox Gene-Cello Andrel & Dr. Alexandro-Titus Forces

Osta/Event/Venue 22-25 April 2010 15° Congress of Ballian Summablegical Society Theoreticalsi, Greene