Influence of a Collagen Membrane and rhPDGF on Early Bone Formation after Vertical Augmentation with Bovine Bone in Rabbits



Kämmerer P.W.^{1,2*}, Palarie V.^{3*}, Schiegnitz E.¹, Alshihri M.⁴, Al-Nawas B.¹ * = the authors Kämmerer and Palarie contributed equally



<u>Introduction</u>: Combination of bone substitute materials with growth factors may enhance prognosis of vertical bone augmentations (VBA). The aim of the study was an evaluation of the effect of a collagen membrane (Bio-Gide, Geistlich, Wolhusen, Switzerland) and a signal protein (rhPDGF, Sigma, St. Louis, USA) on VBA together with an implant-fixed bovine bone block (DBB; Bio-Oss, Geistlich, Wolhusen, Switzerland) in a rabbit animal model.

Figure 1:
Fixation of the
DBB-block with
dental implants
(NobelActive,
3.5 x 11.5 mm,
Nobel Biocare,
Zürich,
Switzerland)

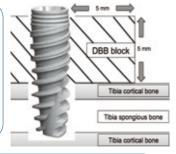

Results: ALP and AP were significant higher in the membrane-groups after 1h and 72h (all p<0.05). After 7d, values were similar in all groups and after 2 and 3 weeks, the values in the groups without membranes were significant elevated (all p<0.05; exemplary figure 2).

Histological analysis revealed no significant differences after 3 weeks. After 6 weeks, NBA and VBH were significantly elevated in the membrane groups (both p<0.01). rhPDGF (additional and alone) showed a non-significant early increase of bone metabolism and formation only.

15,000-5,000-10,0 <u>Materials and Methods</u>: In 16 rabbits, a DBB-block was implant fixed on the tibia in a split-leg design (figure 1). The groups were:

- 1) DBB only (control; n=8),
- 2) DBB+collagen membrane (test; n=8),
- 3) DBB+rhPDGF (test; n=8) and
- 4) DBB+collagen membrane+rhPDGF (test; n=8).

Prior operation as well as 1h, 24h, 72h, 7d, 2 weeks and 3 weeks after operation, **blood samples** were taken and evaluated for **alcalic** and **acid phosphatase** (ALP, AP). Histomorphometric evaluation for **new bone area** (NBA; %)) and **new vertical bone height** (VBH; mm) was conducted after 3 (n=16) and 6 weeks (n=16).





Figure 3: Representative histological specimen of the **DBB+membrane+rhPDGF** group after 6 weeks.

Figure 4: Representative histological specimen of the **DBB only** group after 6 weeks. Less new woven bone is seen.

Figure 2 (left):

Development of AP-concentrations over the different time points. Significant differences are shown. Same significant differences were seen for ALP.

<u>Discussion</u>: In vertical bone augmentation, the use of a collagen membrane led to an initially increased bone turnover manifesting in increased bone formation in a later phase of healing. Early rhPDGF-effects were seen for both bone metabolism and bone formation but turned out to be non-significant.

The study was sonsored by:



¹Department of Oral and Maxillofacial Surgery, University Medical Centre Mainz, Germany

²Harvard School of Medicine, Boston, MA, USA

³Department of Oral and Maxillofacial Surgery, University of Chisinau, Moldova

⁴Harvard School of Dental Medicine, Boston, MA, USA