

# Decompression of Odontogenic Cysts An alternative to surgery? - A case report

Joana Amaral, Daniela Alves Pereira, Manuela Carrilho, Sérgio Matos, Paulo Palma



CASE REPORT

Faculty of Medicine • University of Coimbra

Name: JPVV

Gender: Male

Age: 18 years old

**ASA Classification:** ASA 1

Patient Complaints: Diffuse

Pain on palpation



Endodontic Treatment of 11

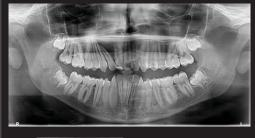

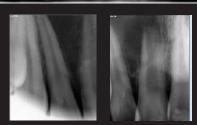

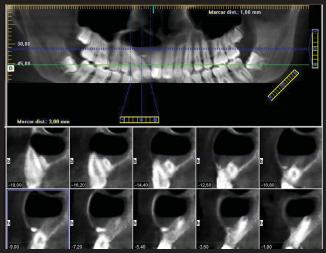

In the complementary diagnosis exams we can observe a radiolucent, oval, unilocular and homogeneous lesion with well defined radiopaque edges at the level of the apical region of teeth 11 and 12. It can also be obseved a deviation from the upper right lateral incisor root most likely due to growth cystic lesion, and the tooth 11 with open apex.

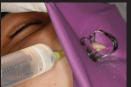



Acess cavity preparation, gentle and abundant

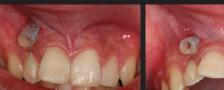

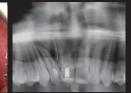

Intracanal Medicament

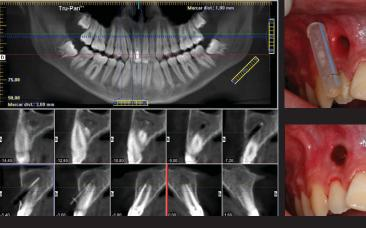

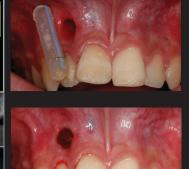

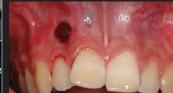

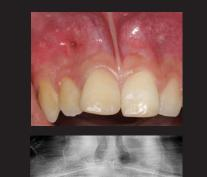



aggressive surgical technique. (11-14) It's a minimally invasive option which involves

It is a time consuming technique that requires a high compliance by the patient and may







Cystic decompression is a primary approach of large lesions, which allows its resolution or make excision easier and safer avoiding severe complications.

disadvantages inherent in each technique. It should be made aware of the risk of recurrence and the influence of his compliance on the favorable outcome of the treatment.

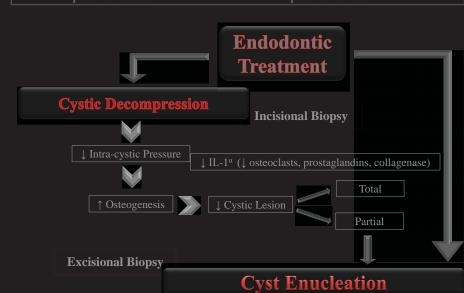

6-9, 16, 17,19,20,22-25,27-29

## Bibliography