Aesthetic diagnostic wax-up of anterior teeth with DVO increase



Alves T.¹, Manarte-Monteiro P.², Pereira da Silva L.¹, Carvalho A.², Gavinha S.² ²¹⁶³⁵ @ufp.edu.pt





- ¹ Postgraduation CCMD Faculty Health Sciences, University Fernando Pessoa
- ² Faculty Health Sciences, Fernando Pessoa University

Introduction

In addition to being a method of communication between the intervenients of an oral rehabilitation, the diagnostic wax-up (DW) is a helper when it proves necessary to change the vertical dimension of occlusion (VDO).

Objective/Methods

This clinical review intends to evaluate the parameters achieved by the execution of a DW in aesthetic rehabilitations in the anterior teeth with VDO increase. Bibliographic research was performed on PubMed/Medline with the key-words: "wax-up AND VDO", "diagnostic wax-up" and "anterior dental aesthetics". Systematic reviews, narrative reviews and clinical cases, published in the last 10 years, were included.

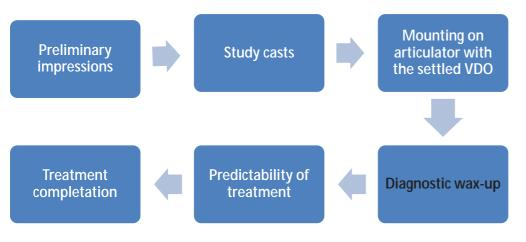

Fig. 1 – Sequence in the rehabilitation of a patient

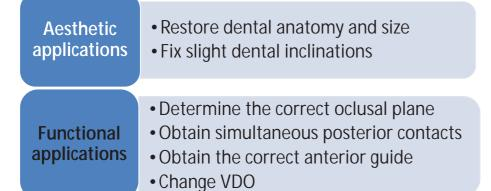

Fig. 2 – Aesthetic and functional applications of diagnostic wax-up

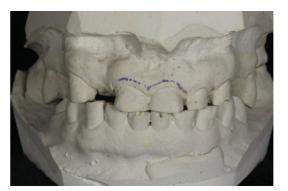

Fig. 3 – Study casts for planning a rehabilitation with VDO increase

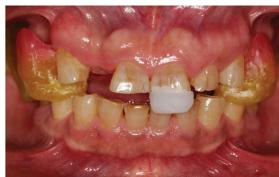

Fig. 4 – Registration of VDO increase in mouth to transfer to study casts

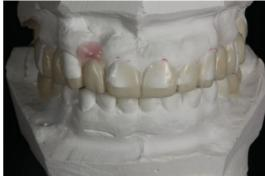

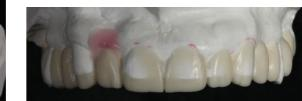

 $\label{eq:fig.5} \textit{-} \textit{Diagnostic wax-up in planning an aesthetic rehabilitation with VDO increase}$

Results

14 publications meet the inclusion criteria. There are several DW techniques, including the progressive one. In the presence of large dental destruction with loss of VDO, DW restores the worn portion of teeth, looking to determine the correct occlusion plane, balanced simultaneous posterior contacts and the anterior guide. From the DW is possible to acquire mock-ups, temporary or permanent restorations, as well as guides that present themselves as auxiliaries in rehabilitation.

Conclusion

Planning through study casts articulated in centric relation with DW execution makes it possible to determine details that aid rehabilitations that need VDO

Clinical implications

In rehabilitations that include accentuated aesthetic and functional changes, among them the VDO increase, DW is a process that ensures a better predictability of results

Key-words: wax-up and VDO; diagnostic wax-up; anterior dental aesthetics; predictability and wax-up; tooth wear and wax-up; diagnosis; planning

References

Abduo, J. (2011). An innovative prostheses design for rehabilitation of severely mutilated dentition: a case report. J Adv Prosthodont, 3, pp.37-42; Calixto, L.R.; Bandeca, M.C; Andrade, M.F. (2011). Enceramento diagnóstico: previsibilidade no tratamenton estético indireto. Rev Dental Press Estét, 8(3), pp.26-37; Çötert, H.S.; Gilcan, M. (2015). Transformation of severely worn dentition. Pract Proced Aesthet Dent, 20(10), pp.619-626; Dudney, T.E. (2008). Increasing vertical dimension: Considerations and steps in reconstruction of severely worn dentition. Pract Proced Aesthet Dent, 20(10), pp.619-626; Dudney, T.E. (2008). Using Diagnostic Wax-ups and Preparation Guides to Facilitate Accurate and Esthetic Diastema Closure and Functional Bite Alteration. Inside Esthetics, 4(7), pp.24; Gargari, M. et al. (2012). Prosthetic-restorative approach for the restoration of tooth wear. VDO increase, rehabilitation of anatomy and function and aesthetic restoration of anterior teeth. Case report. Oral & Implantology, 5(2-3), pp.70-74; Gargari, M.; Lorê, B.; Ceruso, F.M. (2014). Esthetic and function rehabilitation of severely worn dentition within the Dental Team: Using a Colored Trechnical Communication within the Dental Team: Using a Colored Trechnical Journal Team: Using a Colored Trechnical Journal Team: Using P., 194-195; Khare, A. (2011). Diagnostic wax-up as a visual counterpart to create anterior dental aesthetics in cleft lip and palate patient: A case report. International Journal Team: Using P.; Magne, P.; Wilanova; L.S.R. (2013). Aplicações clínicas do enceramento diagnóstico na reabilitação oral – uma revisão de literatura. Revista de Aeaudade de Odontologia de Lins, 23(1), pp.20-25; Seymour, D.W.; Patel, M.; Chan, M.F. (2012). Aesthetic Preview: A Novel Approach. Dent Update, 39(6), pp.355-362.

