Immediate Implants - buccal bone thickness and root anatomy With CBCT analysis

Ribeiro, P., Oliveira Leite, R; López-Jarana, P; Falcão, C; Falcão, A; Herrero-Climent M.

Introduction: The Immediate implants protocol has advantages such as morbidity reduction and treatment duration. It is necessary an improved knowledge of both the root anatomy and the bone typography through the CBCT method for the success of this type of technique.

Objectives: To quantify the buccal bone thickness and root anatomy in cases subject to immediate implants.

Materials and methods: 403 CBCT images (208 upper teeth, 195 lower) of 49 patients from the Faculty of Dentistry of Seville, during the course of 2014.

The thickness of the vestibular wall is measured in 3 points (A: crest, B: 4mm from point A, C: vertex). The second parameter is the angle formed by the axis of the basal bone with the axis of the tooth.

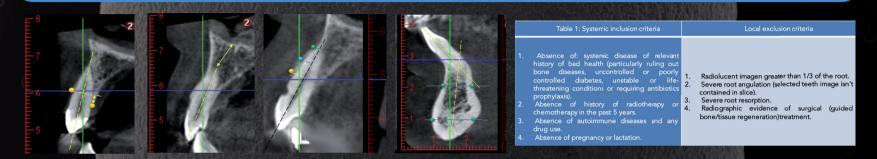

Results:

<u>Maxilla</u>: 89.4% of the incisors, 93.94% of the canines, 78% of the premolars and 70.5% of the molars have a thickness of the buccal bone inferior to 2 mm.

Mandible: 73.5% of incisors, 49% of canines, 64% of premolars and 53% of molars have <1 mm measured at point B.

Average Angle: Maxilla: incisors $11.67 \pm 6.37^{\circ}$, canines $16.88 \pm 7.93^{\circ}$, premolars $13.93 \pm 8.6^{\circ}$, and molars $9.89 \pm 4.8^{\circ}$. Jaw: incisors $10.63 \pm 8.76^{\circ}$, canines $10.98 \pm 7.36^{\circ}$, premolars $10.54 \pm 5.82^{\circ}$, molars $16.19 \pm 11.22^{\circ}$.

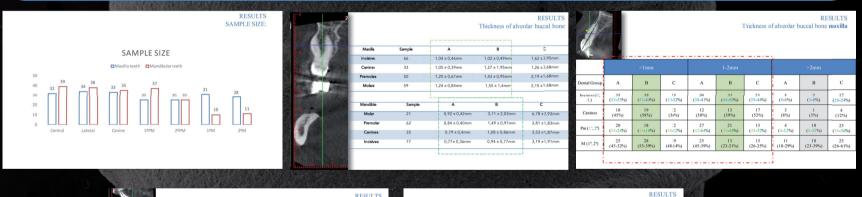

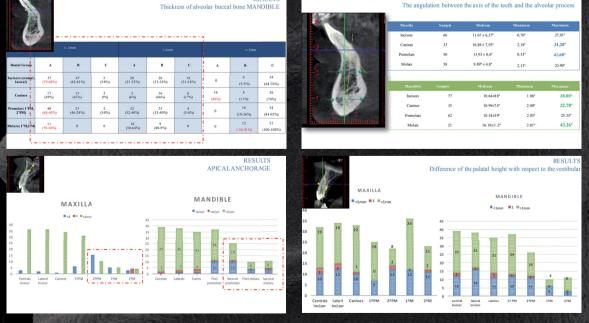

Conclusions: Due to the high prevalence (80%) of the buccal bone inferior to 2mm it is advisable to perform additional regeneration procedures for tissue preservation.

Literature:
PAgostinelli C, Agostinelli A, Berardini M, Trisi P. Anatomical and Radiologic Evaluation of the Dimensions of Upper Molar Alveoli. Implant Dent. 2018 Mar 19.

(C. Clarification of capital root pecilian in relation to the anterior maxillary assecus housing for immediate immediate immediate immediate.)

Kan JY1, Roe P, Rungcharassaeng K, Patel RD, Waki T, Lozada JL, Zimmerman G. Classification of sagittal root position in relation to the anterior maxillary osseous housing for immediate implant placement: a cone beam computed tomography study. Int J Oral Maxillofac Implants. 2011 Jul-Aug-26(4):873-6.

Sendyk, M., de Paiva, J. B., Abrao, J., & Rino Neto, J. (2017). Correlation between buccolingual tooth inclination and alveolar bone thickness in subjects with Class III dentofacial deformities. Am J Orthod Dentofacial Orthop, 152(1), 66-79.

Agostinelli G, Agostinelli G, Berardini M, frisi PA natomical and Radiologic Evaluation of the Dimensions of Upper Molar Alveoli. Implant Dent. 2018 Mar 19. Braut V, Bornstein MM, Belser U, Buser D.Thickness of the anterior maxillary facial bone wall-a retrospective radiographic study using cone beam computed tomography Int J Periodontics Restorative Dent. 2011 Apr;31(2):125-31.

Patacas, R., Muller, L., Ullrich, O., & Peltomaki, T. (2012). Accuracy of cone-beam computed tomography at different resolutions assessed on the bony covering of the mandibular anterior tech. Am J Orthod Dentofacial Orthop, 141(1), 41-50. Januario, A. L. Duarte, W. R., Barriviera, M., Mesti, J. C., Araujo, M. G., & Lindhe, J. (2011). Dimension of the facial bone wall in the anterior maxillar.