Giant Dermoid Cyst in the Oral Cavity Floor: Clinical Case Report

Marcelo Harduin Couto(*); Eduardo Henry Bergan; Estevão Azevedo Carvalho(**); Catarina Gomes Espinha(***)

(*) Bucomaxillofacial Surgeon of the Federal Hospital of Ipanemama -RJ / Brazil
Clinical Director of IFPG - NF-RJ / Brazil
Coordinator of the Specialization Course in Implant Dentistry IFPG-NF-Rj / Brazil Prof.
of the Course of Excellence in Implantology IFPG / SINUSMAX - Porto / Portugal.
Dentist (10391), Master in Dental Medicine, Fernando Pessoa University
(**) Buccomaxillofacial Surgeons of the Adão Pereira Nunes State Hospital -Rj / Brazil
(***) Dentist (10978), Master in Dental Medicine, Faculty of Dental Medicine of Porto

Dermoid Cyst

Dermoid cysts of the mouth appear as slow-growing masses, often located in the midline of the floor of the oral cavity, and are caused by retention of the germinal epithelium during the growth of the gill arches and the hyoid bone in a failure of the embryo closure. These lesions are considered to be rare in the head and neck region, with an incidence of 1.6 to 6.9%, representing less than 0.01% of all cysts in the oral cavity.

The authors present a clinical case of a giant dermoid cyst producing progressive dysphonia, dysphagia and dyspnea, and its surgical approach is urgently considered.

Pre-Surgical

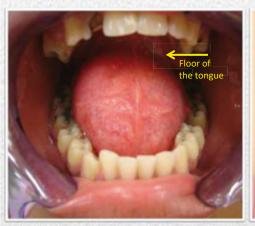

Front view - Posterior-superior displacement of the tongue

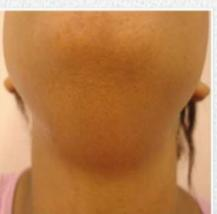

Submental mass

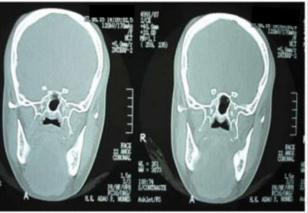

Coronal tomographic sections

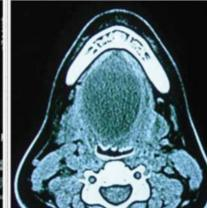

Axial tomographic section showing narrowing of the

Surgery

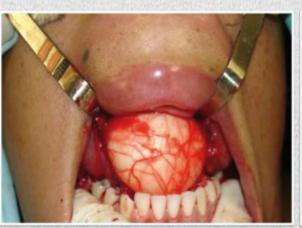

Sublingual access

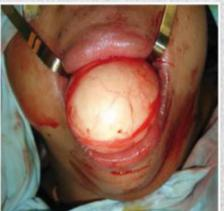

Enucleation of the lesion

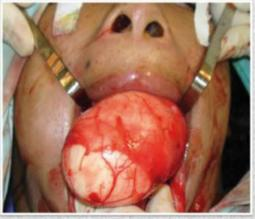

Enucleation of the lesion

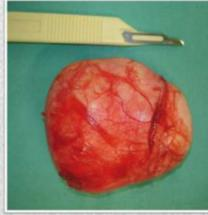

Final appearance of the enucleated lesion

Post-Surgical

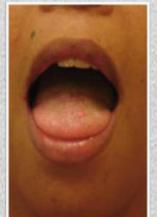

Final appearance with tongue at rest and elevation

Conclusion

This is a case of an unusual pathology since this is a cyst that appears infrequently in the oral cavity and in this case also the dimensions of the lesion are rare. This was a case of success since the enucleation of the lesion was performed by the floor of the oral cavity, which allowed an improvement in the quality of life of the patient and there was no aesthetic or functional impairment.

Bibliography

- 1 Jain H, Singh S, Singh A. Giant sublingual dermoid cyst in ftoor of the mouth. Journal of Maxillofacial & Oral Surgery. 2012;11(2):235-237.
- 2 -Neville, B. W., Damm, D. D., Allen C. M. et al. Patologia oral e maxillofacial. Rio de Janeiro: Guanabara Koogan, 2004.
- 3 -Regezi, J.A., Sciubba, J. J. Oral Pathology: Clinical Pathologic Correlations, 3rd ed. Philadelphia, Saunders Company, 1999.
- 4 -Shear, M. Cistos da região bucomaxilofacial, 3ª ed. São Paulo, Santos, 1999.