

ORTHODONTIC EXTRACTION OF IMPACTED MANDIBULAR THIRD MOLARS WITH A MINIMALLY-INVASIVE BRACKET (MIB) SYSTEM

Somyot Limpanaputtajak, Boonsiva Suzuki, Eduardo Yugo Suzuki, Department of Orthodontics, Faculty of Dentistry, Bangkokthonburi University, Thailand



INTRODUCTION: Surgical removal of impacted third molars is a very common surgical procedure before or during orthodontic treatment and often causes significant patient anxiety.¹ Moreover, risks and complications involved in this procedure cannot be completely avoided. Previous studies have introduced methods to avoid risks and complications.²⁻⁴ In this study, the use of a minimally invasive technique for orthodontic extraction aided by an innovative device named "minimally invasive brace" (MIB) might reduce risks, complications, and patient anxiety.

AIMS: To introduce an innovative dental anchorage device named "minimally-invasive brace" (MIB) that can efficiently upright mesially impacted mandibular third molars by transforming the procedure from surgical removal to simple extraction.

MATERIALS AND METHODS: Twenty-four partially-erupted mandibular third molars with mesioangular impaction and requiring removal were included in this prospective clinical study. The patients were randomly divided into two groups: MIB (n= 16) and control (n= 8) groups. In the MIB group, an MIB and MIB smart spring were applied to the second premolars and the first and second molars as the anchorage to upright the third molars to allow simple extraction. In the control group, no treatment was provided before the third molar removal. Patient comfort and duration of the 3rd molar removal between groups were evaluated using the independent T-test.

MEASUREMENTS	ASSESSMENTS	
1) The rate and amount of 3 rd molar movement *	Pre- and post-operative panoramic radiographs (Smart Ceph v1.1)	
The stability of the anchorage provided by the MIB*	Superimposition of pre- and post-operative intraoral scanner images ⁵	
3) Facial swelling**	Superimposition of pre- and post-operative 3-D facial scanner images ⁶	
4) Patient comfort during the 3 rd molar removal**	Visual analog scale (VAS) scores	
5) Duration of the 3 rd molar removal**	Extraction procedure except injection	

*Measured only in the MIB group, **Compared between the control and MIB groups

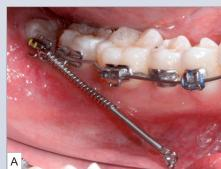

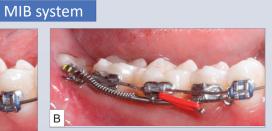

MIB and MIB smart spring A, Before MIB spring activation. B, After MIB spring activation.

Measurement of pre- and post-operative panoramic radiographs



A, Smart Ceph MIB software used for calculating the rate of 3rd molars movement. B, Diagram shows the measurement of angulation between 2^{nd} and 3^{rd} molar (α).

RESULTS: The MIB system uprighted mesially-impacted mandibular third molars before extraction with minimal movement of the anchorage. Duration of the tooth removal, patient discomfort, and facial swelling were significantly less in the MIB group than in the control group.

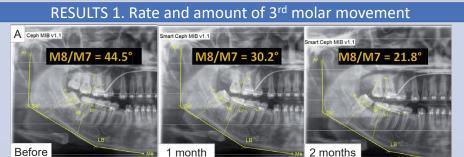

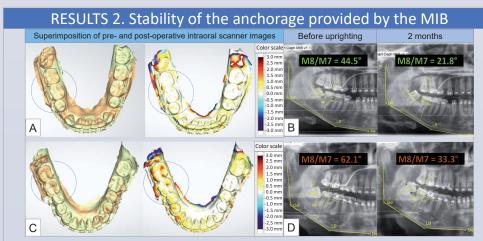

Results 2. The stability of the anchorage (the 2nd premolars and the 1st and 2nd molars) provided by the MIB was evaluated by superimposition of pre- and post-operative intraoral scanner images. The colour scale shows that minimal movement of the anchorage (less than 0.5 mm) occurred at a small angle of impaction (A,B). At a greater angle of impaction (C,D), there was more movement of the anchorage (0.5-2.0 mm).

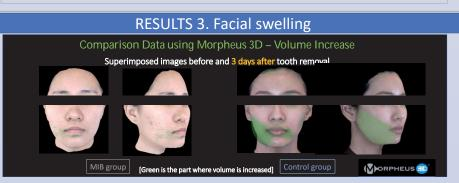

Results 3. Facial swelling was evaluated by superimposition of pre- and post-operative 3D facial scanner images. The results show facial swelling was significantly less in the MIB group than in the control group.



Result 1. A, Panoramic images show the MIB system efficiently uprighted the mesially-impacted mandibular third molar.

В	Ν	MIN	MAX	MEAN	S.D.
Age	16	20.0	27.0	22.3	2.1
Uprighting time (months)	16	1.0	5.0	2.1	0.9
Rate of 3 rd molar movement (degrees/month)	16	9.9	17.6	14.2	2.4
Amount of 3 rd molar movement (degrees)	16	15.5	57.8	29.2	9.8

B, Descriptive Statistics in the MIB group (N= 16, Female= 9, Male= 7).

RESULTS 4. Patient comfort and 5. Duration of the 3rd molar removal

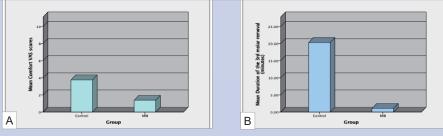

Results 4 and 5. Independent T-test A, Mean of patient comfort VAS scores in control and MIB groups. The mean difference is significant between groups (P<0.01). B, Mean of duration of the tooth removal in control and MIB groups. The mean difference is significant between groups (P<0.01).

CONCLUSIONS: The MIB system, using posterior teeth as an anchorage unit and an MIB smart spring, offers a minimally-invasive option for uprighting mandibular third molars before extraction with minimal movement of the anchorage. The system reduces the duration of tooth removal, patient discomfort, and facial swelling.

- Anar-Arasa L, Figueiredo R, Valmaseda-Castellon E, Gay-Escoda C. Patient anxiety and surgical difficulty in impacted lower third molar extractions: a prospective cohort study. Int J Oral Maxillofac Surg. 2014;43(9):1131-6. Nienkemper M, Ludwig B, Kanavakis G, Pauls A, Wilmes B, Drescher D. Uprighting Mesially Impacted Lower Third Molars with Skeletal Anchorage. J Clin Orthod. 2016;50(7):420-6. Kalantar Motamedi MR, Heidarpour M, Siadat S, Kalantar Motamedi A, Bahreman AA. Orthodontic Extraction of High-Risk Impacted Mandibular Third Molars in Close Proximity to the Mandibular Canal: A Systematic Review. J Oral Maxillofac Surg. 2015;73(9):1672-85. Ecuyer J, Debien J. [Surgical deductions]. Actual Odontostmatol (Paris). 1984;38(148):695-702.

- Yun D, Choi DS, Jang J, Cha BK. Clinical application of an intraoral scanner for serial evaluation of orthodontic tooth movement: A preliminary study. Korean J Orthod. 2018;48(4):262-267. Matsuda M, Kondo S, Seto M, Kita R, Mori H, Moriyama S, et al. Three-Dimensional Quantitative Evaluation of the Effect of Local Administration of Dexamethasone on Facial Swelling after Impacted Mandibular Third Molar Extraction. J Dent & Oral Disord. 2016; 2(7): 1036