

Pre-augmentation Soft Tissue Expansion (STE): A Report of Four Pilot Cases

Farah Asa'ad ¹, Gionata Bellucci ², Luca Ferrantino ², Davide Trisciuoglio ², Silvio Taschieri ³, Massimo Del Fabbro ³

1 Institute of Odontology, The Sahlgrenska Academy, University of Gothenburg, Göteborg, Sweden 2 Fondazione IRCCS Ca' Granda – Ospedale Maggiore Policlinico, University of Milan, Italy 3 IRCCS Galeazzi Orthopaedic Institute – University of Milan, Italy

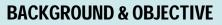

Soft tissue expanders have been introduced in implant therapy, as preaugmentation devices, to avoid the complications associated with bonegrafting procedures [1-4]. The currently used soft tissue expanders made of hydrogel, which is the same material used to fabricate contact lenses, are designed and manufactured since 1999 under the name of Osmed® (Ilmenau, Germany), which is the first commercially available self-inflatable osmotic expander and has been FDA-approved since 2001. To date, there is scarce clinical evidence describing soft tissue expansion (STE) prior to bone augmentation procedures: only two case series [1, 3] and one randomized controlled clinical trial [2] are available in literature. However, these studies have evaluated the outcomes of bone regeneration, but neither has provided volumetric analysis of soft tissues. Therefore, we present a report of four pilot cases on STE, with volumetric analysis by optic scanning to evaluate the changes in soft tissues postexpansion.

MATERIALS & METHODS

From the pool of patients attending the Dental Clinic of the Ospedale Maggiore Policlinico, University of Milan, Milan, Italy, four participants requiring alveolar bone augmentation and dental implant placement were included in this clinical investigation. Soft tissue expanders were implanted in subperiosteal pouch as previously described [3]. After reaching their final volume, expanders were removed followed by vertical and/or horizontal bone augmentation. Tension-free primary closure was achieved in all cases without utilizing deep periosteal and/or vertical releasing incisions. Dental implants were placed 6 months following bone augmentation. Cone beam computed tomography (CBCT) scans were taken for all patients, before placement of soft tissue expanders and 4-6 months following bone augmentation procedures. Soon after dental implant placement intraoral or panoramic radiographs were taken. Vertical and horizontal bone gains were calculated on CBCT scans, as previously described [1] and volumetric analysis of soft tissue gain was done by optic scanning, as previously described but with some modifications [5, 6]. Materials & methods are seen from figure (1) to figure (3).

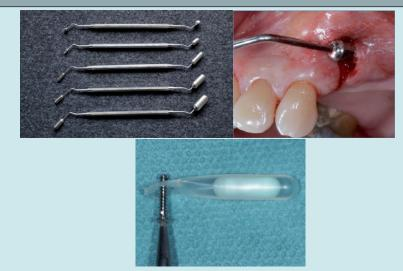

Figure 1. Surgical templates to choose the expander and prepare the surgical site. Flat end of the expander is fixed to the underlying bone with a screw.

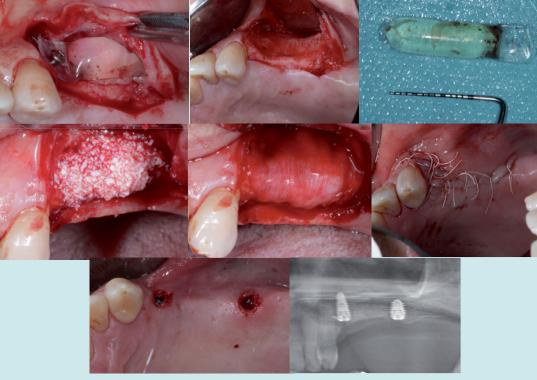

Figure 2. Simultaneous expander removal & bone augmentation. Dental implants were placed 6-months post-augmentation.

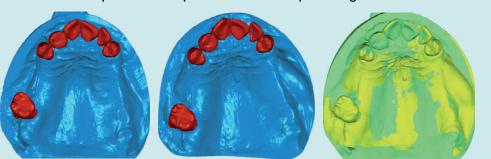

Figure 3. Volume analysis by optic scanning through superimposition of pre-& post-expansion models.

RESULTS (For three successful sites out of four cases)

CONCLUSIONS

The mean soft tissue volume increase was 483.8 ± 251.7 mm³. Horizontal bone gain averaged 3 mm in two successfully expanded sites while one case had a vertical bone gain of 8 mm. For the three successful expansion sites, soft tissue volume increase corresponded only to the 0.24 ml (240 mm³) cylinder expander (volume increase= 259.4 mm³), while this increase was almost half of the final expander volume for the 0.7 ml (700 mm³) and 1.3 ml (1300 mm³) cylinder expanders (volume increase= 436.1 mm³ and 755.9 mm³, resp.). These findings suggest that it is difficult to reach a complete volume increase with bigger final volume expanders, probably due to higher pressure distribution to the underlying bone surface. Despite promising outcomes in bone and soft tissue gain, the present technique needs improvement before being applied routinely in everyday dental practice.

REFERENCES

- Kaner D, Friedmann A. Soft tissue expansion with selffilling osmotic tissue expanders before vertical ridge augmentation: a proof of principle study. J Clin Periodontol. 2011;38:95-101
- 2. Abrahamsson P, Wälivaara DÅ, Isaksson S, et al. Periosteal expansion before loc al bone reconstruction using a new technique for measuring soft tissue profile stability: a clinical study. J Oral Maxillofac Surg. 2012;70:e521e530
- Mertens C, Thiele O, Engel M, et al. The use of self-inflating soft tissue expanders prior to bone augmentation of atrophied alveolar ridges. Clin Implant Dent Relat Res. 2015;17:44-51
- 4. Asa'ad F, Rasperini G, Pagni G,

Contact

Farah Asa'ad, BDS, MSc, PhD Postdoctoral Research Fellow Institute of Odontology The Sahlgrenska Academy at the University of Gothenburg Email: farahasaad83@gmail.com

						-
Expansion Zone	Initial Expander Volume	Final Expander Volume	Expansion Days	Soft Tissue Volume Increase	Expansion Success	5
Right Posterior Maxilla	0.045 ml (45 mm³)	0.24 ml (240 mm ³)	20 days	259.4 mm ³	Successful	
Left Posterior Maxilla	0.15 ml (150 mm³)	0.7 ml (700 mm³)	40 days	436.1 mm ³	Successful	6
Right Posterior Mandible	0.25 ml (250 mm³)	1.3 ml (1300 mm³)	60 days	755.9 mm ³	Successful	

et al. Pre-

augmentation soft tissue expan sion: an overview. Clin Oral Implants Res. 2016;27:505-522

 Schneider D, Grunder U, Ender A, et al. Volume gain and stability of peri

> implant tissue following bone an d soft tissue augmentation: 1year results from a prospective cohort study. Clin Oral Implants Res. 2011;22:28-37

6. Thalmair T, Fickl S, Schneider D, et al. Dimensional alterations of extraction sites after different alveolar ridge preservation techniques - a volumetric study. J Clin Periodontol. 2013;40:721-727