

radiography.

Biochemical

Morphological

comparison

population

Dr. OSCAR **AMOEDO Y** VALDES, Father of Forensic Odontology

**INTRODUCTION** 

## TOOTH CORONAL INDEX & PULP - TOOTH RATIO - A KEY FOR AGE ESTIMATION

Dr. Shilpa Shree Kuduva Ramesh, Prof.Dr.Jayachandran Sadaksharam, MDS, PhD, FDS RCPS (Glasgow), Dr. Vidya Jayaram, MDS

Department of Oral Medicine and Radiology, Tamil Nadu Government Dental College and Hospital, India (Affiliated to TN Dr. MGR Medical University)

**RESULTS AND DISCUSSION** 

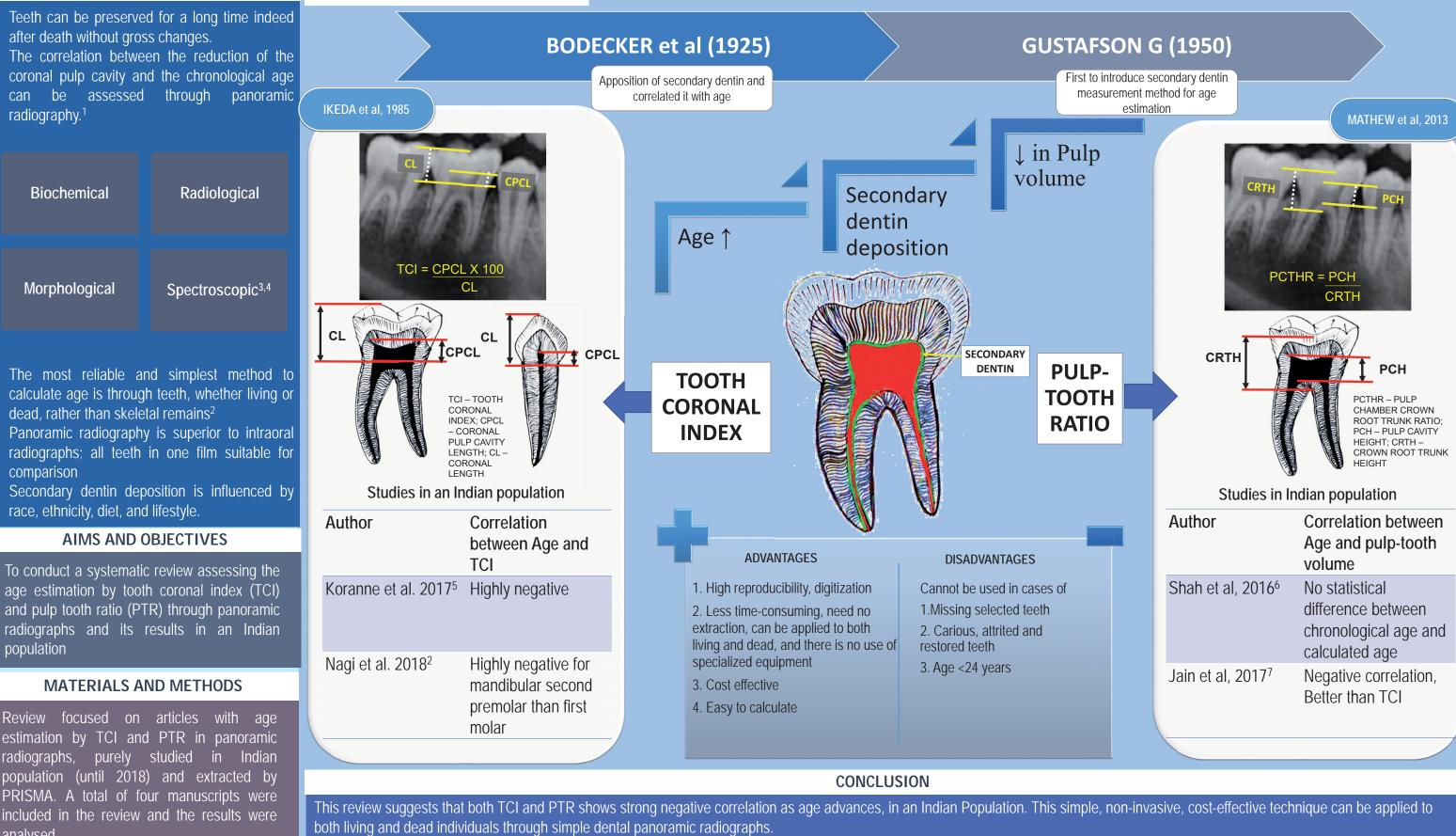

## REFERENCES

analysed

- 1. Drushini AG. The Coronal Pulp Cavity Index: A Forensic Tool for Age Determination in Human Adults. Cuad Med Forense 2008; 14(53-54):235-249
- 2. Nagi R, Jain S, Agrawal P, Prasad S, Tiwari S, Naidu GS. Tooth coronal index: Key for age estimation on digital panoramic radiographs. J Indian Acad Oral Med Radiol 2018;30:64-7.
- 3. Jayachandran S, Aruna P, Preethi M, Yuvaraj M. Ascertaining of age by Raman spectroscopic analysis of apical dentin A forensic study. J Forensic Dent Sci. 2019 Jan-Apr;11(1):11-15.
- 4. Archana M, Jayachandran S.- Application of Raman spectroscopy in forensic sciences A review, PosterJ 2020; 9(1):20. 5. Koranne VV, Mhapuskar AA, Marathe SP, Joshi SA, Saddiwal RS, Nisa SU. Age estimation in Indian adults by the coronal pulp cavity index. J Forensic Dent Sci. 2017;9(3):177.
- 6. Shah PH, Venkatesh R. Pulp/tooth ratio of mandibular first and second molars on panoramic radiographs: An aid for forensic age estimation. J Forensic Dent Sci 2016;8:112
- 7. Jain S, Nagi R, Daga M, et al. Tooth coronal index and pulp/tooth ratio in dental age estimation on digital panoramic radiographs-A comparative study. Forensic Sci Int. 2017;277:115-121.