



APPLICATION OF MTA APICAL PLUG IN A TRAUMATIC TOOTH IN SURGERY ROOM

Real I.^{1,2*}, Arezes M.^{1,2}, Melo-Ferraz A.^{1,3,4}, Lobo M.^{1,3,5}, Miller P.^{1,3,6}

Dentist;
 Student of Pos-Graduation in Endodontic in IUCS-CESPU;
 Teacher of Pos-Graduation in Endodontic in IUCS-CESPU;
 Guest Assistant in Conservatory of Dentistry Department in IUCS-CESPU;
 Glinical Monitor in Conservatory of Dentistry Department in IUCS-CESPU;
 Assistent Teacher in Conservatory of Dentistry Department in IUCS-CESPU;
 Presenting Autor

INTRODUCTION

Endodontic treatment, in cases of traumatic teeth with immature apex, requires special care, due to anatomical particularities: Wide root canal, little thickness of dentine walls, absence of apical constriction and apical divergence.¹

Currently, there are several apexification techniques using calcium hydroxide, Mineral trioxide aggregate (MTA) or other materials based on calcium silicate, as well as regenerative endodontic treatments (RET). ^{2,3,4}

CASE APRESENTATION

Patient: Female, 8 years old, buccal fistula associated with tooth 11 and also discolored tooth.
Anamnesis: Parents reported a history of trauma a year and a half ago and dental phobia. Conventional behavioral control techniques and conscious sedation have already been done without success.
Diagnosis: pulp necrosis, chronic apical abscess and incomplete root formation.
Treatment Plan: apexification with an MTA apical plug (MAP), in a surgery room.

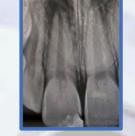

Picture. 1. Inicial X-ray showing radiollucence around immature apex of UR1

CLINICAL PROCEDURE

Already with patient in surgery, rubber dam isolation was done, removal of the infiltrated restoration and pre-endodontic restoration were placed as well as cavity acess. Debridement of the necrotic tissue was performed with #80 K file at working length, proceeding to permeabilization, conformation and cleaning of the root canal with irrigation NAOCL 5.25% + EDTA 17% + Alcohol 96%, with sonic activation of NAOCL. Drying with sterile paper tips and placement of MTA (White Pro-Root MTA; Dentsply Maillefer, Ballaigues, Switzerland), at 1mm from working length, condensation with

The Backfill technique was performed with B&L SuperEndo β [®] using AHPlus [®] cement. (picture 3) Ionoseal (Voco[®]) was used for intra-coronary sealing and Flow Composite composite provisionalization. ^(Picture 4)

plugger at 5mm from CT. (Picture 2)

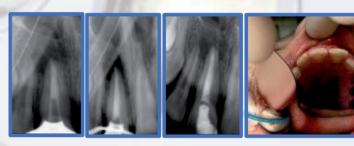

Picture 2 MTA apical plug

Picture 3 Backfill Picture 4 Final Xray Picture 5 Final photo

METHODS

The bibliographic survey was carried out by searching the PUBMED (National Institute of Health - NIH) and WEB OF SCIENCE databases. It were used as keywords in English / Portuguese, consulted in the MeSH vocabulary (Medical Subject Headings): apexification/apexificação; trauma/trauma; dental pulp necrosis/necrose da polpa dentária; mineral trioxide aggregate/agregado trióxido mineral; calcium hydroxide/hidróxido de cálcio.

DISCUSSION

The apexification technique using calcium hydroxide for a long period of time (6 months to 2 years) has been historically used, but several studies have shown that long term used on immature teeth weakens the root structure and causes tooth staining. ²

In the other hand, MTA has a high potential in endodontic treatments due to its ability to induce the formation of mineralized tissue. ^{5.6} Its sealing capacity, resistance to microleakage and the fact that it can be used in a humid environment or with the presence of blood, makes it suitable for use as an apical barrier in teeth with immature apex. ⁷

Due to this fact, reducing the apexification time for a single session allows definitive restoration to be carried out briefly in order to achieve the coronary resistance, reducing the risk of fracture - many authors have suggested the apexification in a single session. ⁸ In this case, apexification with MTA apical plug (MAP) was performed in the surgery room, due to the patient's phobia - previously, conventional behavioral control techniques and conscious sedation were performed, which were not effective for the treatments. In the 4-month follow-up, the patient is asymptomatic, with no clinical evidence of a fistula and the periapical radiograph shows signs of lesion regression. ^(Picture 6)

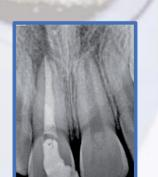



Picture 6 Follow-up after 4 months

CONCLUSION

There are several protocols to perform endodontic treatment on teeth with immature roots. The placement of an MTA apical barrier facilitates the achievement of an apical seal. In patients with behavioral changes, apexification with an MTA plug offers high predictability in relation to apical sealing, allows for a reduction in the

number of sessions as well as less dependence on the patient's collaboration.

REFERENCES

- 1 Morabito A, Defabians P. Apexification in the endodontic treatment of pulpless immature teeth: indications and requiriments. J Clin Pediatr, 1996; 20(3): 197-2.
- 2 B. Rosenberg, P. E. Murray, and K. Namerow, The effect of calcium hydroxide root filling on dentin fracture strength, Dental Traumatology, 2007; 23: 26-29.
- 3 Felippe WT, Felippe MC, Rocha MJ. The effect of mineral trioxide aggregate on the apexification and periapical healing of teeth with incomplete root foramation. Int Endod J. 2006;39:2–9
- 4 Murray, P. E., et al. Regenerative endodontics: a review of current status and a call for action. J Endod, 2007, 33(4): 377-390.
- 5 Main C, Mirzayan N, Shabahang S, Torabinejad M. Repair of root perforations using mineral trioxide aggregate: a long-term study. J Endod, 2004; 30: 80–3.
- 6 Yaltirik M, Ozbas H, Bilgic B, Issever H. Reactions of connective tissue to mineral trioxide aggregate and amalgam. J Endod, 2004; 30: 95–9.
- 7 Fisher E, Arens DE, Miiller CH. Bacterial leakage of mineral trioxide aggregate as compared with zinc-free amalgam, intermediate restorative material, and super EBA as a root-end filling material. J Endod, 1998; 24 (3): 176-179.
- 8 Hachmeister DR, Schindler WG, Walker WA, Thomas DD. The sealing ability and retention characteristics of mineral trioxide aggregate in a model of apexification. J Endod, 2002; 28: 386–90.