



Int Poster J Dent Oral Med 2004, Vol 6 No 03, Poster 235

# Oily calcium hydroxyde suspension and alpha-TCP in treating intrabony defects

Language: English

**Authors:** 

Assist. Prof. Dr. Stefan-Ioan Stratul,
Department of Odontology-Periodontology,
Faculty of Dental Medicine,
Victor Babes University of Medicine and Pharmacy Timisoara/Temeschburg, Romania
PD Dr. Dr. Anton Sculean,
Section of Periodontology,
Department of Conservative Dentistry and Periodontology,
Johannes-Gutenberg-University, Mainz, Germany

Date/Event/Venue:

June, 19-21th, 2003 EUROPERIO 4 ICC Berlin/Germany

Poster Award
DGP Travel Grant

#### Introduction

Results of basic research as clinical studies have suggested the influence of an oily Calcium Hydroxide suspension on bone regeneration in closed defects. Its osteostimulative effect seems to rely on many factors, as the deposit action of the Calcium Hydroxide, which sustains the bone metabolism in a constant, mild alkalic environment, the stimulation of the angiogenetic bone growth with concentration of the growth factors next to the defect wall, and the reduction of the inflammation in the operated site, which enhances the wound healing. Histological and radiological analysis, both in animals and humans seem to indicate a predictable regeneration of closed bone defects. Such results have recently led to attempts to use the oily Calcium Hydroxide suspension alone or under various combinations, in treating periodontal defects.

#### **Objectives**

Aim of this study was to compare the effect of a combination of an oily Calcium Hydroxide suspension with  $\alpha$ -TriCalciumPhosphate and the  $\alpha$ -TriCalciumPhosphate alone in the treatment of one- and two-wall intrabony defects.

#### **Material und Methods**

Twelve patients (7 male and 5 female), between 28-46 years old, with moderate to severe periodontitis, light- or non-smokers, and displaying a total of 26 deep intrabony defects, were treated either with a combination of a-TCP (BioBase® a-pore Biovision GmbH., Ilmenau, Germany) and an oily Calcium Hydroxide suspension (Osteoinductal®, Osteoinductal GmbH, Muenchen, Germany) or with the a-TCP alone. All patients underwent initial therapy one month prior to surgery. All patients were instructed and motivated to maintain a good oral hygiene level, verified by a reduction of the PI (Silness and Löe) < 1. Before surgery and six months after, the following clinical parameters were registrated: the periodontal pocket depth (PD), the gingival recession (GR) and the clinical attachment level (CAL). All measurements were performed with a rigid periodontal probe (PCP 12, Hu-Friedy), at six sites per tooth (buccal: mesiobuccal, central, distobuccal; oral: mesiooral, central, distooral). Radiographic examination was performed using the conventional RIO technique. For each patient, the highest measured value was taken into account and the mean PD, GR and CAL were calculated. The Mann-Whitney U non-parametric test was used to compare the differences between baseline values and the values measured six months after. Surgery was performed under local anesthesia. A full thickness flap was raised after intrasulcular incision, without using release incisions. After removal of the granulation tissue, the exposed roots underwent thorough S/RP, using ultrasonic devices and curettes. No resective surgery was performed, nor any root conditioning. Equal amounts of Osteoinductal® and Biobase® a-pore were mixed in a dappen-dish to a putty consistency mixture, which was placed into the defects of the first group, in direct contact with the rough, vital bone surface. The amount of mixture did not exceed the margins of the defect. The defects of the second group were filled with a-TCP alone. Post surgical care included antibiotherapy for one week (3x500 mg Amoxycilin daily) and 0.2% Chlorhexidin (Plak-Out®, Santa Balanos, Greece) mouth rinses, twice a day, for the following two weeks, as gentle debridement of the operated area every second week, during two months.

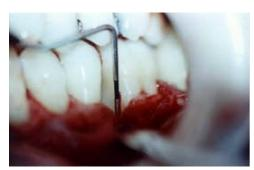

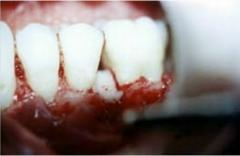

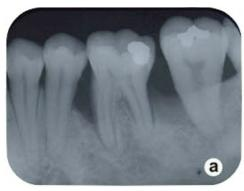

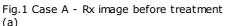

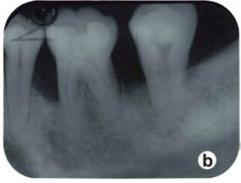

Fig.1 Case A - Rx image six months after (b)

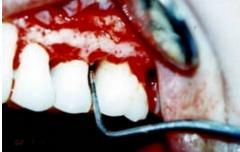

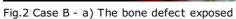

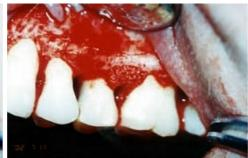

Fig.2 Case B - b) The a-TCP in situ

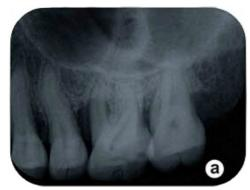

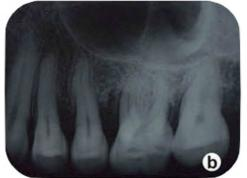

Fig. 2 Case B - Rx image before treatment (a) Fig. 2 Case B - Rx image six months after (b)

#### Results

The healing phase progressed uneventful. No signs of inflammation, infection, allergy or severe pain were present. Pre- and postoperative mean values of the PD, GR and CAL in the two treated groups are displayed in the table No.1 and table No.2.

		PPD	(mm)	PPD	GR	(mm)	GR	CAL	(mm)	CAL gain (mm)
Tooth type	Defect Type< (walls)		After 6 months	Diff.	Preopertaive	After 6 months	Diff.	Preoperative	After 6 months	
35	2	7	5	2	2	2	0	9	5	4
13	2	10	2	8	0	1	1	10	3	7
14	2	10	3	7	0	1	1	10	4	5
15	3	8	1	7	0	3	3	8	4	4
16	2	7	2	5	0	2	2	7	4	3
33	3	9	2	7	0	0	0	9	2	7
34	2	10	5	5	0	3	3	10	8	2
35	2	7	1	6	0	4	4	7	5	2
15	1	8	6	2	0	0	0	8	6	2
12	2	7	1	6	0	0	0	7	1	6
13	1	6	3	3	0	0	0	6	3	3
46	2	7	3	4	0	0	0	7	3	4

47	2	6	5	1	0	0	0	6	5	1
11	1	9	4	5	0	2	2	9	6	3
		7.93	3.07	4.8	6 0.14	1.29	1.14	8.07	4.21	3.79
		1.44	1.69	2.1	8 0.53	1.38	1.41	. 1.44	1.81	1.89

Table 1. Six months clinical results of treatment of intrabony defects with Osteoinductal® and Biobase® a-pore

		PPD	(mm)	PPD	GR	(mm)	GR	CAL	(mm)	CAL gain (mm)
Tooth type	Defect Type (walls)	Preoperative	After 6 months	Diff.	Preoperative	After 6 months	Diff.	Preoperative	After 6 months	Diff.
34	2	6	5	1	0	-1	- 1	6	4	2
36	2	6	3	3	0	2	2	6	5	1
36	2	6	3	3	0	2	2	6	5	1
33	1	5	4	1	0	1	1	5	5	0
37	2	5	4	1	2	2	0	7	8	1
35	1	6	4	2	0	0	0	6	4	2
33	2	12	6	6	0	6	6	12	12	0
24	3	7	10	-3	0	1	1	7	11	-4
23	1	7	2	5	0	1	1	7	3	4
24	2	8	2	6	0	1	1	8	3	5
35	2	5	3	2	0	1	1	5	4	1
38	1	7	5	2	0	0	0	7	5	2
		6.67	4.25	2.42	0.17	1.33	1.17	6.83	5.58	1.25
		1.92	2.18	2.50	0.58	1.72	1.75	1.85	2.91	2.22

Table 2. Six months clinical results of treatment of intrabony defects with Biobase® a-pore alone

The clinical measurements six months after treatment revealed in the group of defects treated with the combination of Osteoinductal® and  $\alpha$ -pore (Table 1) a reduction of the probing pocket depth (PPD) from 7.93  $\pm$  1.44 mm to 3.7  $\pm$  1.69 mm, and a change of the mean clinical attachment level (CAL) from 8.07  $\pm$  1.44 mm to 4.21  $\pm$  1.81 mm, while the mean gingival recession (GR) increased from 0.14  $\pm$  0.53 mm to 1.29  $\pm$  1.38 mm. Both the PPD and CAL changes were statistically significant compared to baseline (p < 0.001). The combination group resulted in significantly higher CAL gains (p=0.003) than the group treated with  $\alpha$ -TCP alone (Table 3). Examination of Rx reveals a visible defect fill in all treated cases.

Parameter	Osteoinductal( a-pore	® + Biobase®	Bioba a-po		Difference	р
	Mean	SD	Mean	SD	Mean	
PPD	4.86	2.18	2.42	2.50	2.44	.020
CAL	3.79	1.89	1.25	2.22	2.53	.003
GR	1.14	1.41	1.17	1.75	-0.03	.98
Table 3.						

#### **Discussion and Conclusions**

The results demonstrate that both treatments may result in significant PD reduction and CAL gain over a period of six months. The combination of Osteoinductal® and a-TCP may, however, additionally improve the healing process.

#### **Abbreviations**

- a-TCP: Alpha-Tricalcium Phosphate
- PD: periodontal pocket depth
- PPD: probing pocket depth
- GR: gingival recession
- CAL: clinical attachment level

This poster was submitted by Assist. Prof. Dr. Stefan-Ioan Stratul.

#### **Correspondence address:**

Assist. Prof. Dr. Stefan-Ioan Stratul Str.Em.Gojdu 5 300176 Timisoara Romania

## **OILY CALCIUM HYDROXYDE SUSPENSION AND ALPHA-TCP IN TREATING INTRABONY DEFECTS**



Stefan-loan Stratul

Dept. of Odontology-Periodontology, Faculty of Dental Medicine, Victor Babes Medical and Pharmaceutical University of Timisoara/Temeschburg, Romania





Anton Sculean

Section of Periodontology, Department of Conservative Dentistry and Periodontology, Johannes Gutenberg-University, Mainz, Germany



### ABSTRACT

An or, Calcium Hydrocork automation has been efform to emission healing of sterious types of haire defect. The alone of this shouly west to evaluate the effect of a construction of an oly Cascium Hydrocork automation. Calceleronium C. Oscientistical Enrich Memorines (serving) were in TCP (BioSase in Ingola, Berealine) Carteria. Brannaio, Demissoy) vs. in TCP alone in the treatment of one- and how-sell enterliamy porcins. It is placetistic with microsine to severe control periodizations and displaying an Enrich of 25 instances procedure, and included in the story. The introducy defects were randomly inseated with either in TCP alone or with the microsine after surgery. protony defects were randomly inseated with either in TCP alone or with the microsine after surgery. protony depth. IPD, proyonal reception (GTP) and delinical activation and oil collection. Philosophical care included automation of adolescies, delinary plants (16 of and delinical activation and oil collection. Philosophical care included automation of adolescies, delinary plants (16 of a delinical activation and oil collection. Contribution) are mean CAC, changed from 8 DE 1.65 microsite 42 in 81 microsite 30 in 31 microsites in propulation of a significantly higher CAL, genes (in-COU) them the group precise with in-TCP alone mounter. The combination of Calceleroptical" and in-TCP may, however, addisposity improve the nealing process.

um of this study was to compare the effect of a combination of an oily Calcium Hydroxide suspension with - TriCalpumPhosphate and the in-ThiCalciumPhosphare above in the Internent of one- and two-wait

## MATERIALS AND METHODS



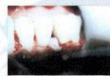

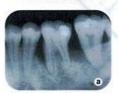

RX images before treatment (a

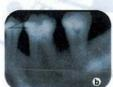

and six months after (tr)

Fig 1. Case A

## Authors Ass. Prof. Dr. Stefan-Ioan Stratul 2007 And

#### Priv.-Doz.Dr. Anton Sculean DAG AND

### REGULTS

Ţ	I		PPD	(mm)	SPD	GR	(mm)	GR	CAL	(mm)	CAL gain (mm)
Ì	Tooth Type	Defect Type (wats)	Prec- parative	After 6 months	Dist	Preoperative	After 6 months	Diff	Preope	After 6 months	ě.
_	35	2	T	5	2	2	2	0	9	5	4
	1.8	2	10	2	8	-0	T.	1	10	3	7
	54	2	10	3	7	0	1	1	10	4	5
	15	3	8 7	1	7	0	3	3	8	4	4
	16	2		2	5	0	2	2	7	4	3
	16 33 34	3 2 2 2	10	2	7	ů.	0	2 0	0	4 2 8	7
	34	2	10	5	5	0	3	3	10	8	2
	35	2	7 8 7 6	1	6	0	4	4	7	5	3
	15	1	8	6	3	0	0	0	8	6	2
	12	2	7	1	6	0	0	0	7	1	6
	13	1	6	3	3	0	0	0	6	3	3
	13 46	2		3	4	0	0	0	7	3	4
	47	2	.6	5	1	0	0	0	6	5	.5
	11	1	9	4	5	0	2	2	9	6	3
_			7.93	3.07	4.86	0.14	1.29	1.14	8.07	4.21	3.79
			1.44	1.69	2.18	0.53	1.38	1:41	1.44	1.81	1.89
2	Six mon	the chic	on' ressults	of treator	ent of	niabony	defects o	ett Bis	obsse <sup>®</sup> ii-	pore alo	ne .
	- 510		PPD	(mars)	PPD	GR	(mm)	GR	CAL	(mm)	CAL gain (mm)
_	Tooth	Defect	Preo-	After 6	Off.	Disserve.	After 6	TUR	Danne	After 6	Fort

	-96.0		PPD	(mars)	PPD	GR	(mm)	GR	CAL	(mm)	GAL gain (mm)
	Tooth Type	Defect Type (walls)	Preo- perative	After 6 months	Diff	Preope- rative	After 6 months	Diff.	Preope rative	After 6 months	Det
П	34	2010	4	.0.	. 1	0	48.	41	6:	4.0	2
	36	2	8	2	4	4	L	3	6	5	1
	36	2	4	31	2		2	2	6	5	1
	33	*	5	4.	1	.0	43	5	5	8	8
	37	2		4		. 3	2	2	9	6	315
	35	1	*	16	2	0	43 2	0	6	4	2
	33	2	12	6	6 3	0	4.5	4	12	12	D.
	24	3	18.	18	-8	0	9.0	18	A	15	-4
	33 24 22 34	18:	7.	2	5	-0	100	1.00	40	1	45
	24	2		2	6	0	9.1	91	8/5 0	3 7	57.
	38	2	4.	3	2	.0	4	1	5	4	4.11
	36	15	T	9	2	2	4.1	2	.7	\$	3
			6.57 1.92	4.25	2.42	0.17	1.33	1.17	0.83	5.58	1,25

he group or cerebb manage.
Se proteing pocket depth (PPO)
sociation in revel (CAE) from 8:07 sect from 0.14 ± 0.53 nm to 1.29 sect from 0.15 to 50 mm to 1.29 -

Personatur	Cetaurduc	of + finbase	Bulton	report :	Differenta	7
	Mann	80	More	80	Mean	
PPO	4.85	2.10	2.42	2.50	2.44	020
CAL	2.78	1.85	1.25	2.22	2.53	.003
CA	1.14	3.41	1 17	179	-0.55	24



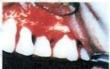

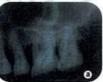

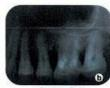

#### DISCUSSION EXCONCLUSIONS

Fig 2. Case B