

Devorah Schwartz-Arad · Ridge Preservation & Immediate Implantation

Devorah Schwartz-Arad



Ridge Preservation Immediate Implantation



London · Berlin · Chicago · Tokyo · Barcelona · Beijing · Istanbul · Milan Moscow · New Delhi · Paris · Prague · São Paulo · Seoul · Singapore and Warsaw



British Library Cataloguing in Publication Data

Schwartz-Arad, Devorah Ridge Preservation and Immediate Implantation ISBN: 978-1-85097-216-7

Copyright © 2012 Quintessence Publishing Co, Ltd

Quintessence Publishing Co, Ltd Grafton Road, New Malden, Surrey KT3 3AB, United Kingdom

All rights reserved. This book or any part thereof may not be reproduced, stored in a retrieval system, or transmitted in any form or by any means, electronic, mechanical, photocopying, or otherwise, without prior written permission of the publisher.

Printed in Germany

Acknowledgements

In loving memory of my parents, Sarah and Leon Schwartz, and my beloved brother Rafi.

This book is one of my most significant achievements. It is based on a lifetime of work and experience, which I hope will become a useful and innovative textbook, and a source of know-ledge for practitioners, students and colleagues.

This achievement, however, would not have been possible without the endless support of my family, colleagues and friends.

First and foremost, I would like to thank my husband Udi Arad, for his everlasting love and patience. You have been and will forever remain my source of energy and my strength. You are my fountain of peace and calm, as well as an eternal source of fire that ignites me to strive forward. You are my anchor and my wings embodied in one.

I wish to thank my children, Jonathan, Avigail, Naama and Dikla, who have been my joy and inspiration, to whom I hope I bequeathed the drive for knowledge, but will forever remain my greatest teachers.

I am thankful to everyone who has contributed time, energy, knowledge and expertise to make this book the best it can be.

I am grateful to my co-authors who kindly contributed their time and wisdom, and agreed to participate in this venture that has finally come to fruition.

I would like to express my appreciation to all my colleagues and friends with whom I have worked in close cooperation for many years, for their confidence and trust, and for all the patients who are part of this book (just a small part of so many challenging cases).

I express my gratitude to the staff of my surgical center for their diligence and dedication, and especially Anca Peletz for being there for the past 20 years, meticulously creating and keeping this overwhelming database which served as a foundation for this book. I would like to thank Gabi Mizner my dental hygienist, for her attention and thoroughness with every patient, keeping them satisfied with the results for many years; Dassi Mendelssohn for her devoted dental assistance for more than ten years, and to my personal secretary Alexandra Mayer for being as efficient, intelligent and perceptive as one can be, making my life easier and bringing order to my hectic existence.

I also wish to thank Rita Lazar who has assisted me throughout my career, for her impeccable professionalism and knowledge that made this book so eloquent.

I thank Consult-PRO $^{\ensuremath{\mathbb{R}}}$ and Dental Master $^{\ensuremath{\mathbb{R}}}$ for their educative and elaborate simulations and imaging.

Finally, I am grateful to the editing staff for bearing with me and making this book a unique and special experience.

I am truly blessed, thank you all.

Acknowledgements

Foreword

It is always special when a person's life's work can be summarized and put down for others to learn from. That is what we are now so privileged to witness with the writing and publishing of this fine textbook by Dr. Devorah Schwartz-Arad – affectionately known to all of her friends as "Dubi". This textbook covers all aspects of immediate placement, immediate loading and temporization, including informative chapters on treatment planning, case selection, esthetics, occlusion, and the psychological aspects for the patient to name a few.

Dubi has written many of the chapters herself, but has also recruited some of the finest teachers, researchers, and educators in the world to be part of this major work. Perhaps the best part of this textbook is the fact that almost everything presented is evidence-based whenever possible. Articles are referenced throughout the chapters by all of the authors. This is a refreshing change from other textbooks in which we only get the opinion of the authors without documentation to back up the ideas.

On a personal note, I have known Dubi for many years. She is a great educator and serious teacher, who makes herself available to share her knowledge with students and fellow teachers around the world. She is at the "cutting edge" of knowledge and skill, and is not afraid to think outside the box when indicated. She has excellent documentation of her work and this is visible in this fine textbook.

Her training as an oral surgeon has certainly given her great skills to manage simple as well as advanced cases. But this book reflects far more than the surgical and teaching skills of one person. It organizes the totality of what a practitioner should understand and master, to achieve an elegant level of the clinical practice of implant dentistry.

This textbook is valuable for all members of the treatment team. It will give the reader organization and direction, medical and dental evaluation principles, bioengineering concepts, surgical principles, alternative treatment planning, and pharmacological considerations, from single teeth to full arch rehabilitations.

It is a book to be read and reread, by the serious student and practitioner of implant dentistry. It projects the tremendous dedication, thoroughness, and commitment of one person: Dubi Schwartz-Arad.

With great admiration,

Dennis P. Tarnow D.D.S. Professor and Director of Implant Education Columbia University College of Dental Medicine New York, New York Foreword

Authors and Contributors



Devorah Schwartz-Arad, DMD, PhD received her DMD and PhD degrees from the Faculty of Medicine, Hebrew University, Jerusalem, Israel. She is a specialist in oral and maxillofacial surgery and was the Senior Lecturer in the Department of Oral and Maxillofacial Surgery at the Maurice and Gabriela Goldschleger School of Dental Medicine, Tel Aviv University, until 2008. Dr. Schwartz-Arad's research focuses on immediate dental implantation, bone augmentation procedures for dental implants, the influence of smoking on the success of dental implants, and the impact of anxiety on the recovery process of patients. Dr. Schwartz-Arad is a member of the Specialty Examination Board for Oral and Maxillofacial Surgery, nominated by the Israel Dental Association Scientific Council, Israel. She is the author and coauthor of invited reviews and has published numerous scientific articles and abstracts. She has presented more than 100 papers at scientific meetings and international academic conferences in Israel, Europe, and the United States. She has also been awarded several academic and professional awards, including by the Israeli Academy of Sciences and the Israel Cancer Association. Dr. Schwartz-Arad is the owner and Senior Surgeon of the Schwartz-Arad Day-Care Surgical Center, Ramat-Hasharon, Israel, which specializes in maxillofacial surgery, advanced implantology, periodontology, and endodontology. **dubi@dsa.co.il**



Raquel Rezende Martins de Barros, DDS, MScD is a postdoctoral student in periodontology and implantology. She received her MScD and DDS in periodontology from the School of Dentistry of Ribeirão Preto of the University of São Paulo, Brazil, and part of her doctorate was held at the University "G. D'Annunzio" Chieti-Pescara in Italy. Dr. Barros also serves on the editorial board of *Journal of Osseointegration* and is both a lecturer and author in the fields of periodontology and implantology. **rachbarros@ hotmail.com**



William Becker, DDS, MSD, Odont Dr (hc) is presently Clinical Professor of Periodontology at the University of Southern California School of Dentistry in Los Angeles, California, and an affiliate Professor at the University of Washington. He is a Diplomat of the American Board of Periodontology, for which he has also served as a Board Director. Bill is also a Fellow of the American College of Dentists and a member of the National Academy of Practitioners. He is a past President of the Southern Arizona Dental Society and the American Academy of Periodontology. In 2008 he was named Master Clinician by the American Academy of Periodontology. Along with writing over 100 studies relating to periodontal therapy or dental implants, he has lectured throughout the United States, Europe, the Far East and the Middle East. As well as being Co-Editor of *Clinical Implant Dentistry and Related Research*, Becker is in full time private practice in Tucson, Arizona. **Branebill@Comcast.net**



Nitzan Bichacho, DMD heads the Ronald E. Goldstein Center for Aesthetic Dentistry and Clinical Research at the Prosthodontics Department of the Faculty of Dental Medicine at the Hadassah Medical Campus. He is Expert Professor in Prosthodontics at the Faculty of Dental Medicine, Hebrew University, Jerusalem, where he received his DMD in 1984. Prof. Bichacho is an active member and past President of the European Academy of Esthetic Dentistry. He also serves as Scientific Editor and as an editorial board member of several international publications. Professor Bichacho has been publishing and lecturing worldwide in the fields of dental implant therapy, fixed prosthodontics, and innovative treatment modalities in aesthetic dentistry. He is also the creator and co-inventor of the NobelActive implant system. His private practice in Tel Aviv is focused on interdisciplinary treatments. **B-clinic@bichacho.net**



Eric van Dooren, DDS attended the Katholieke Universiteit Leuven, Belgium, where he received his degree in dentistry in 1982. After graduating he opened a private practice in Antwerp, Belgium, which is limited to periodontics, fixed prosthodontics, and implants. He is currently a Visiting Professor at University of Liege (Belgium) and an active member of the European Academy of Esthetic Dentistry. In addition, he is a member of the editorial staff of *Teamwork* (Germany) and *PPAD* (USA), and a member of the Belgian Dental Society. Dr. Van Dooren lectures nationally and internationally, mainly on esthetics, implants and esthetic periodontal surgery. vandoorendent@skynet.be



Ilana Eli, DMD is a Professor of Behavioral Sciences and Head of the Maurice and Gabriela Goldschleger School of Dental Medicine, Tel Aviv University. She serves as the Associate Editor of the *Journal of Orofacial Pain* and published over 100 scientific papers and chapters in textbooks. Prof. Eli is the author of the textbook *Oral Psychophysiology: Stress, Pain and Behavior in Dental Care*, published in 1992 by CRC Press. elilana@post.tau.ac.il



Mauro Fradeani, MD, DDS is a past President of European Academy of Esthetic Dentistry (2003/2004). He has worked as a visiting Associate Professor in Prosthodontics at Louisiana State University – New Orleans (USA) from 1999 until 2008. An active member of the AAED, he maintains membership in the AAFP. He is Founder and Director of ACE Institute, Advanced Continuing Education center in Pesaro, Italy. In addition to editing several journals, he is the author of the book *Esthetic Rehabilitation in Fixed Prosthodontics* Volumes 1 and 2, published by Quintessence. He runs a private practice limited to prosthetics on natural dentition and on implants in Pesaro (Italy). mauro@maurofradeani.it



Rudolf Fürhauser, MD, DDS is a prosthodontist and Head of the Academy of Oral Implantology in Vienna, Austria. He is a lecturer and author in the fields of implant esthetics, articulatory phonetics in prosthodontic treatment and psychosocial factors in implant dentistry. **fuerhauser@implantatakademie.at**



Moshe Goldstein, DMD is the Director of Postgraduate Periodontology at the Faculty of Dental Medicine of the Hadassah, Hebrew University Medical Center in Jerusalem, Israel and he also maintains a private practice in Tel Aviv. He is a past President of the Israeli Periodontal Society and President Elect of the European Federation of Periodontology. Dr. Goldstein has been involved in research, development, and clinical applications of periodontal surgical techniques, bone regenerative materials, and dental implants systems. He has lectured and published internationally on diverse subjects, including periodontal plastic and reconstructive surgery, and implant management in atrophic and problematic sites. **goldmosh@ netvision.net.il**



Robert Haas , MD, DDS, PhD received his MD degree in 1983 and became an instructor at the University Institute of Anatomy. He graduated as a GP in 1989, and then commenced a fellowship at the University Clinic Vienna, receiving his DDS with distinction in 1992. After conducting research in the Department Oral Pathology, University Clinic Eppendorf/Hamburg in 1994, he received his PhD in dentistry in 1998 and became Senior Physician of the Oral Surgery Dental School, University of Vienna. He graduated as Doctor Med. Dent. in 1999 and became Associate Professor at the Department of Oral Surgery Dental School, University of Vienna in 2000. He joined the Academy of Oral Implantology, Vienna, on its opening in 2004. Prof. Dr. Robert Haas has been Secretary (1993), Vice President (2004), and President (2005) of the Austrian Society for Oral Surgery and Implantology (ÖGOCI). haas@implantatakademie.at



Giovanna lezzi, DDS, MS, PhD received the degree of Doctor of Dentistry from the University of Chieti in 1996. From 1991 to 1996 she undertook research and experimental studies with Professor Adriano Piattelli at the University of Chieti Dental School. Between 1998 and 2010 she studied biomaterials, titanium dental implants, and calcified tissues at the Laboratory of Histology. From 2001 to 2004 she completed the first 3 years of the PhD program at the Dental School (Director: Adriano Piattelli). In 2008 she acquired a specialty in orthodontics and is currently an active researcher at the Dental School. **gio.iezzi@unich.it**.



Georg Mailáth-Pokorny, MD, DDS, PhD earned his MD degree and specialty board examination in dentistry (DDS) at the Medical School, University of Vienna, in 1979. He received his PhD degree in oral and maxillofacial medicine, specializing in oral surgery, in 1991. In 2003 Dr. Mailàth-Pokorny became President of the Austrian Society for Oral Surgery and Implantology, and in 2006 he became a board member of the European Association for Osseointegration. Dr. Mailath-Pokorny has authored and coauthored five textbooks and over 100 national and international publications on oral surgery and implantology. mailath@implantatakademie.at



Arthur B. Novaes Jr, DDS, PhD completed his undergraduate training at the School of Dentistry of the Pontifical Catholic University of Campinas, Sao Paulo, Brazil. Dr. Novaes received the Certificate of Advanced Graduate Studies (CAGS) in Periodontology and Master of Science in Dentistry at Boston University School of Dental Medicine. Following this, he received his Doctor of Science in Microbiology title at the Federal University of Rio de Janeiro, Brazil. Dr. Novaes is currently Chairman of Periodontology, School of Dentistry of Ribeirao Preto of the University of Sao Paulo, Brazil, has written approximately 150 papers and has two books published. He is a board member of the International Academy of Periodontology, is on the Editorial Advisory Board of the *Journal of Periodontology* and is also currently Co-Editor in Chief of the *Journal of Osseointegration*. Finally Dr. Novaes was previously President of the Brazilian Academy of Osseointegration, from 2004 to 2008. novaesjr@forp.usp.br



Rafael Ramos de Oliveira DDS, MScD, DDSc is an Assistant Professor of Periodontology at the Clinical Department of the School of Dentistry of the Pontifical Catholic University of Rio Grande do Sul (PUCRS). He received his MScD and his PhD in Periodontology from the School of Dentistry of Ribeirão Preto of the University of São Paulo (FORP-USP), Brazil. He is also a clinician in a private office, lecturer and Researcher in the fields of periodontics and implant dentistry. **rafael.oliveira@pucrs.br**



Gabriele Edoardo Pecora, MD, DDS is an ENT specialist. He is an active member of the Italian Endodontic Society (SIE), Founder and Past-President of the Italian Academy of Microscopic Dentistry (AIOM), Founder and past President of the European Federation Academy of Microsurgery (EFAM). He has also been Professor of Endodontics at the University of Pensylvania and Co-Director of its Microscopic Endo Training Center. gabrielepecora@yahoo.it



Vittoria Perrotti, DDS, PhD is currently a Research Fellow at the Dental School, University G. d'Annunzio of Chieti-Pescara, Italy. In 2007 she received her PhD from the Department of Medicine and Ageing Science, University G. d'Annunzio of Chieti-Pescara, with a dissertation titled "Different Players for a Common Goal: Definition of the Communication Network Regulating Bone Remodelling." Her main research interests are bone response to different biomaterials, and oral pathology. She has had about 60 papers in the field of biomaterials and implant dentistry published in international peer-reviewed journals. **v.perrotti@unich.it**



Adriano Piatelli, MD, DDS is Professor of Oral Pathology and Medicine in the Dental School, University of Chieti-Pescara, Italy. Since 1990, he has been a consultant to the Italian National Health Service. From 2003 to 2005 he was the president of the Italian Society of Osseointegration (SIO), and he is currently a member of the Academy of Osseointegration, the International Association for Dental Research, and the International Association of Oral Pathologists. Adriano was a member of the board of the *Journal of Oral Pathology and Medicine* from 1993 to 1999, and since 2002 has been on the editorial board of *Clinical Implant Dentistry and Related Research*. He has co-authored nearly 500 papers in international peerreviewed journals, and is also a reviewer for several leading journals. His research interests include immediate loading, and bone response to different biomaterials and to human implants. apiattelli@unich.it



Ana Emília Farias Pontes, DDS, MSc, PhD is a Professor of Periodontology and Implantology in the Master of Dental Science course at the Educational Foundation of Barretos, São Paulo, Brazil, where she serves as Deputy Coordinator. She is part of the editorial board of the journal *Science and Culture*, and is both a lecturer and author in the fields of periodontics, implant dentistry, biostatistics and tissue repair. anaemiliapontes@yahoo.com.br



Rafi Romano DMD, MSc, a specialist in orthodontics and dentofacial orthopedics in private practice in Tel Aviv, is Editor–in-Chief of *Orthodontics: The Art and Practice of Dentofacial Enhancement* (formerly the WJO), and Editor of four books: *Lingual Orthodontics* (Decker, 1998), *The Art of the Smile* (Quintessence, 2005), and *The Art of Treatment Planning* (Quintessence, 2009) and *Lingual and Esthetic Orthodontics* (Quintessence 2011). Dr. Romano is an active member of the European Academy of Aesthetic Dentistry, the American Association of Orthodontics and adult multidisciplinary orthodontic treatment and conducts courses in lingual orthodontics around the globe. **Rafi@drromano.com**



André P. Saadoun, DDS, MS is an internationally renowned lecturer in Periodontology and Implantology, he has written over 150 articles, several book chapters and is Associate Editor of the book, *The Implant Site Development*. He is also on the editorial board of several scientific journals. In addition, Dr. Saadoun is a faculty member of the Global Institute of Dental Education (Los Angeles) and a faculty member of the Dental XP Program of Education (Atlanta). He is also a Diplomat of the American Academy of Periodontology, and a Diplomat of the International Congress of Oral Implantology and presently serving as a Visiting Professor at the Hadassah Jerusalem University. He was a former Associate Professor in the Department of Periodontics at the University of Southern California. Dr. Saadoun maintains a private practice in Paris, which is limited to esthetic periodontics and implantology. andre.p.saadoun@wanadoo.fr



Dennis P. Tarnow DDS is currently Clinical Professor of Periodontology and Director of Implant Education at Columbia School of Dental Medicine. He is the former Professor and Chairman of the Department of Periodontology and Implant Dentistry at New York University College of Dentistry. Dr. Tarnow has a certificate in Periodontics and Prosthodontics and is a Diplomat of the American Board of Periodontology. He is a recipient of the Master Clinician Award from the American Academy of Periodontology, and Teacher of the Year Award from New York University. He has a private practice in New York City, and has been honored with a wing named after him at New York University College of Dentistry. He has published over 100 articles on perio-prosthodontics and implant dentistry, and has coauthored three books. Dr. Tarnow has lectured extensively in the United States and internationally in over 30 countries. **info@SDNYonline.com**



Galit Talmor, DMD, MSc graduated from the Dental Faculty of the Hebrew University in Jerusalem, Israel in 2003. Dr. Talmor is a member of the Ronald E. Goldstein Center for Aesthetic Dentistry – Prosthodontics Department – at the Hadassah Medical Campus, Faculty of Dental Medicine under the leadership of Prof. Nitzan Bichacho. Dr. Talmor has been practicing at the Bichacho clinic (*www. leadingdentalcenters.com*) for the past eight years. **Galitalmor@Bichacho.net**



Georg Watzek, MD, DDS, PhD received his MD degree in 1970, passed his specialty board examination in dentistry (DDS) in 1973 and his specialty board examination in oral and maxillofacial surgery in 1979. Since 1982 he has been Chairman of the Department of Oral Surgery at the Dental School, University of Vienna and since 1998, Head of the whole dental school. He was President of the European Association for Osseointegration (EAO) in 2003 and has been an Associate Editor of the *International Journal of Oral & Maxillofacial Implants* (JOMI) since 2006. Dr. Watzek has been the Editor of eight textbooks and has written over 250 publications. watzek@implantatakademie.at

Contents



Section I

1	Dental implants or traditional treatments: a contemporary dilemma1Gabriele Pecora, Vittoria Perrotti, Giovanna Iezzi, Ana Emília Pontes, and Adriano Piattelli
2	Teeth in one day.9Georg Mailath-Pokorny, Rudolf Fürhauser, Robert Haas, and Georg Watzek
3	The importance of histological analysis in the evaluation of immediate implants
	Section II
4	Immediate implant placement: surgical technique – steps and procedures
5	Flapless surgery and immediate dental implantation – a procedure without incisions
6	Immediate implant placement: the gap, socket preservation, and soft tissue augmentation
	Section III
7	Esthetic predictability and peri-implant soft tissue management

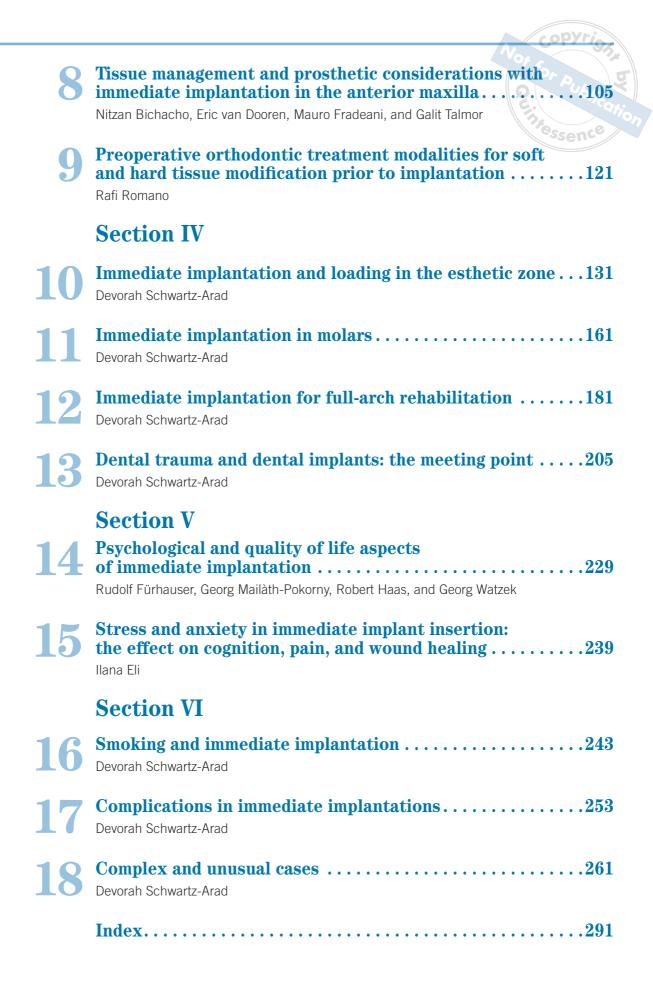

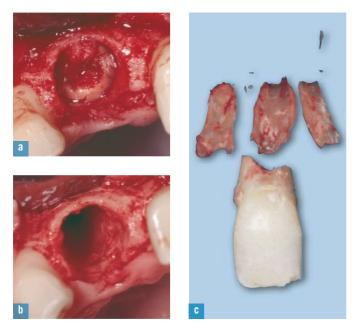

Fig 4-5 Extraction of an ankylosed tooth root. In such cases, small dentin remnants can be left in the bone to avoid extensive bone loss (a to c).

minimum space of 3 mm between two adjacent implants is advisable for multiple extractions of neighboring teeth and immediate implantation. In molars, the maximum gap for replacing a tooth with a single implant is 12 mm.

Buccolingual position

A minimum 5-mm width of alveolar residual bone between the facial and palatal/lingual plates is necessary at the area of the implant and apical to the extracted root. Otherwise, immediate implantation is not recommended and an augmentation procedure is needed before implantation (Fig 4-7).

Implants should be placed palatal/lingual to the apex of the extracted root for a better emergence profile of the future crown. Facial bone fenestrations can be corrected by bone substitutes augmented through a subperiosteal tunnel or via the socket. It is advisable during osteotomy to palpate the buccal area with the index finger to detect small fenestrations.

Apicocoronal position

Stabilization of the immediate implant is achieved mostly by the portion of the implant apical to the root apex. A minimum of 3 to 4 mm of bone is recommended at the area apical to the extracted root. Nevertheless, the maximum available implant length should be inserted for maximum primary stability. The correct distance of the implant neck from the alveolar crest is controversial. It is recommended that the implant is placed 2 to 3 mm apically to the bone crest for the most esthetic emergence profile. However, pocket formation can result if the implant neck is placed too apically in direction. New implant designs are now available that enable implant placement almost at bone level, but there are not yet any long-term follow-up studies. In nondefect sockets, the buccal plate height should be the important reference point, not the palatal, mesial, or distal levels.

Implant angulation

The implant head should emerge in the direction of the palate/lingual cusp, or, at the most, the incisal tip/central fossa. Tipping the implant too buccally or palatally will result in marginal recession or the need for a ridge-lap crown, respectively.

Multirooted teeth

Anchorage is essential in multirooted tooth implants as the socket dimensions are larger than the implant diameter and stability is achieved mostly through the apical bone. Additionally, the anatomy of the posterior areas might limit the use of long implants. The anatomic situation should be considered before implant placement. The use of two implants to replace a single molar has a significant disadvantage: the sizes of the implants and their associated prosthetic components are limited. The use of a single wide-diameter implant is recommended unless the mesiodistal distance between the adjacent teeth exceeds 12 mm (Fig 4-6g to k).

Implant selection

Currently, there is a wide variety of implant designs, including different dimensions (diameter and length), coatings, and shapes. It is important to select carefully the appropriate implant for the site and the clinical and anatomic situation when planning immediate implantation.

Length of implant

Because the anchorage of the immediate implant is achieved mostly from its apical portion, the longest possible implant should be used (Fig 4-8). In the maxilla, it is occasionally necessary to combine the implantation with augmentation procedures, such as subnasal or sinus augmentation. In the posterior mandible, a two-stage procedure might be warranted if there is no sufficient available bone above the mandibular canal for apical encourage of the implant.

Implant selection

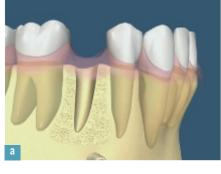

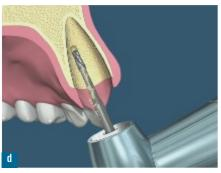

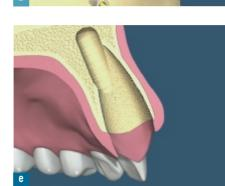

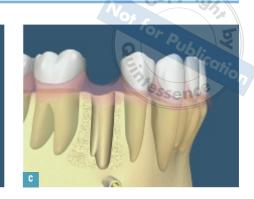

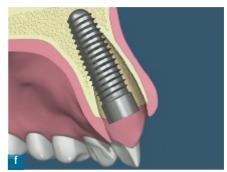

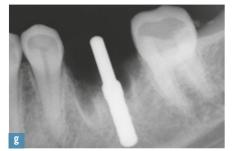

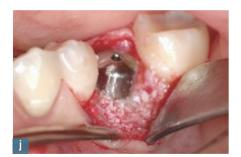

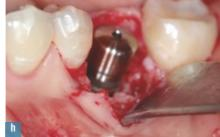

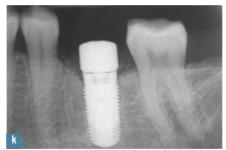

Fig 4-6 Direction of osteotomy in different areas: premolars (a to c), incisors (d to f), and molars (g to k). In incisors, the pilot osteotomy should be prepared at the palatal socket wall. Augmentation is usually recommended for esthetic purposes. In molars, the implant is placed in the center of the mesiodistal space, at the inter-radicular area. Augmentation is usually recommended as most of the time the gap exceeds 3 mm. (Courtesy of Consult-PRO.)

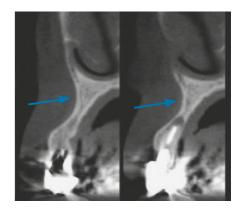

Fig 4-7 Preoperative CT scan showing supra-apical bone deficiency (arrow). There should be a minimum of 5 mm of alveolar residual bone between the facial and palatal/lingual plates at the area of the implant and apical to the extracted root. If there is insufficient bone, an augmentation procedure will be necessary prior to immediate implantation.

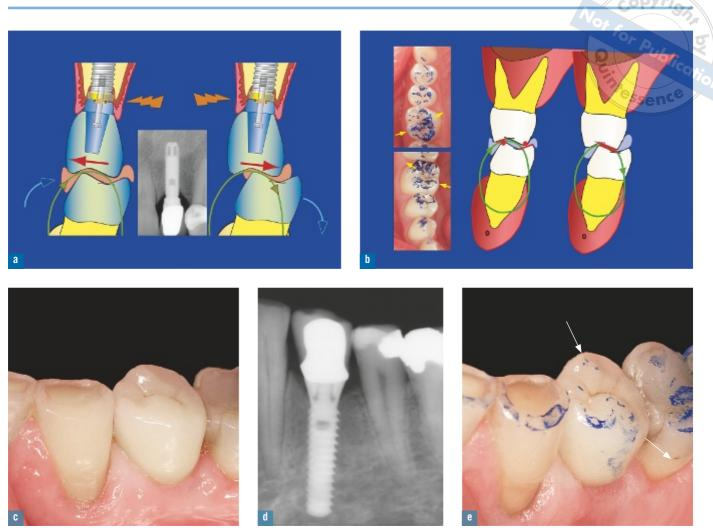

Fig 7-25 (a) Stress and micromovements on the implant–abutment junction and implant collar will liberate bacterial toxins, induce bone loss, and may accelerate fracturing of the screw. (b) Cycle-in and cycle-out phases of the chewing cycle on the right side. (c) Buccal view of an implant restoration on the left first premolar. (d) Radiograph of the SwissPlus implant supporting the restoration, showing the correct cervical bone level. (e) Occlusal view of the functional masticatory guidance adjustment, with light contact on the implant. (Courtesy of Dr. M. Le Gall, Lorient, France.)

implants is similar; only the zone of stress concentration is different. Excessive occlusal loading during function can cause peri-implant bone loss^{69,87} (Figs 7-25a and 7-25b).

Another factor that can have a major impact is the shear stress force that can appear at the bone/implant interface upon occlusal loading. Marginal bone remodeling will occur after placing the final restoration in zones where no effective tridimensional interlocking between bone and the implant abutment surface exists, while the chances of preserving the intact bone level will increase with the presence of retention elements up to the top of the implant.¹⁶

The use of a tapered implant also decreases the stress on the implant, moving it away from the collar, and allows a better distribution of forces along the body of the implant, which will indirectly minimize cervical bone resorption and soft tissue recession. The control of horizontal occlusal forces during the first months of function is a determining factor in reducing stress in the crestal zone, enabling bone adaptation, and minimizing crestal bone loss. Therefore, a functional occlusal adjustment of the implant restoration should be performed⁸⁸ (Fig 25c to 7-25f).

Conclusions

Although esthetics represent an essential part of the actual oral treatment, the value of the results, the predictability of the different therapeutic modalities, and the long-term prognosis all require a scientific approach to clinical procedures. The final objective in implantology is to achieve an optimal esthetic implant restoration, surrounded by a natural gingival

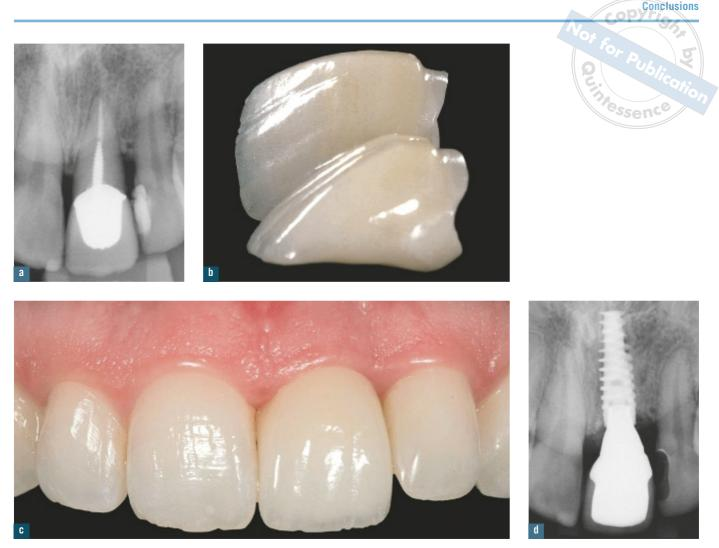

Fig 7-26 (a) Retroalveolar radiograph of a left central incisor with a poor prognosis. (b) Procera restoration with subgingival concavity and a convexity at the gingival level. (c) Final ceramic restoration with optimal gingival contour and tonicity. (d) Retroalveolar radiograph of the implant restoration, showing maintenance of the cervical bone level. (Courtesy of Dr. N. Bichacho, Tel Aviv, Israel.)

contour and in harmony with the adjacent teeth, by using delicate osseous and/or mucogingival plastic surgery (Fig 7-26).

Advances in surgical techniques and in the design and surfaces of implants have moved implant treatment beyond purely functional integration and towards a restoratively driven approach, with a heightened awareness that favorable esthetic results will also depend on biologically driven therapy.^{89,90} Several changes need to be implemented in procedures to reduce or prevent tissue remodeling, as well as in hardware, such as a tapered implant design with micro-threads on the coronal portion, a rough surface to the collar, and new prosthetic options, including using new abutment designs and biomaterials for prosthetic components with screwtype one-piece abutment restorations. These are some

of the parameters that prevent or reduce crestal bone remodeling, induce crestal bone preservation, and increase and stabilize the volume of the soft tissues.

Surgically noninvasive procedures, such as flapless procedures, are recommended. When a flap elevation that creates a pouch without vertical incision is necessary, soft tissue grafting is recommended to improve the biotype and create a certain level of long-term soft tissue stability. Immediate implant placement in a slightly palatal position after extraction, combined with bone graft and connective tissue graft, will preserve the levels of hard and soft tissues, to obtain a favorable esthetic outcome.

Prosthetic procedures should avoid multiple connections/ disconnections of prosthetic components, use a concave or switch platform submergence profile, and involve biocompat-

Case 2 - Two single immediate implants with screw retained provisional crowns

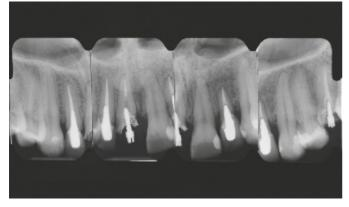

Fig 8-13 The preoperative radiographs for this case show, in the right central incisor, a significant reduction of tooth structure and an inappropriate post into the root. There is also a substantial reduction of the periodontal support around the left lateral incisor.

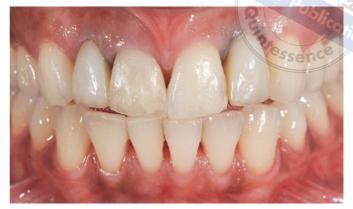

Fig 8-14 The preoperative clinical edge-to-edge view shows the presence of the two provisional restorations on the right central incisor and the left lateral incisor. The gingival outline shows the lateral incisors in a more apical position than the central incisors and canines.

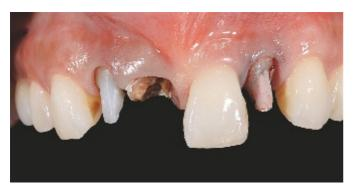

Fig 8-15 After removal of the provisional restorations and post, the margin of the right central incisor appears located deeply in the subgingival area.

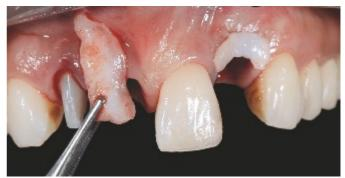

Fig 8-16 After atraumatic extraction and 3D socket evaluation, connective tissue grafts were harvested from the palatal region. Placement of the graft in a buccal split-thickness pouch, combined with the use of a filler material (Bio-Oss), will partially compensate for the bone resorption that will occur after extraction.

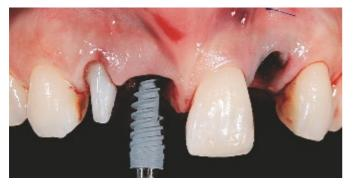

Fig 8-17 A Nobel Active RP (Nobel Biocare) implant was placed in the right central incisor position and a Nobel Active NP implant (Nobel Biocare) in the left lateral incisor position. Care was taken to engage with the palatal wall of the extraction sockets, in order to obtain primary implant stability.

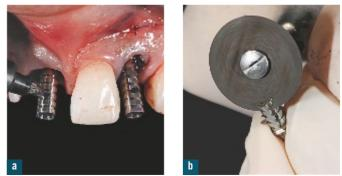

Fig 8-18 (a, b) After implant placement, the provisional pillar titanium abutments were positioned and cut buccally before inserting the acrylic shells.

Restorative options

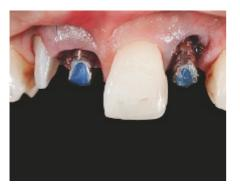

Fig 8-19 Once the pillars have been cut the shells can be placed in position.

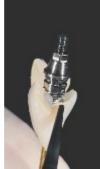

Fig 8-20 The shells

are placed over the titanium pillars prior

to being fixed in the

proper position.

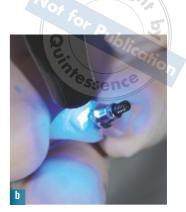

Fig 8-21 (a, b) A flowable composite resin is then applied to fill the gap and create an ideal submergence profile. The light-curing resin composite enables an easy and very quick procedure for construction of provisional crowns.

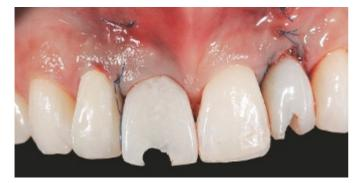

Fig 8-22 The two provisionals in place after suturing. The two incisal openings highlight the slight oblique orientation of the two implants. Note the gingival level of the right central incisor, which is more coronal than for the contralateral tooth.

Fig 8-23 The final shape of the two provisionals was achieved by the application of the resin composite material. The two restorations were shortened incisally to avoid any contact during excursive movements – this is a fundamental requisite for immediate function.

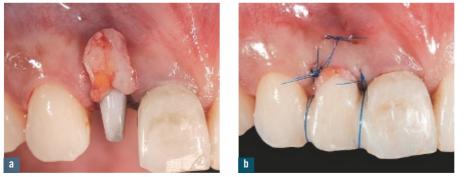

Fig 8-24 (a, b) After initial healing and osseointegration of the implants, a connective tissue graft was placed on the buccal aspect of the right lateral incisor. The combination of coronal relocation of the tooth preparation and reshaping of the root surface by creating a moderate buccal concavity apically to the preparation (in the dentogingival sulcus) resulted in an increase of connective tissue thickness and coronal relocation of the gingival margin. The soft tissue thickness also concealed the discoloration of the root and created a stable gingival position.

Fig 8-25 After a few months the provisional restoration of the central incisor was removed to idealize the final gingival contour.

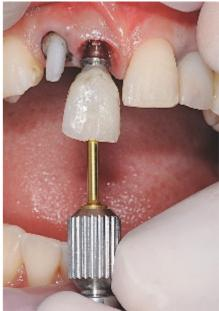

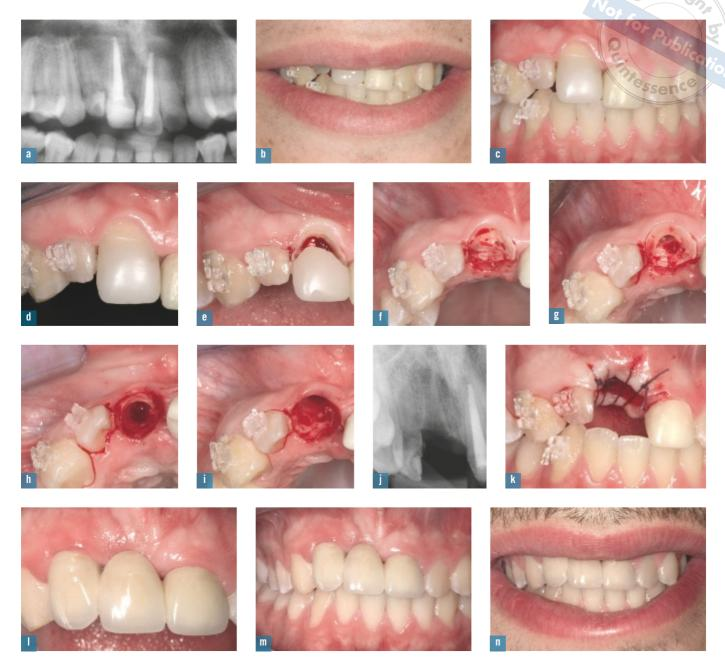

Fig 13-2 Ankylosis of two maxillary right incisors several years after trauma to the anterior area (**a**, **b**). The right central incisor was remarkably underocclused and was temporarily restored using composite resin. Notice the uneven free gingival margin of that tooth compared with that of the left incisor (**c**, **d**). Although the right lateral incisor was also diagnosed as ankylotic, the free gingival margin was acceptable; decoronation was performed only for the central incisor and the lateral tooth was maintained until growth completion (**e** to **k**). A provisional fixed partial denture was fabricated (**I** to **n**). At age 19, the soft tissue and vertical bone growth can be observed at the area of decoronation, while the free gingival margin of the lateral incisor is apically poisoned. A computerized tomography (CT) scan showed external root resorption of the lateral incisor and remnants of dentin of the central decoronated incisor (**o**, **p**). The ankylotic lateral incisor was grafted to correct the free gingival margin of the lateral incisor (**g** to **t**). Temporary abutments were connected and the implants were nonfunctionally immediately provisionalized (**u** to **x**). Histologic examination of the right lateral incisor demonstrated wide areas of dentin, showing resorption and replacement by compact lamellar bone. Note the pronounced resorption lacunae and direct bone-to-dentin contact (**y**, **z**). A follow up periapical view after a year of post–implant placement demonstrates dentin remnant of central incisor in contact with implant two years after implantation (**zb**). (Surgeon: Dr. D. Schwartz-Arad, Ramat Hasharon, Israel; prosthodontist: Dr. Z. Ormianer, Ramat Gan, Israel; histologic examination: Dr. Ilana Kaplan, Israel.)

First phase: post-traumatic anterior tooth loss, before completion of growth

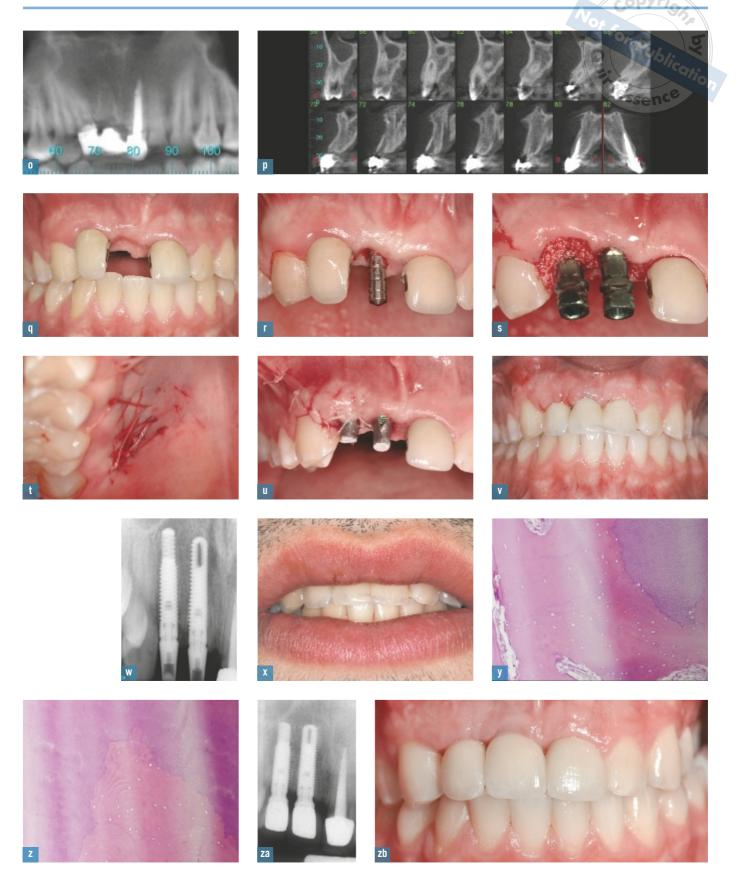

Index



A

accidents, injuries following 222, 279-283 acellular dermal matrix allograft 76 alcohol consumption, and marginal bone loss 245 alveolar bone loss 51-52 smoking and 243-244 alveolar crest remodeling 41 alveolar ridge preservation 199 amelogenesis imperfecta 286-287 angiogenesis 38 anterior concept 14, 18 anxiety, in dental patients 236, 239-241 anxiety disorders 236, 237 apical engagement, to implant 108-109 apicocoronal position 44, 84 articulation 231, 235, 237 autogenous tooth transplantation 214-215

B

barrier membranes in bone dehiscence treatment 47-48 early use 51, 69 with immediate implants in molar area 166-167 as not required 38 problems with 69 and ridge width preservation 70-72 and socket preservation 72 baseline casts 230 baseline photographs 13, 14 beauty 230 bending overload 162, 164 BIC see bone-implant contact biologic width 81, 86, 95, 141-143, 145-146 body dysmorphic disorder 230 bone dehiscence 47-48, 268, 272-273, 275 bone density 11 bone evaluation 41 bone grafts 70-72 allografts 72, 87 smoking and 245-246

xenografts 72 bone-implant contact (BIC), histomorphometric analysis 31, 33-35 hone loss factors 10 flap vs. flapless approaches 52-55 see also alveolar bone loss bone quality 10 and implant success 165, 166 bone volume, after immediate implantation 55-59 bridge insertion torque (BIT) 13, 25 bruxism 232, 233 stress relief and 233 buccal area, late infection in 255-256 buccal bone plates, histologic aspects 36-38 buccal mucosa trauma 255 buccal pedicled island flap 73 buccal plate injury 254 buccolingual position 44, 84

C

carbon monoxide, effects 243, 244 CBL 181, 198, 199 cell-based therapies 1 cement entrapment 108, 109 cervical bone loss (CBL) 181, 198, 199 cervical contouring concept 96 chewing force 232 cleft palate 284 closed technique 20-21 see also flapless technique cognitive functioning, effect of stress on 239-240 complete arch implant rehabilitation 52 complex and unusual cases 261–290 amelogenesis imperfecta 286-287 central incisor maintenance 284-285 immediate implantation following impacted canine extraction 261-267 injuries following accidents 279-283 mandibular atrophy 288-290 root fracture 268-276

series of implants 277-278 complications fixed prosthesis 133. 136 in immediate implantations 253-259 prosthodontic 235 computerized tomography see CT scan confocal laser scanning microscope (CLSM) 35 connective tissue grafts 48, 74-76, 87, 89-93 in anterior maxilla 109, 221, 224-226 for combined defects 93 for horizontal/vertical defects 91-92 coronal resorption, of maxillary canines 261 coronal restoration 3, 4 coronoapical position 44, 84 cortical screws 11 cortisol 233, 239, 240 crestal bone loss 53, 82, 93-94 crevicular sulcus 6 cross-arch stabilization 132, 199 CT scan, before immediate molar implantation 168, 174 cumulative survival rates 25 smoking and 247-249

D

debridement 31, 221 decision making 237 decoronation 208. 217-219 definitive rehabilitation 24 delayed implantation 89 dental anxiety 236, 239-241 dental caries 2 dental trauma 205-226 augmentation procedures in treatment 206-207, 219, 220, 221 post-traumatic anterior tooth loss after growth completion 219-226 immediate implantation in post-traumatic sites 220-226 post-traumatic anterior tooth loss before growth completion 205-219

autogenous tooth transplantation 214-215 decoronation 208, 217-219 distraction osteogenesis 215-217 examples of need for implants 205-206 implant usage in rehabilitation 206-207 intentional tooth implantation 215 treatment options 207-212 treatment overview 205 dentoalveolar ankylosis 205-206, 207-208, 212-213, 217, 219 see also coronal resorption depressive disorders 229, 231, 232, 235-237 prevalence 236 diagnostic casts 13, 15 diagnostic radiology 13-15 distraction osteogenesis 215-217 dysgnathism 230

E

early loading 133 edentulism, and depressive symptoms 229 Emdogain 215 emotional disorders 237 emotional factors, influence 239-241 empathy 237 esthetic outcomes comparisons between protocols 141 complications 251, 257 flapless surgery and 59-67 objective assessment 151 esthetic predictability 80 esthetic zone immediate implantation 131-157 with immediate loading or provisionalization 132-133 multiple adjacent implants 143-149 single implants 133-143 success/satisfaction evaluation 149-151, 157 symmetry importance 157 esthetics 230-231 data base 230-231 diagnosis 230 implications for immediate rehabilitation 230 psychosocial context 230 tooth loss and 9 treatment 230 extraction techniques 42-43, 86 extraoral abutment impression 108-109

F

facial artery 174 facial attractiveness 230 facial cortical plate 206, 212 facial growth 211–212 feeding, functional loss 9–10 fibrous encapsulation 131 first admission strategy 13–15 fistula 42, 87, 256, 258, 274

fixed prosthesis, complications 133, 136 flap elevation 42 bone loss and 53-55 and gingival recession 59 flapless surgerv advantages 59, 107 bone loss 52-55 bone volume 55-59 computer guidance 52 disadvantages 59 and esthetic outcomes 59-67 and immediate implantation 51-67, 107, 268 in anterior zone 107, 141 socket preservation 55-59 flapless technique 37, 55 see also closed technique fluorescence microscopy 32 follow-up, long-term 50 free soft tissue grafts 73 see also connective tissue grafts full-arch rehabilitation 181-201 bone level change measurements 196-199 delayed-loading procedure 181 fixed transitional prostheses in 193-198 immediate implantation for advantages 199 augmentation procedures with 199-201 clinical practice recommendations 199 evaluations 192-193 patient satisfaction 183 protocol 193 success rates 181, 186-187, 193, 198, 199 survival rates 181, 186, 192-193, 198 provisional implants in 181-183, 186 functional loss 9-10 implants for restoring 10

G

gap 69-72 filling 47, 70 in molar area 168-172 soft tissue aspect 72-76 GBR see guided bone regeneration general health, immediate implantation and 233-234 gingival biotype 83-84, 89, 105, 268 and single immediate tooth replacement 143 gingival inflammation 4-5, 86 gingival papillae, and esthetic outcome 145-146 gingival recession 80-81, 89 flap elevation and 59 guided bone regeneration (GBR) application of principles of 1 with connective tissue grafting 93 with flap elevation 42 with immediate implants in molar area 166 with late implantation 89

in managing the gap 72–73 smoking and 245–246

H

healing periods 31–32, 131 healing time 12 Helkimo index 232 hemorrhage 173–174 herpetic lesions 258 histological analysis 31–38 bone plates 36–38 immediate implantation into infected sites 31–35 history, patient 13 hydroxyapatite-coated implants 165

l

immediate implant placement bone dehiscence 47-48, 268, 272-273, 275 connective tissue grafts see connective tissue grafts extraction techniques 42-43, 86 flap elevation see flap elevation gap see gap immediate loading and restoration 49-50, 132-133 implant orientation 43-44, 45, 84-86 implant selection 44-47 long-term follow-up 50 multiple adjacent implantations 48-49 preoperative examination 41 primary closure and see primary closure socket preservation in see socket preservation subjective experience 234-235 surgical technique 41-50 treatment planning 41-42 immediate implantation(s) advantages 41,88 complications 253-259 contraindications 42, 86-87 development 51 disadvantages 41, 88-89 in esthetic zone see esthetic zone immediate implantation flapless surgery and see flapless surgery following impacted canine extraction 261-267 for full-arch rehabilitation see full-arch rehabilitation indications 86 in molars see molar area immediate implantation multiple adjacent 48-49 in post-traumatic sites 220-226 psychological aspects 229-237 quality of life aspects 233-234 in root fracture cases 268-276 smoking and see smoking immediate loading 12, 49-50 advantages 1, 12, 50, 131, 137, 141

Index

decision-making criteria 133 immediate implant placement with 132-133 prerequisites 137 studies 131-132 subjective experience 234-235 immediate provisionalization immediate implant placement with 132-133 single-tooth replacements as 137 impacted maxillary canine, immediate implantation following extraction of 261-267 implant abutment junction (IAJ) 94 implant abutments 93-96, 108 abutment submergence profile 94-95 biomaterials 95 connection/disconnection 95-96 implant angulation 44 implant collar 82 implant design 11, 81-82 see also parallel-walled implants; tapered implants implant diameter 82-83 implant failure, risk factors 162, 165, 244-245 implant fracture 162, 164, 231 implant-implant (I-I) reconstructions 5 implant orientation 43-44, 45, 84-86 implant restoration form/cementation 96, 99 implant selection 44-47 length 44, 46 surface and neck portion 46, 47 width 46.47 implant stability quotient (ISQ) 13 implant surface texture 11-12, 82 implant-tooth (I-T) reconstructions 5 impression trays 16-17 infected sites, immediate implantation into 31-35 infection, after immediate implantation 259, 260 inferior alveolar artery 174 information, processing of 239-240 informed consent, effect of stress on 239-240 insertion torque 11, 13 interimplant bone crest 146 interimplant papillae 86, 87-88, 143-146 deficiencies 149

L

labial pedicle flaps 73 late implantation 51, 89 lateral cephalometric radiographs 15, 128 lingual artery 174 lingual bone plates, histologic aspects 36–38 loading immediate functional *see* immediate loading late functional 12 longevity endodontically treated teeth 4 oral implants 5–6 periodontally compromised teeth 4–5 teeth vs. implants 135

Μ

malocclusion, preoperative orthodontic treatment for 121-123, 125-130 mandibular atrophy case 288-290 marginal bone loss (MBL), smoking and 244, 245, 247 marrow spaces 2, 36, 37, 268 masseteric twitching 233 mastication 231-232 data base 232 diagnosis 232 implications for immediate rehabilitation 232 psychosocial context 231-232 maxillary bone, smoking and 244 MBL see marginal bone loss mesiodistal position 43-44, 84 micromotion 12-13, 131-132 mock-ups 16 molar area immediate implantation 161-177 advantages 166 contraindications 174, 177 implant dimensions 161-162 one vs. two implants to replace single molar 162-165 risk factors 173-174 single second molar replacement 167-172 with sinus augmentation procedure 172-173, 174, 175 success of implants in molar area 165 success rates 161, 165, 166-167 survival rates 165, 166 mood disorders 237 mouth, as organ of psyche 229-233 multirooted teeth 44, 45, 166 myofunctional disorders 232

Ν

nicotine, effects 243, 244, 246 NobelGuide technique 18, 20–21 noncutting screws 11

0

occlusal support 232 occlusal trauma 99–100, 121 offset implant placement 13 OHIP 9, 229, 233 open technique mandible 20 maxilla 19–20 operating microscopes 4 oral functions, in psychosocial context 229–233 Oral Health Impact Profile (OHIP) 9, 229, 233 oral hygiene, post implant placement 24 oral phase 229 oral region, importance 229 orthodontic extrusion 123, 212, 214, 216, 220 osseointegration 31, 47, 131-132 definition 31 implant surface role in 33-35 in molar area 168–172 predictability 51 success criteria 81 osseointerference 72 overcontour 260 overjet 127-130, 214 overload zones mild 131 pathologic 131

P

pain effect of stress on 240 postoperative 234 palatal advanced flap 73-74 palatal pedicle flaps 73 palm radiography 212, 214-215 papillary deficiencies 149 parallel-walled implants 11 patient information 236-237 peri-implant soft tissue management 79-102 with immediate implantation in anterior maxilla 105-119 cases 109-119 esthetic outcomes analysis 105-106 restorative options 107-109 techniques 106-107 implant characteristics 81-83 implant placement and extraction timing 84-89 occlusal trauma 99-100 provisional and final restoration 96-99, 107-109 tridimensional implant placement 84-86 see also connective tissue grafts; gingival biotype: implant abutments peri-implantitis 5, 181, 243 periapical infections 206, 210, 226, 269 periapical lesions 31, 32 periodontal disease 2 smoking and 243-244 periodontal ligament 6 periosteum 36, 37-38 phonation 231, 235, 237 pink esthetic score (PES) 12, 99, 137, 151 posterior concept 14, 18 postoperative hematoma 258 premolar transplantation 214-215 preoperative orthodontic treatment 121-130 long anterior crown case 123-125 malocclusion case 121-123 malocclusion and enlarged overjet case 127-130

malocclusion and missing incisors case 125-127 periapical lesions case 123, 124 primary closure 48, 51, 72-76 immediate implants without 51, 55 in molar area 167.170 surgical techniques 73-76 primary stability 11 high, as essential 13, 199 prosthodontic complications 235 prosthodontic provisionalization 21-24 insertion 22 laboratory work 22, 23 patient instructions 22-24 postoperative procedures 21-22 see also immediate provisionalization provisional crown, occlusal and interarch positioning 108 provisional restorations 50, 107-109 as foreign body 235 screw-retained 106, 108, 109 transmucosal component 109 psychological problems, and immediate restorations 235-236 punch biopsy 240

Q

quality of life 233–234 data base 234 diagnosis 233–234 implications for immediate rehabilitation 234 psychosocial context 233

R

removable dentures and mastication 231 and oral health 229 and quality of life 233 replacement resorption 205-206, 207, 215, 217, 218 resonance frequency analysis (RFA) 70 ridge alterations, after immediate implant placement 143 ridge deformity 89 rigid implant splinting 13 root canal treatment, outcomes 3-4 root-end surgery 206, 210, 269 root fracture 268-276 root separation 43 rotated palatal flap 73

S

screw loosening 162 screw-retained provisional restorations 106, 108, 109 shear stress 100, 132 sibilants 231 single-crown implant (SC) reconstructions 5 sinus augmentation procedures molar area immediate implantation with 172-173, 174, 175 smoking and 245-246 skeletal age, establishment 210, 214-215 skin blisters 240 smoking 243-249 adverse effects 243 and endosseous implants 244-245 and immediate implantation 247-249 and implant-related surgical procedures 245-246 and marginal bone loss 244, 245, 247 and oral cavity 243-244 prevalence 243 socket preservation 55-59, 72 socket seal surgery 74, 75, 89, 106 socket-shield technique 268 soft tissue preservation 42-43 see also peri-implant soft tissue management; primary closure speaking, functional loss 9 speech disorders 231 split palatal rotated flap 73 stomatognathic system 233 stress assessment 235 effects 239-241 functional loss 10 stress relief, and bruxism 233 submentalis artery 174 substance abuse disorders 236 success versus survival 2-4 swelling, postoperative 234-235 symmetry, importance to human eye 157

T

tapered implants 11 Teeth in One Day 10-26 decision making 15-18 definitive rehabilitation 24 factors affecting long-term success 10-13 first admission 13-15 prosthodontic provisionalization 21-24 results 25-26 surgical technique 18-21 treatment concepts 18 temporomandibular disorders (TMD) 232 thread-cutting screws 11 thread-forming screws 11 timing, of implantation 12 tissue engineering 1 titanium, as implant material 131 TMD 232 tooth loss, causes 1-2 torque 11 trabecular bone 10 transmucosal concave abutments 106-107

U

ultrasonics 4, 6 unusual cases *see* complex and unusual cases

V

VAS 230–231, 232, 233, 234 veneers, fractured 235 venting hole 108 vertical biologic parameters 96 visual analogue scale (VAS) 230–231, 232, 233, 234

W

waxups 16 white esthetic score (WES) 99, 137, 151 wound healing effect of stress on 240–241 smoking and 243

Ζ

zygoma implants 18