

Int Poster J Dent Oral Med 2001, Vol 3 No 4, Poster 99

International Poster Journal

# Recovery of optic nerve function following unilateral posttraumatic blindness

Language: English

Authors: Dr. Dr. Ronald Schimming, Prof. Dr. Dr. Nils-Claudius Gellrich, Dr. Dr. Ralf Schön, Prof. Dr. Dr. Rainer Schmelzeisen Dept. of Oral and Maxillofacial Surgery University of Freiburg, Germany

# Introduction

In craniomaxillofacial traumatology, surgical oncology and craniomaxillofacial reconstruction, the procedure may interfere with the prechiasmatic visual pathway. Precise concepts and therapeutic strategies are mandatory to detect and deal with anterior visual pathway disorders. In order to find these strategies, knowledge on pathomecha-nisms of potential optic nerve trauma and on primary radiological investigations and on further diagnostic measures are important.

IP

As displayed in figure 1 four different anatomical segments of the optic nerve are differentiated. Either of them may be damaged with subsequent impairment of optic nerve function.

Due to difficult neuroophthalmological testing on visual pathway functioning in severely injured patients or even during craniomaxillofacial reconstruction, we established flash-evoked visual potentials (VEP) and electroretinogram (ERG) as reliable electrophysiological methods to collect distinct information whether the visual pathway func-tion is intact, pathological but still present or absent. Case reports show that subjectively or objectively approved unilateral amaurosis does not necessarily mean irreversible visual loss. The electrophysiological evaluation together with multiplanar CT are important for the immediate identification of optic nerve trauma. The results of this evaluation will provide diagnostic information on whether surgical intervention and/or conservative therapy is required to prevent secondary optic nerve damage.

The following case report demonstrates the importance of both early clinical and electrophysiological testing for the successful therapy of a compressive traumatic optic nerve lesion via a severely impacted lateroorbital bone fragment.

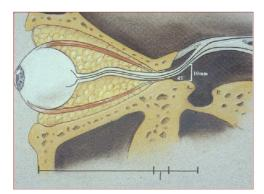

Fig. 1: Segments of the optic nerve which may be damaged by trauma (length in mm): 1 intraocular (1) 2 intraorbital (25-30) 3 intracanalicular (8) 4 intracranial (15)

# **Case Report**

An 18 years old boy was admitted with a severely dislocated fracture of the poste-riolateral aspect of the right orbital wall (Fig. 2a - b). At admission ophthalmologic examination of the conscious and cooperative patient revealed no light reception. Neurophysiological testing showed a pathological but still reproducible flash-VEP and a normal ERG (Fig. 3a - d). Immediate surgical intervention and mega dose corticoid therapy (methylprednisolon - Urbason®: bolus injection: 30 mg/kg body weight and subsequent 5.4 mg/kg body weight for the following 47 hours) was performed and full clinical and neurophysiological recovery of the optic nerve function after initial unilateral blindness within the following 24 hours was achieved (Fig. 3a - d). The clinical follow up was without any complications (Fig. 4a - b).

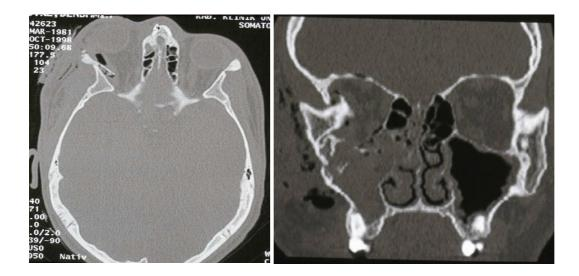

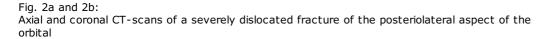

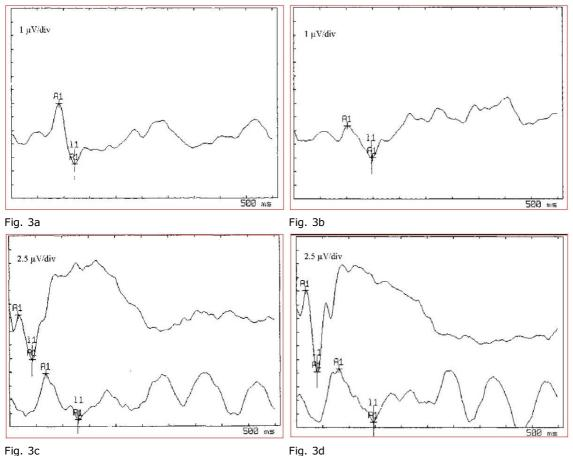

# Fig. 3a - d:

y-axis: average potential calculated from 100 single potentials

x-axis: registration time 500ms (50 ms steps)

Preoperative situation: In comparison to the healthy left eye (Fig. 3a) the amaurotic right eye (Fig. 3b) shows a pathological but still reproducible flash-VEP with a longer latency stage [(I) - 26 ms] and a amplitude reduction (A) of 50%. Fig. 3c and d display the postoperative situation. The amplification is 2.5 times higher than in fig. 3a and b. In comparison to the non-affected left side (Fig. 3c) the flash-VEP (lower curve) for the right eye (Fig. 3d) shows a longer latency stage (20 ms) and a identical amplitude. The ERG (upper curve) is well recordable for both eyes.

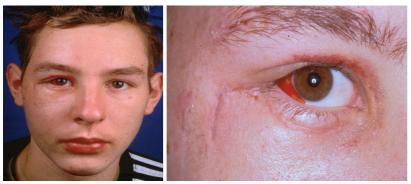

Fig. 4a

Fig. 4b

Fig. 4a - b:

Clinical situation 10 days postoperative with full clinical and neurophysiological recovery. A cicatrico-tomy is planned similar with the removal of the inserted osteosynthesis material.

# Conclusion

In addition to clinical examination and radiological diagnosis initial neurophysiological testing (ERG, flash-VEP) of the retina and optic nerve function are essential in order to obtain adequate information for the necessary therapeutic procedure in case of severe trauma of the orbit. Neurophysiological testing is especially a suitable diagnostic method for unconscious patients where clinical examination can not provide all essential information.

# Literature

- ALTENMÜLLER E, CORNELIUS CP, UHL H (1991) Blitz-evozierte visuelle Potentiale in der Frühdiagnostik von CASTEL JP
- FIRSCHING R (1991) Evoked potentials in head injury. In: Frowein F (Hrsg) Advances in Neurotraumatology. Springer, Wien-New York, S. 229-254
- GELLRICH N-C, GREULICH W, GELLRICH M-M, EYSEL UT (1995) Flash visual evoked potentials (VEP) and electroretinograms (ERG) in the evaluation of optic nerve tauma. Dtsch Z Mund Kiefer Gesichtschir 19: 98-101
- LAM BL, WEINGEIST TA (1990) Corticosteroids-responsive traumatic optic neuropathy. Am J Ophthalmol 109: 99-101
- KRISS A, RUSSELL-EGGITT I (1992) Electrophysiological assessment of visual pathway function in infants. Eye 6: 145-153

This Poster was submitted by Dr. Dr. Ronald Schimming.

**Correspondence address:** *Dr. Dr. Ronald Schimming* Dept. of Oral and Maxillofacial Surgery University of Freiburg Hugstetter Str. 55 79106 Freiburg Germany

### **Poster Faksimile:**

#### Recovery of optic nerve function following unilateral posttraumatic blindness

R. Schimming, N.-C. Gellrich, R. Schön, R. Schmelzeisen

Department of Oral and Maxillofacial Surgery, University of Freiburg, Germ

#### Introduction:

In cruniomscilloficial traumatology, surgical encology and cruniomascilloficial reconstruction, the procedure may interfere with the prechasmatic visual pathway. Precise concepts and therapeutic strategies are mandatory to detect and deal with anterior visual pathway disorders. In order to find these strategies, knowledge on pathomechanisms of potential optic nerve trauma and on primary radiological investigations and on further diagnostic measures are important. As displayed in figure 1 four different matomical segments of the optic nerve are differentiated. Either of them may be damaged with subsequent impairment of optic nerve function.

Due to difficult neuroophthalmological testing on visual pathway functioning in severely injured patients or even during eraniomaxillofacial reconstruction, we established flash-nevekad visual potentials (VEP) and electroretinogram (ERG) is reliable electrophysiological methods to collect distinct information whether the visual pathway function is intact, pathological but still present or about. Case reports show that subjectively or objectively approved unilateral annarous does not necessarily mean investrible visual loss. The electrophysiological evaluation together with multiplatum CT are important for the immediate identification of optic nerve tranum. The results of this evaluation used provide diagnostic information on whether surgical intervention and/or conservative therapy is required to prevent secondary optic nerve damage.

The following case report demonstrates the importance of both early clinical and electrophysiological testing for the successful therapy of a compressive traumatic optic nerve lesion via a severely impacted lateroorbital bone fragment.

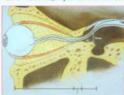

#### Case report



An 18 years old boy wass admitted with a suverely dialocated fracture of the posteriolateral aspect of the right orbital wall (Fig. 2a - b). At admission ophthalmologic examination of the corresions and cooperative patient revealed no light reception. Neurophysiologual esting abwed a pathologual intervention and mega does corticoid therapy (methylprobasische) – Urbuson<sup>1</sup>, bottom injection. 30 mg/kg body weight and subsequent 5.4 mg/kg body weight for the following. 47 hours) was performed and full clinical and neurophysiologual recovery of the optic nerve function after initial unalitent bindness within the following 24 hours was achieved (Fig. 3a - d). The clinical follow up was without any complications (Fig. 4 a – b).

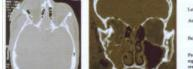

# Left side: Fig. 2a and 2b

Axial and coronal CT-scare of a secondly dislocated fractions of the prescriptional aspect of the orbital wall.

# Bolow: Fig. 3a - d (from left to right) y-scale average potential calculated from 100 single pote a-scile: rapideration fame 500mm (50 nm steps)

Properties simulate: In comparison to the healthy left eye (Fig. 3c) the ansatorie right eye (Fig. 3b) shows a published bat still repredivable flash-VEP with a longer lancey stage ((0, -5) see ) and a sampline involution ((3, 0, 5) Sec. 3; a) and d display the postag-cortex statution. The amplification is 2.5 times higher than in fig. Is and b to comparison to the new afficient left side (Fig. 3c) the flash VEP down events (in the right eye (Fig. 3b) shows a longer latency stage ( $(0, \infty)$  and a identification amplitude. The EBD) (upper curve) is well according for from eyes.

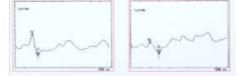



In addition to clinical examination and radiological diagnosis initial neurophysiological testing (ERG, flash-VEP) of the retina and optic nerve function are essential in order to obtain adoptate information for the necessary thempeatic procedure in case of severe trauma of the orbit. Neurophysiological testing is especially a suitable diagnostic method for unconscious patients where clinical examination can not provide all essential information.

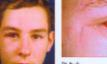

-

Conclusion:

Fig. 4s – 5: Chrical attactors (0) days protoporative with full charact and namephysiological accurry: A cicantex-tony is plasmod analog with the annoval of the anomal intercoefficient material.

TRESHING R (1991) Evoluti potantials in head injury. In: Foreign F (Drug) Advances in Neurotransmathage. Springer, Wan-New York, S. 229-254 GELERED N-C, GREELED W, GELERED W, GELERED M, EVER, LTC (1997) Pash visual cooked potantials (VEP) and decovering parts (ERO) in the contastism of optic nerve tasses. Disch Z Mand Kiefer Oscillatolier 19: 98-101 LMMID, WEDDETT TA (1990) Contensional-message international. Am J Ordebased 102: 99-101